squelette



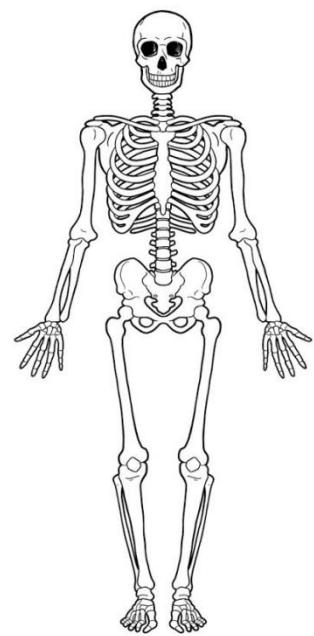

squelette



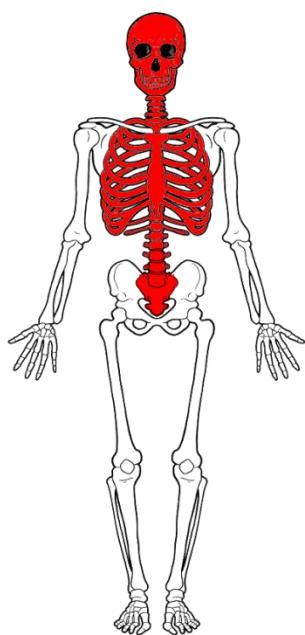

squelette axial



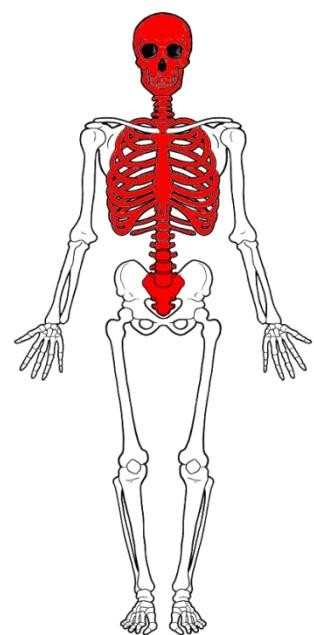

squelette axial



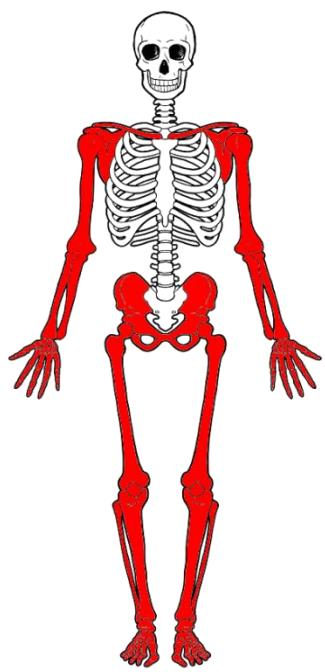

squelette
appendiculaire



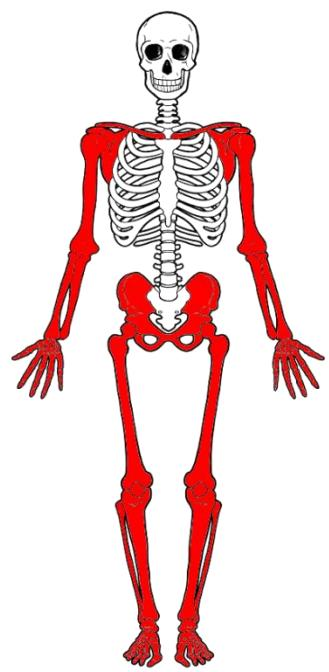

squelette
appendiculaire



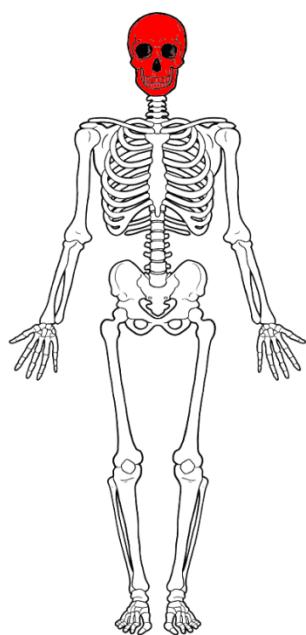

crâne



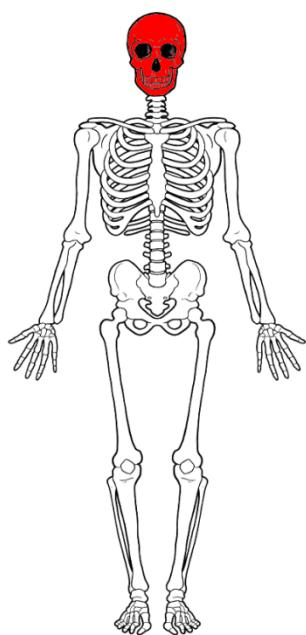

crâne



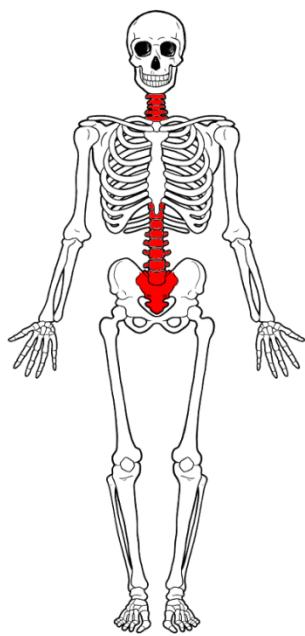

colonne
vertébrale



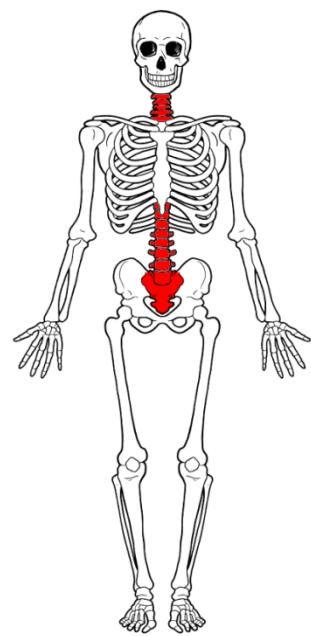

colonne
vertébrale



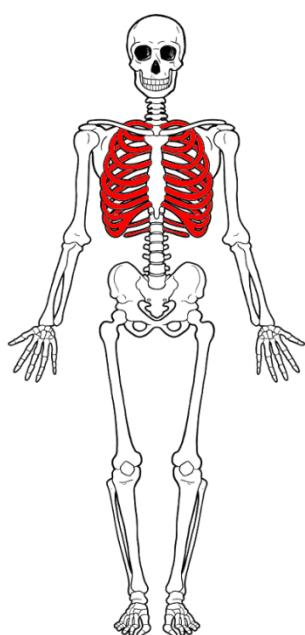

côtes



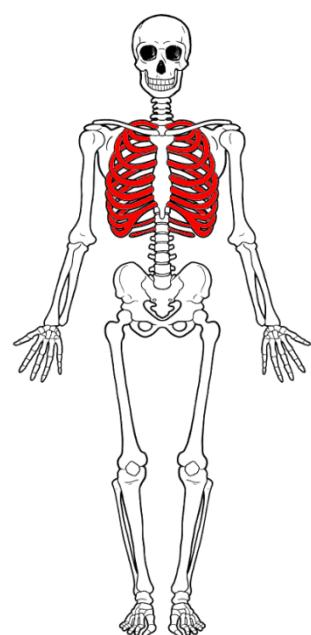

côtes



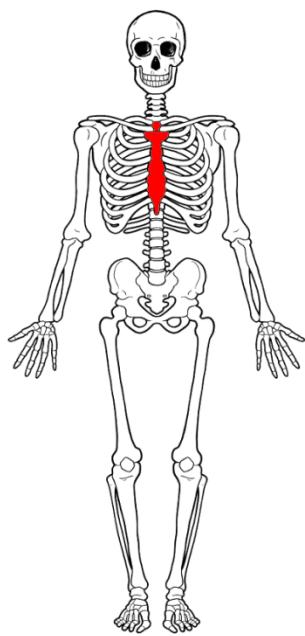

sternum



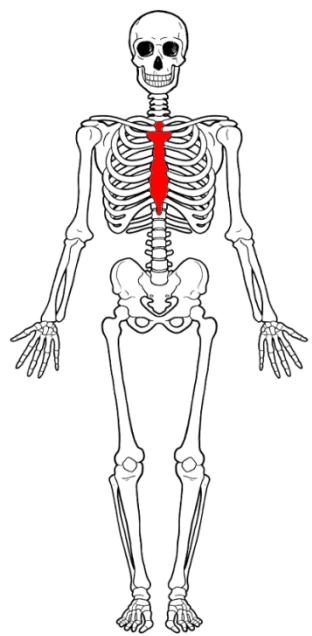

sternum



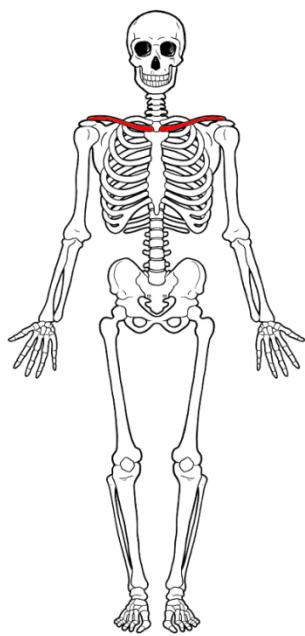

clavicle



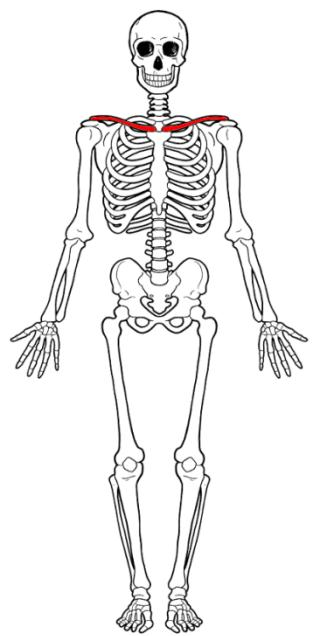

clavicle



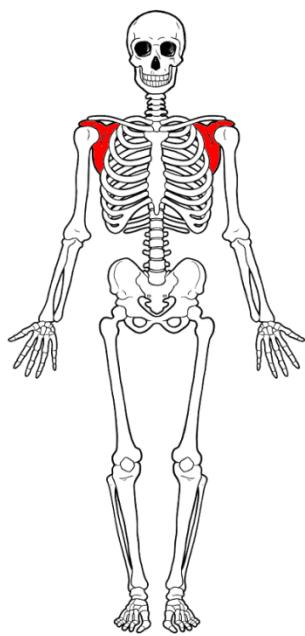

scapula



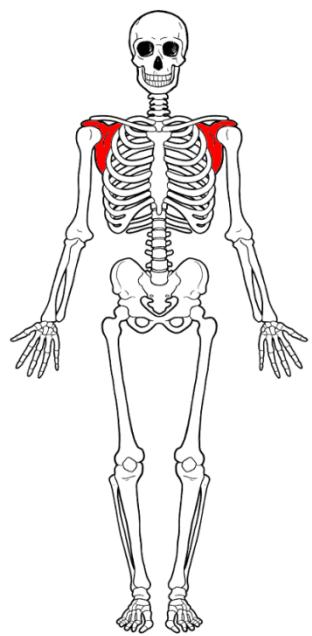

scapula



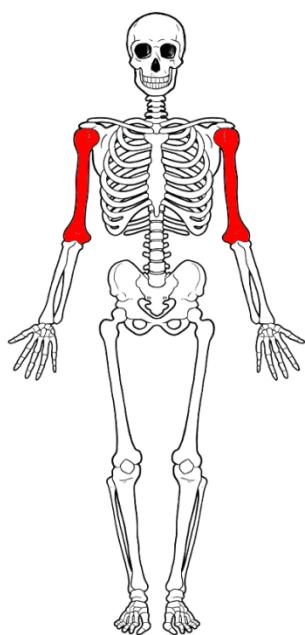

humérus



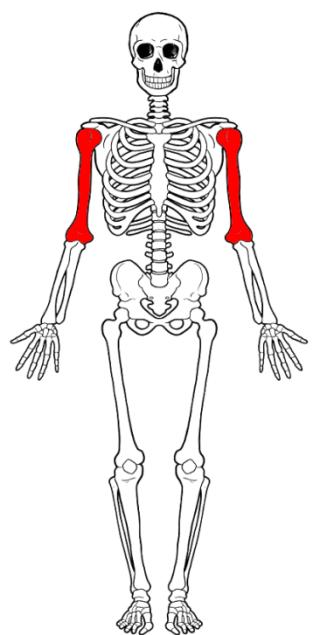

humérus



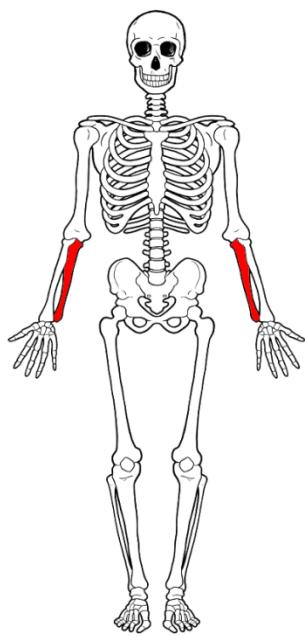

ulna



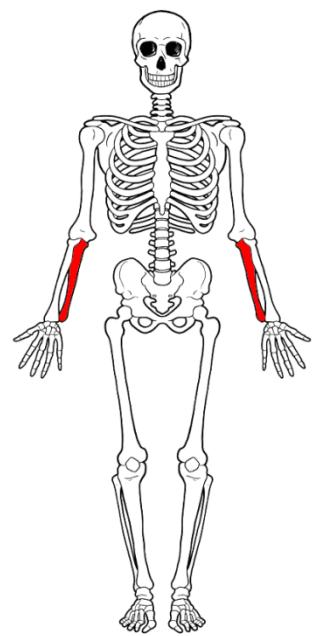

ulna



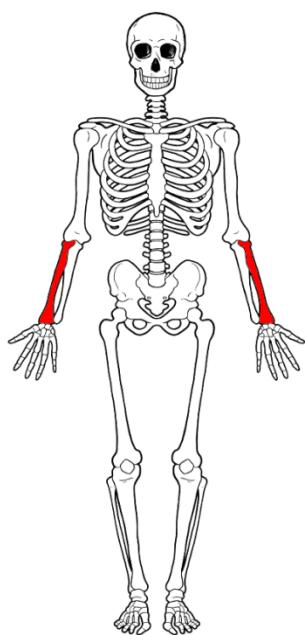

radius



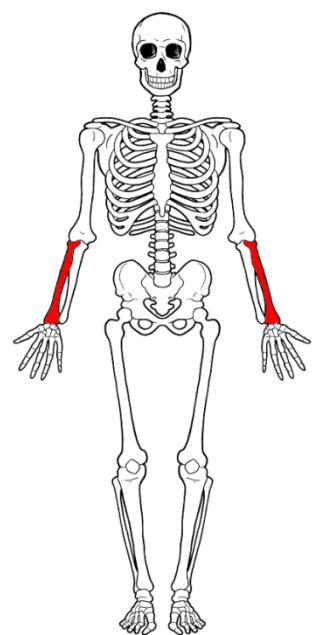

radius



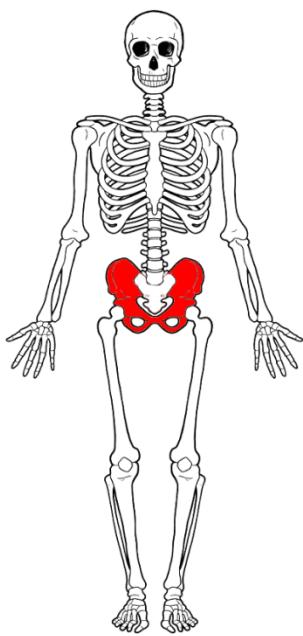

os iliaque



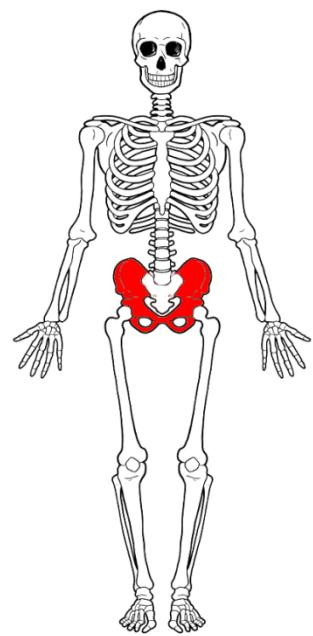

os iliaque



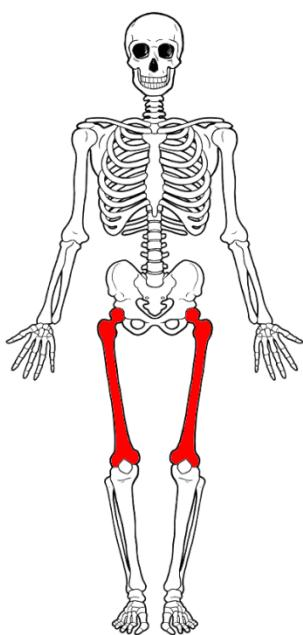

fémur



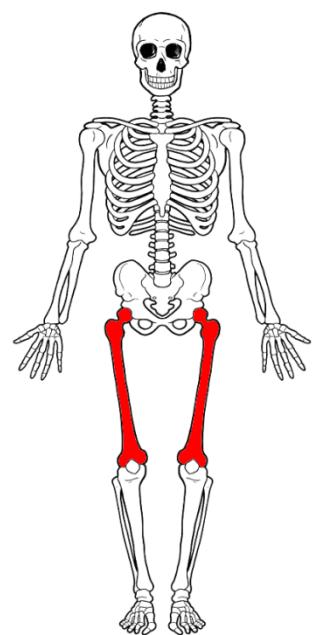

fémur



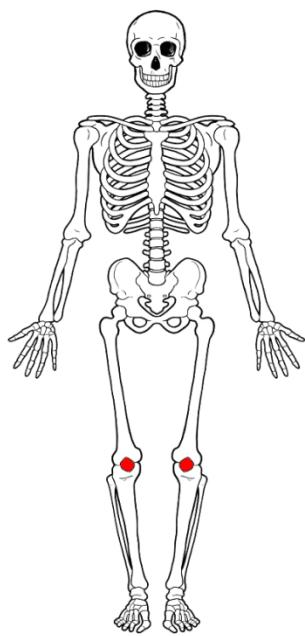

patella



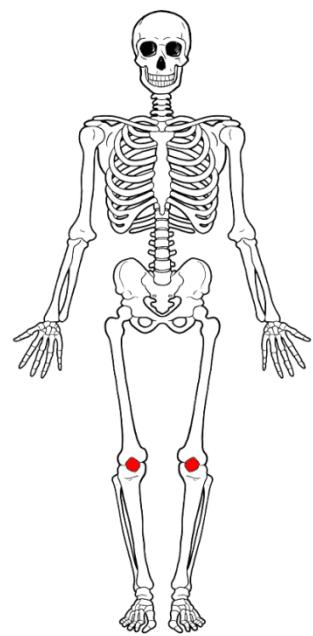

patella



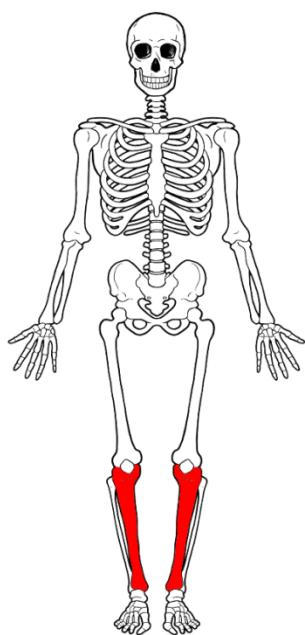

tibia



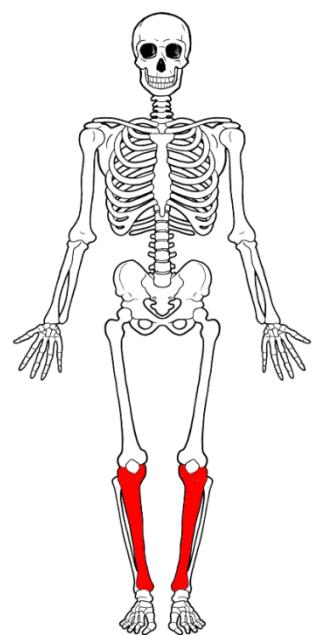

tibia



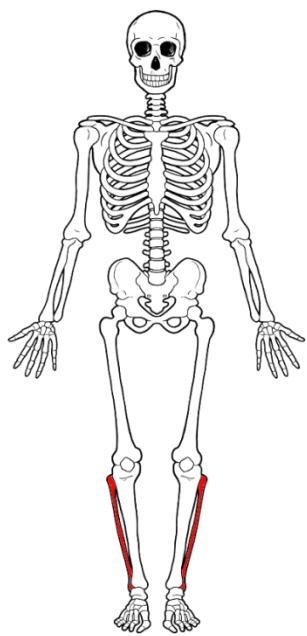

fibula



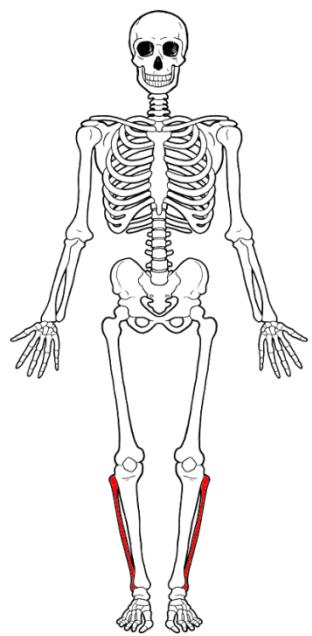

fibula



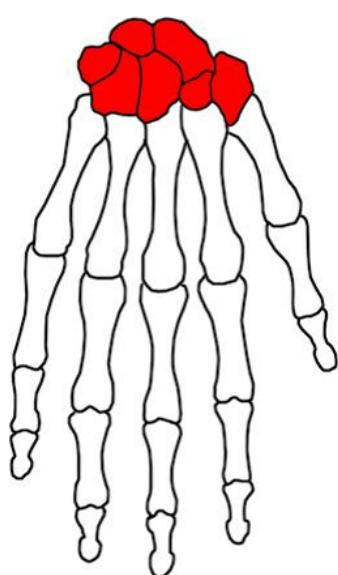

carpe



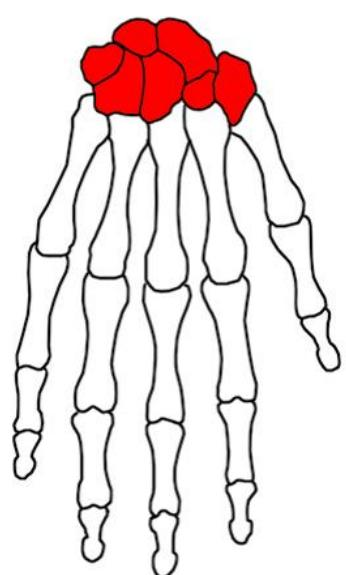

carpe



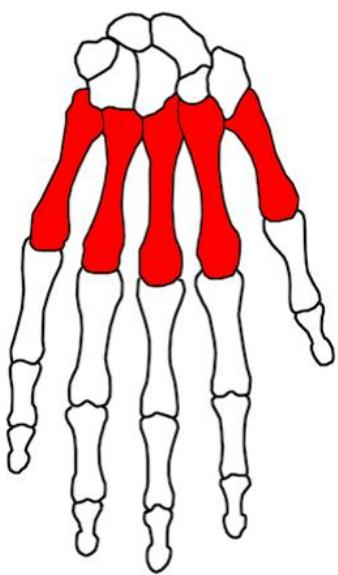

métacarpe



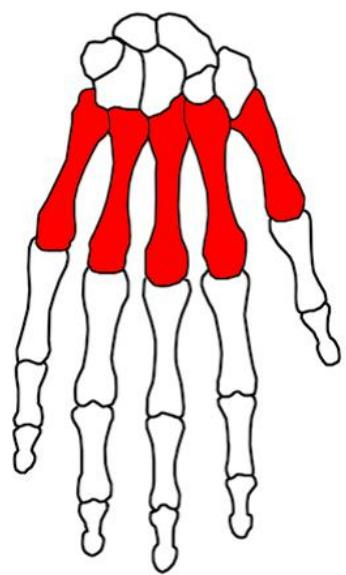

métacarpe



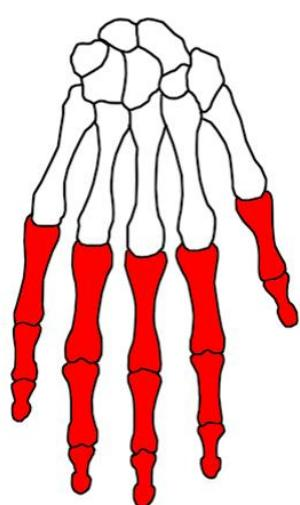

phalanges



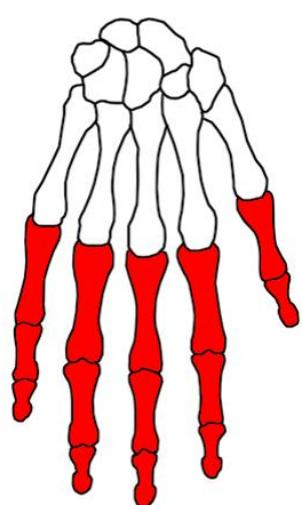

phalanges



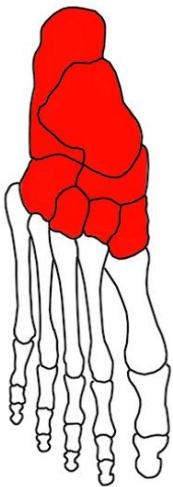

tarse



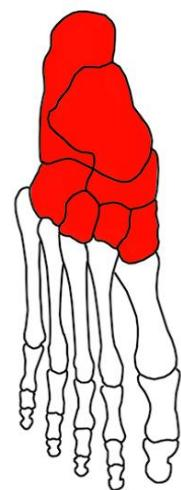

tarse



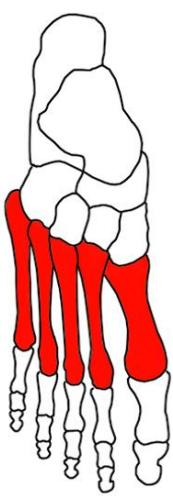

métatarse



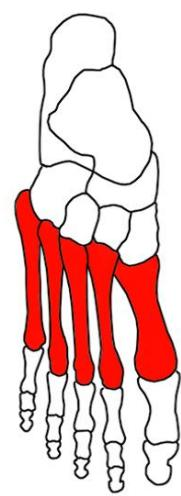

métatarse



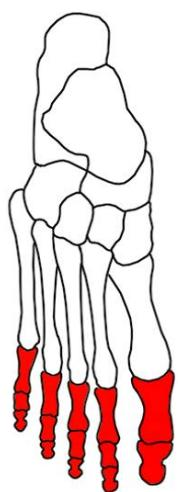

phalanges



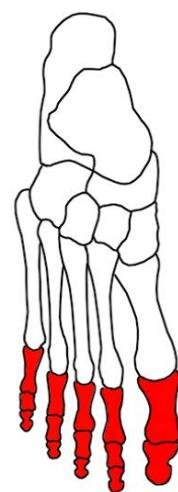

phalanges



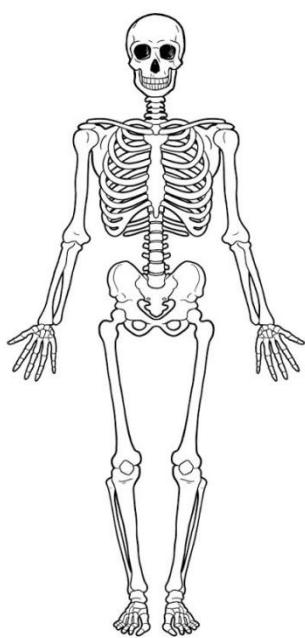

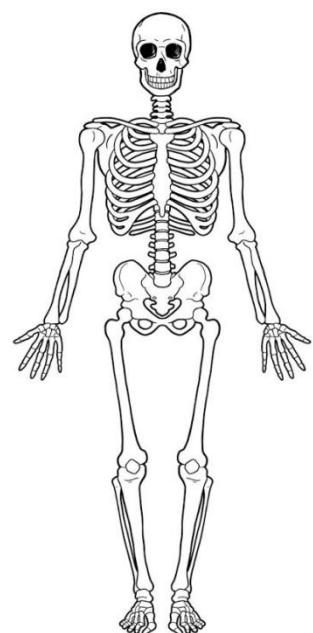

Le squelette

