choroïde



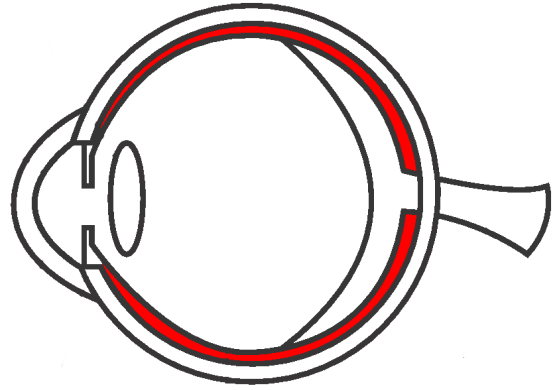

choroïde



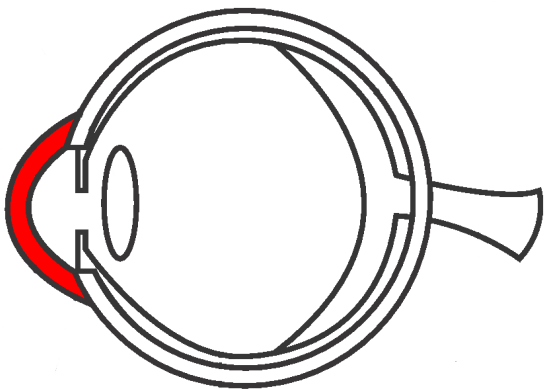

cornée



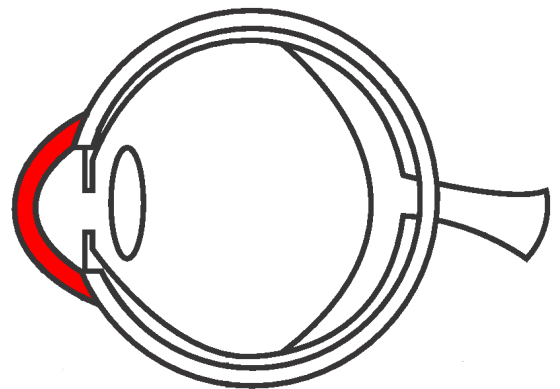

cornée



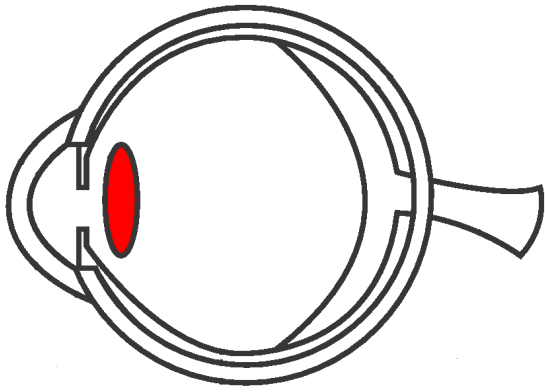

cristallin



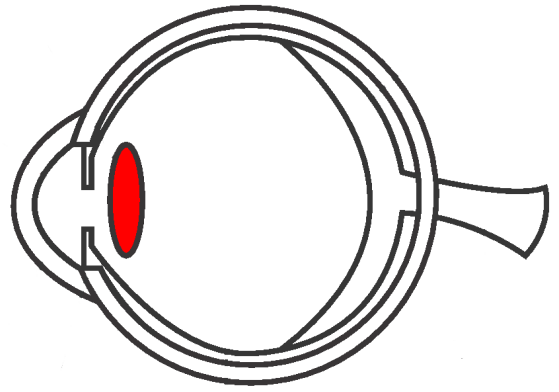

cristallin



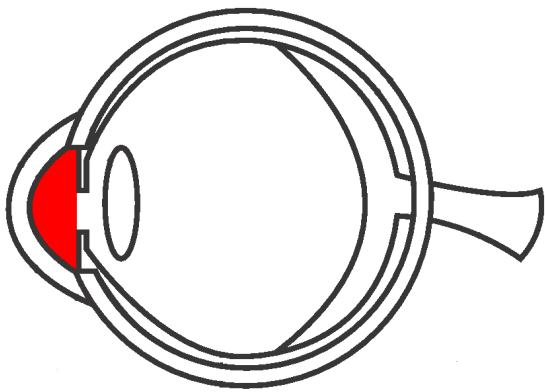

humeur aqueuse



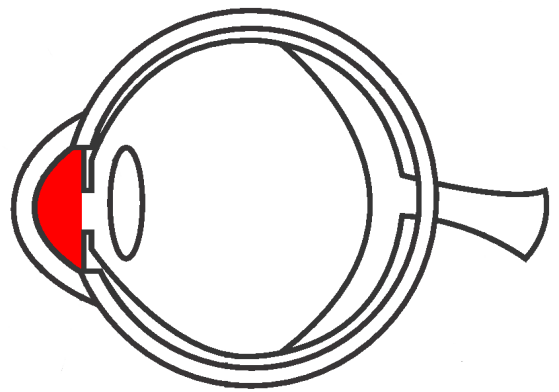

humeur aqueuse



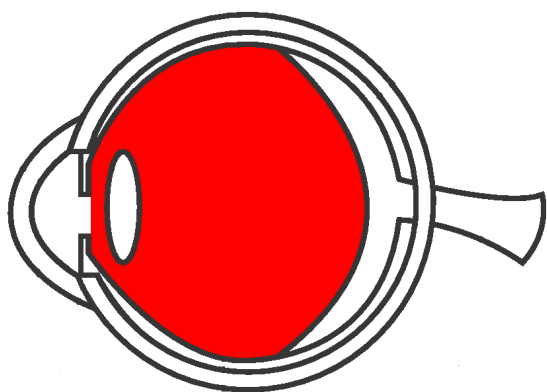

humeur vitrée



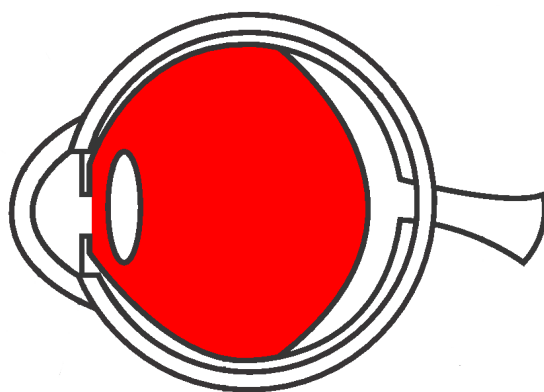

humeur vitrée



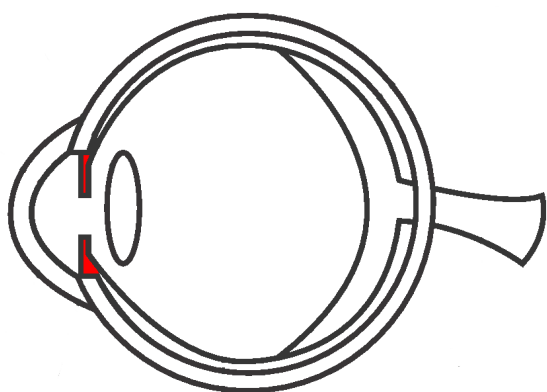

iris



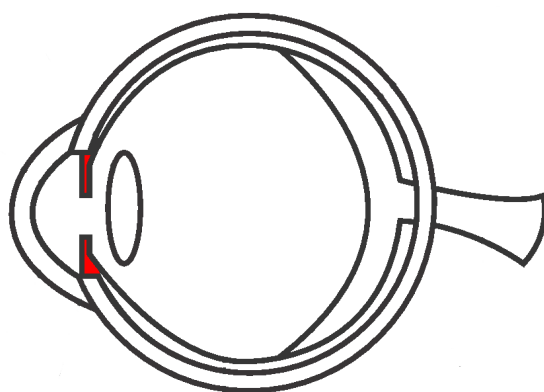

iris



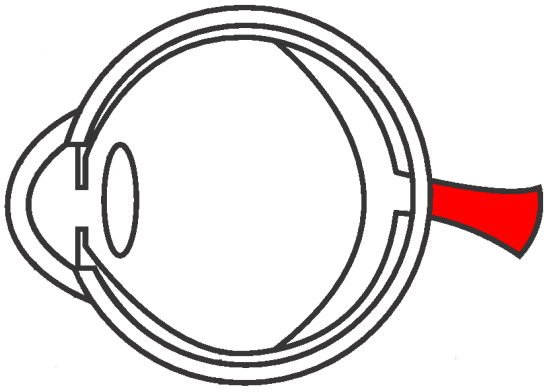

nerf optique



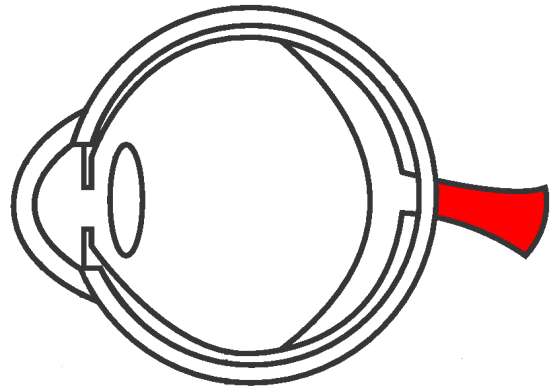

nerf optique



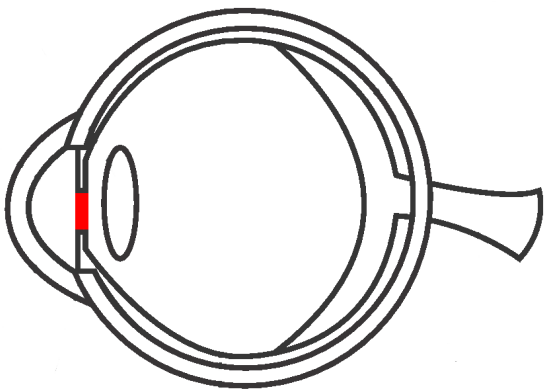

pupille



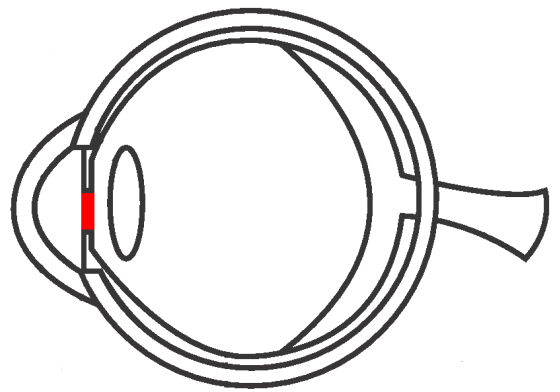

pupille



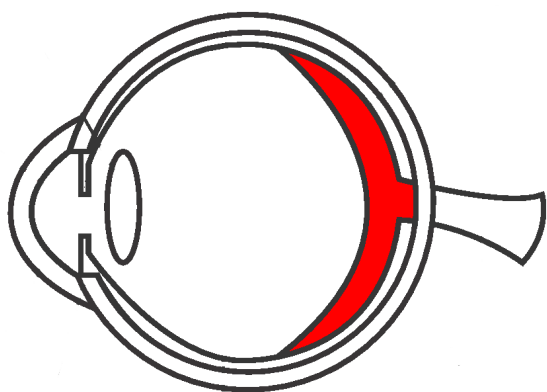

rétine



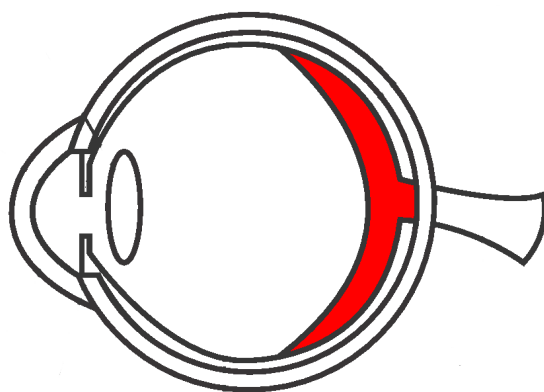

rétine



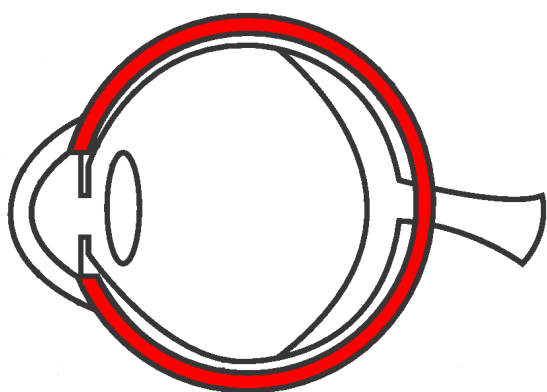

sclérotique



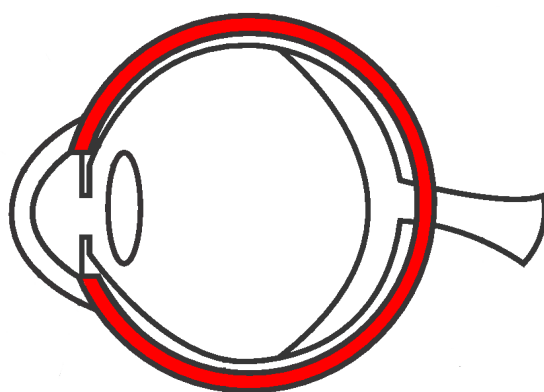

sclérotique



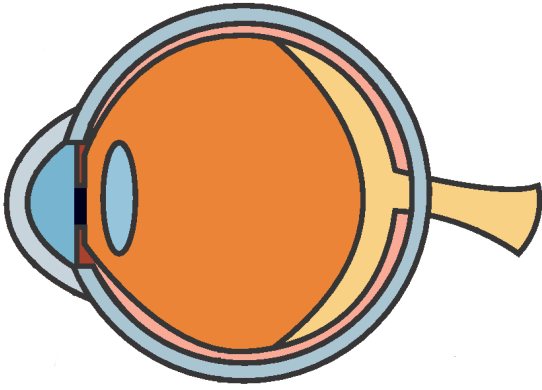

œil



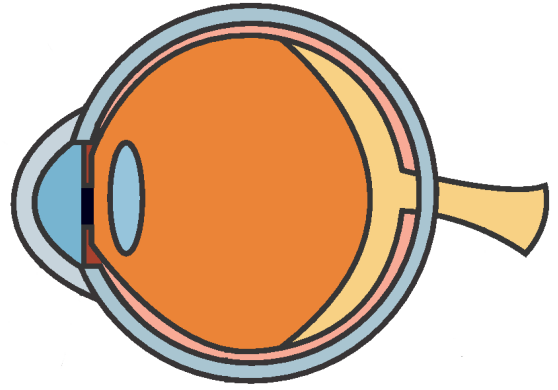

œil



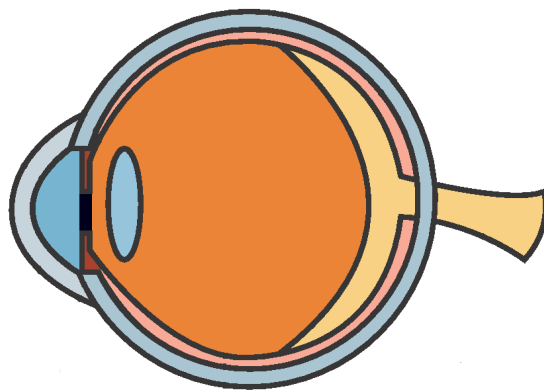

Anatomie de
l'œil