colonne
vertébrale



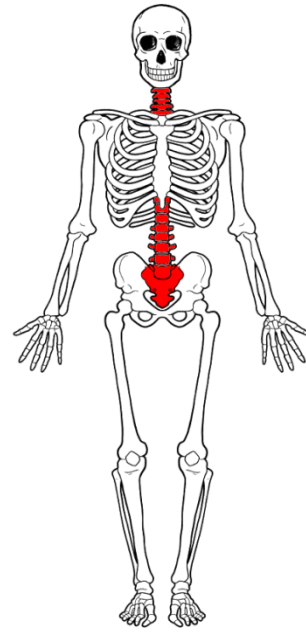

colonne
vertébrale



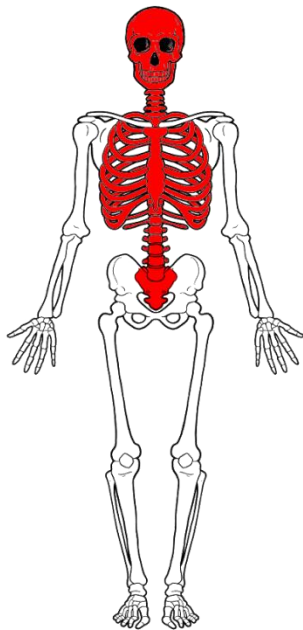

squelette axial



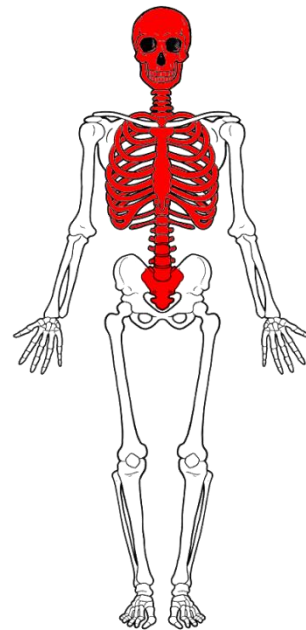

squelette axial



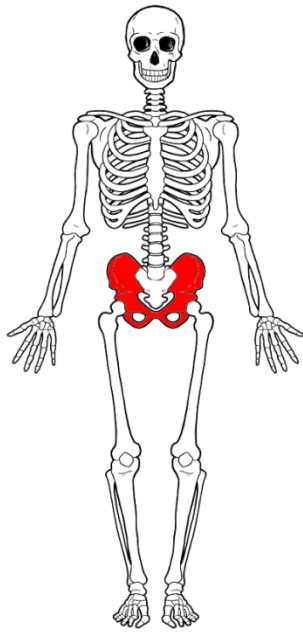

os iliaque



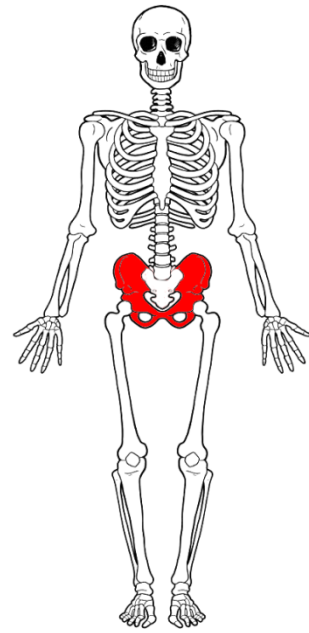

os iliaque