colonne vertébrale



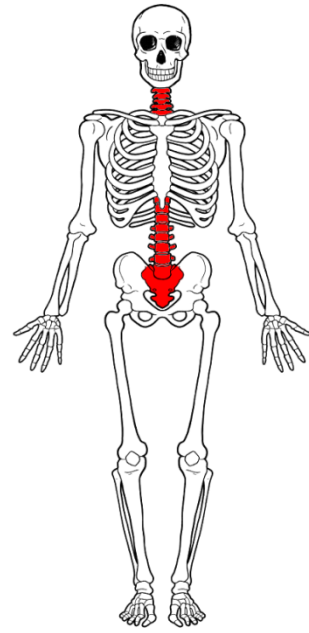

colonne vertébrale



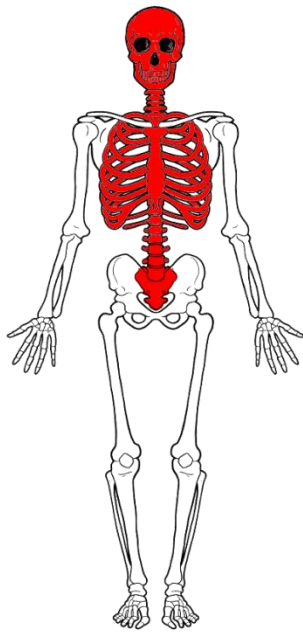

squelette axial



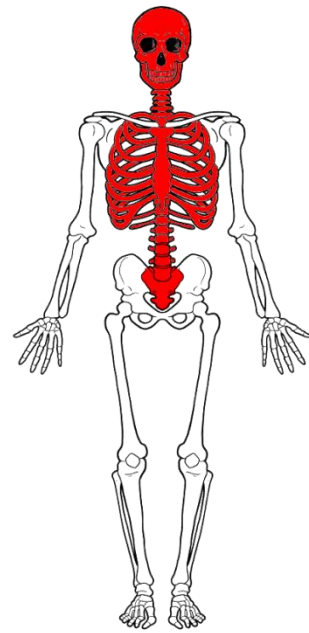

squelette axial



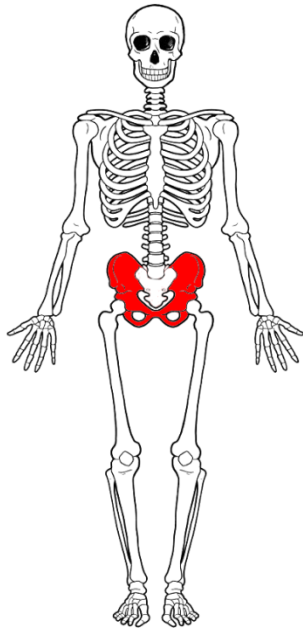

*os iliaque*



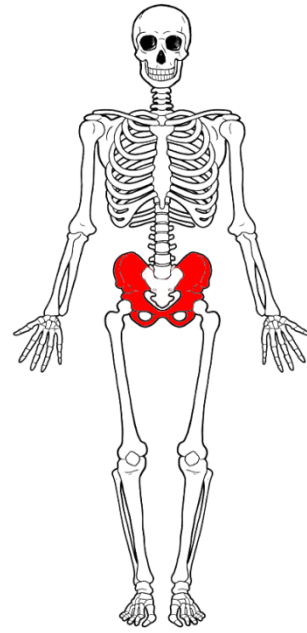

*os iliaque*