canaux semi-  
circulaires



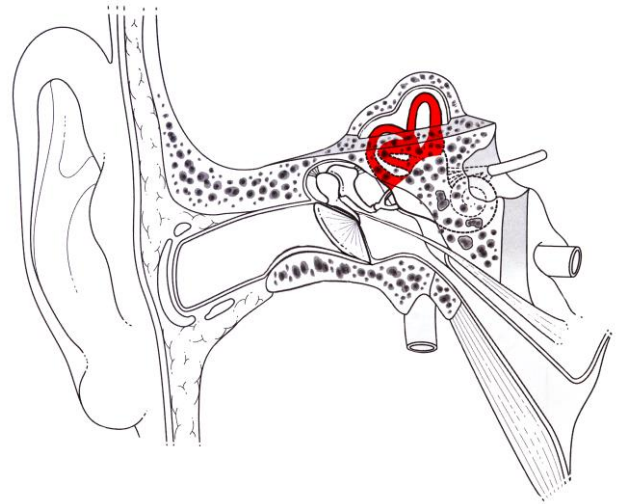

canaux semi-  
circulaires



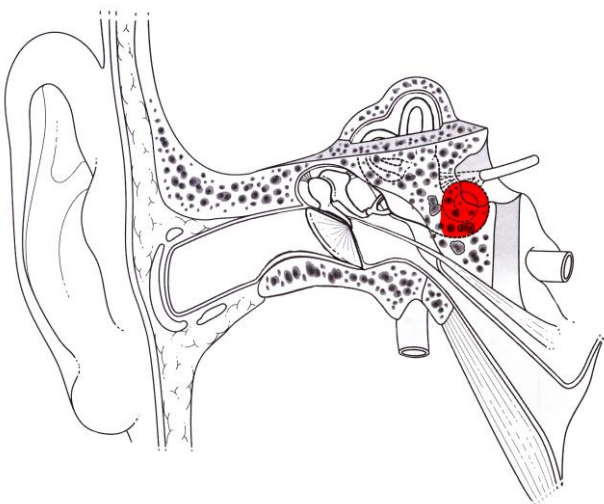

cochlée



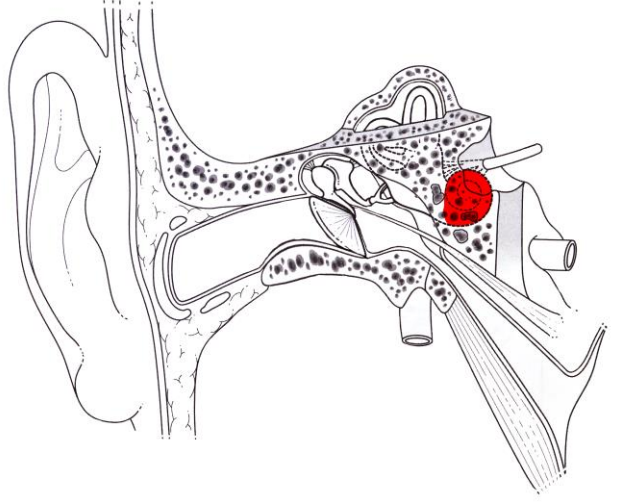

cochlée



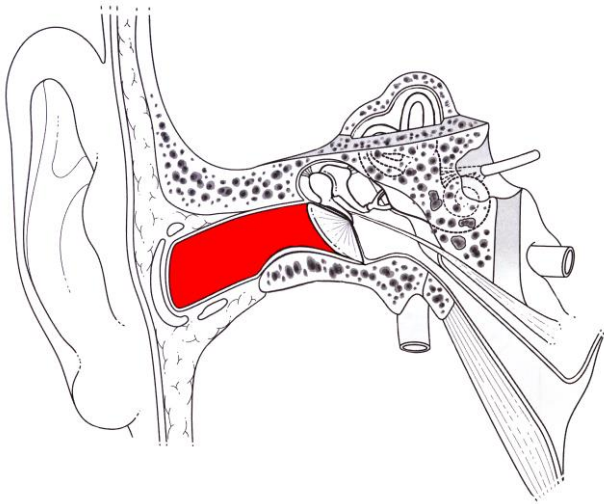

conduit auditif  
externe



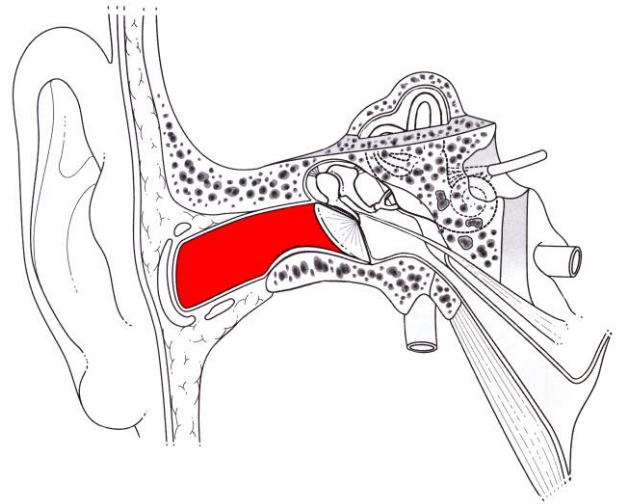

conduit auditif  
externe



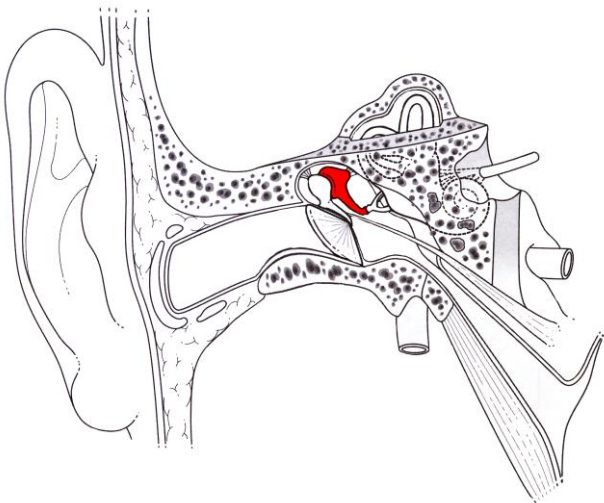

enclume



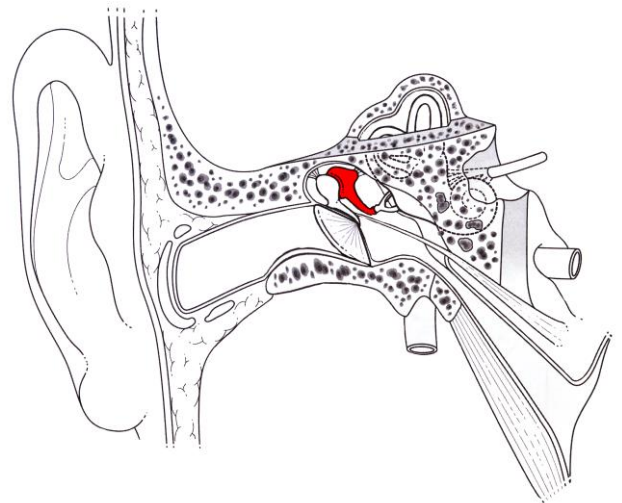

enclume



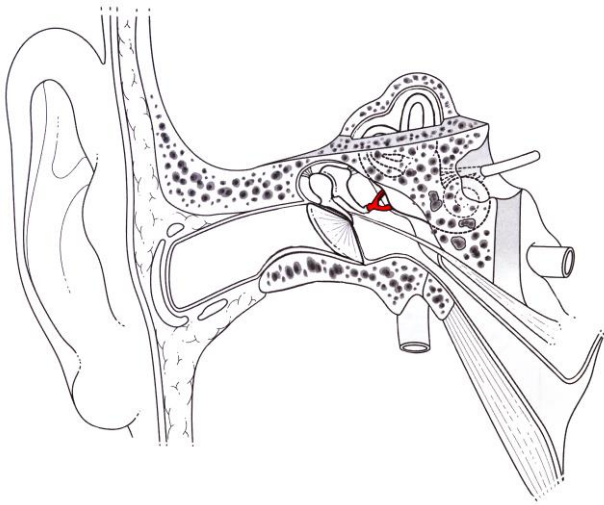

étrier



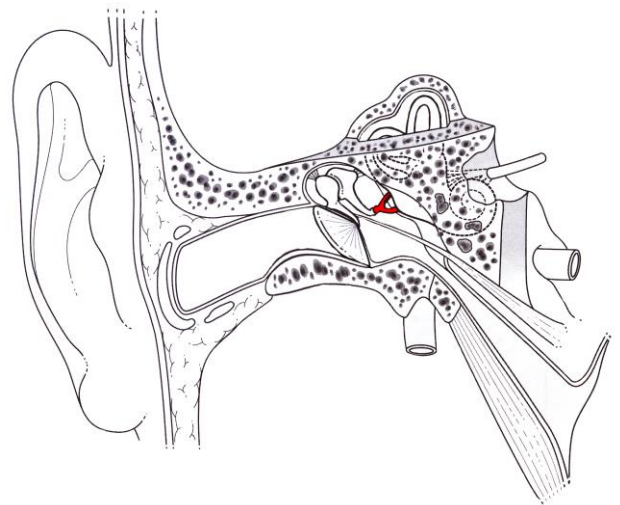

étrier



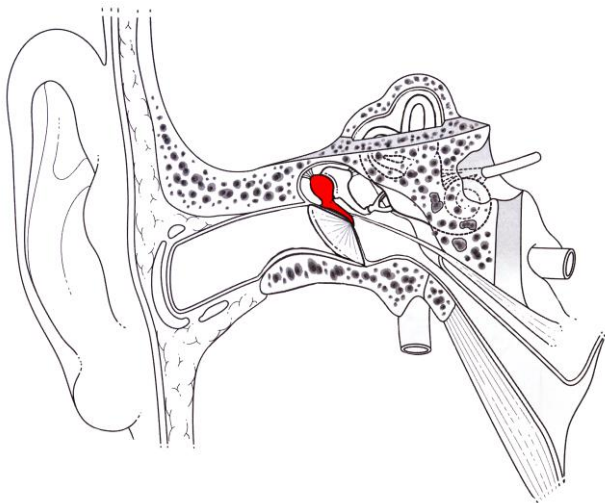

marteau



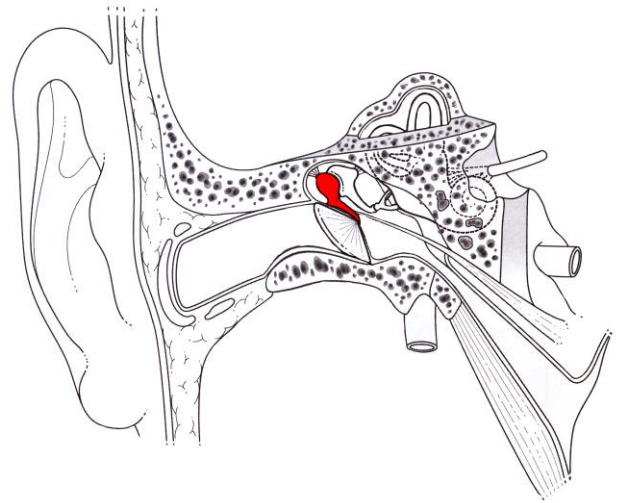

marteau



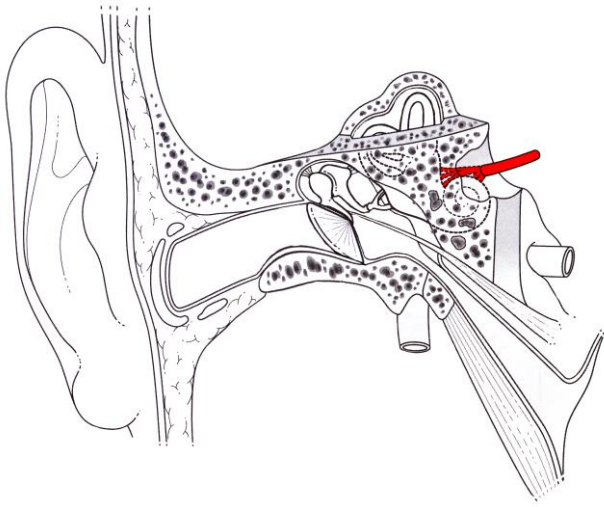

nerf auditif



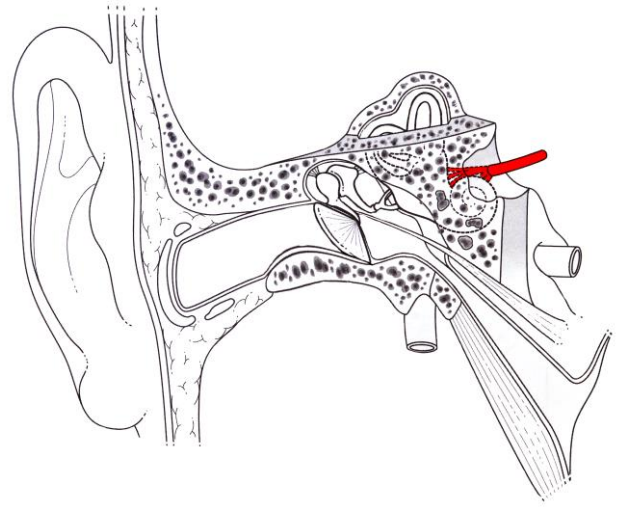

nerf auditif



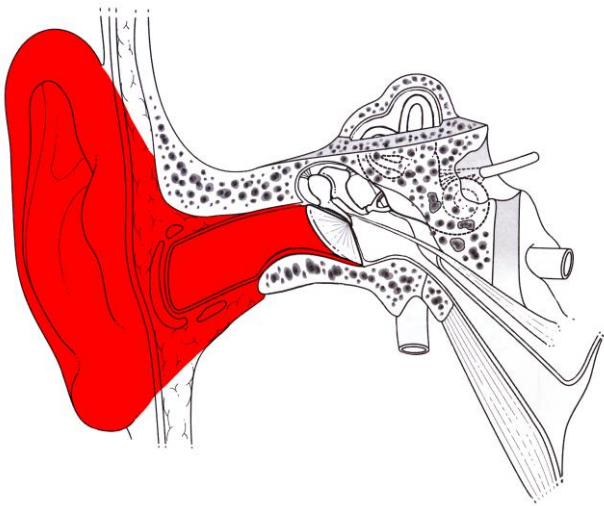

oreille externe



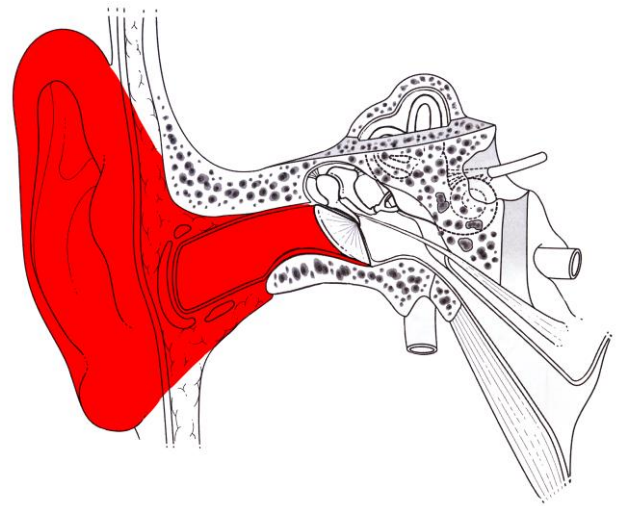

oreille externe



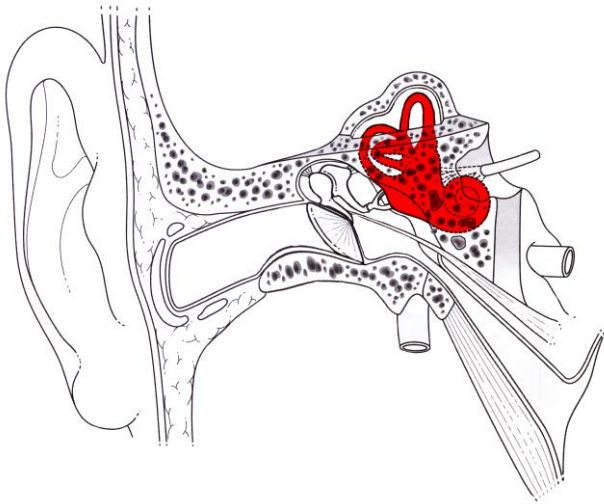

oreille interne



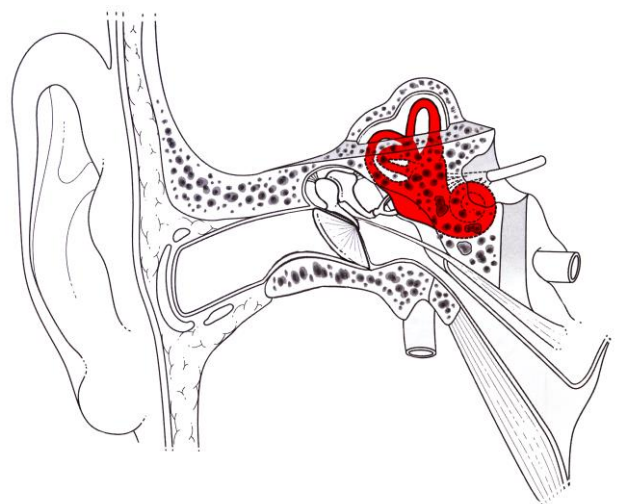

oreille interne



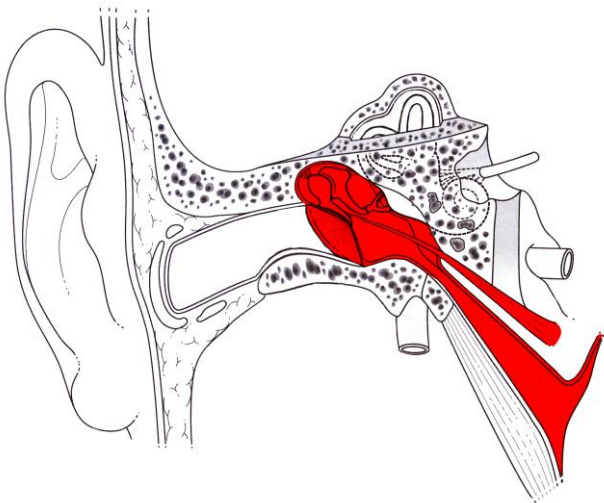

oreille moyenne



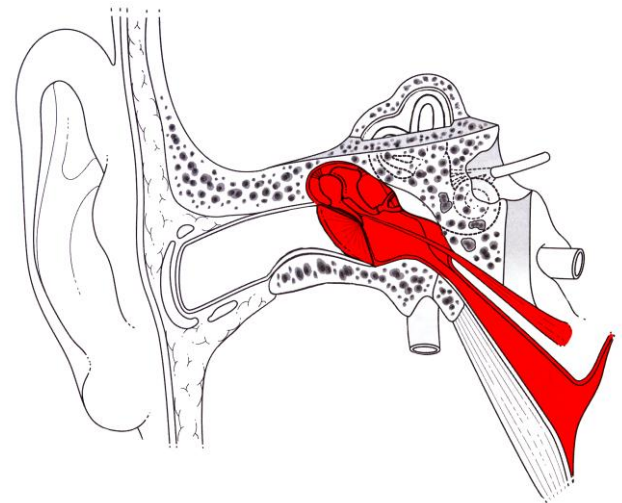

oreille moyenne



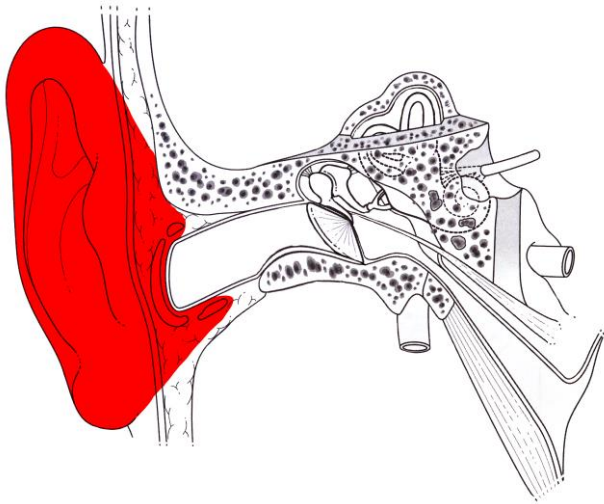

pavillon



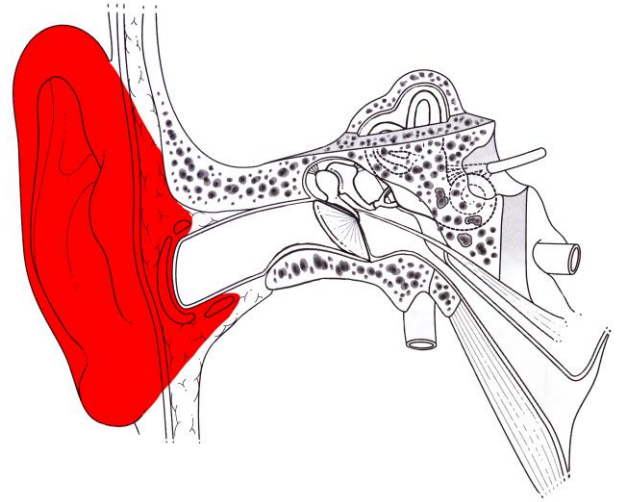

pavillon



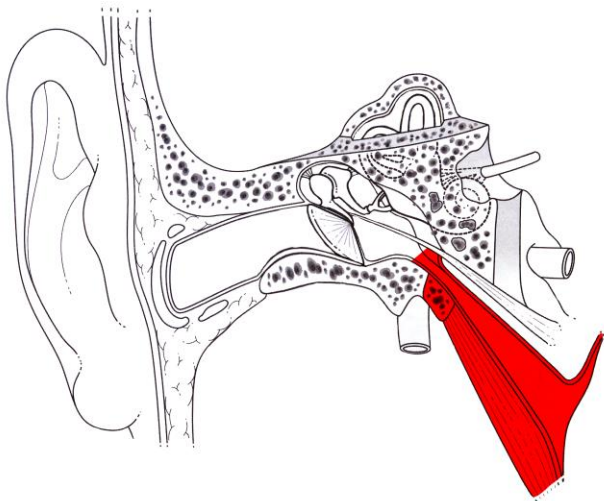

trompe  
d'Eustache



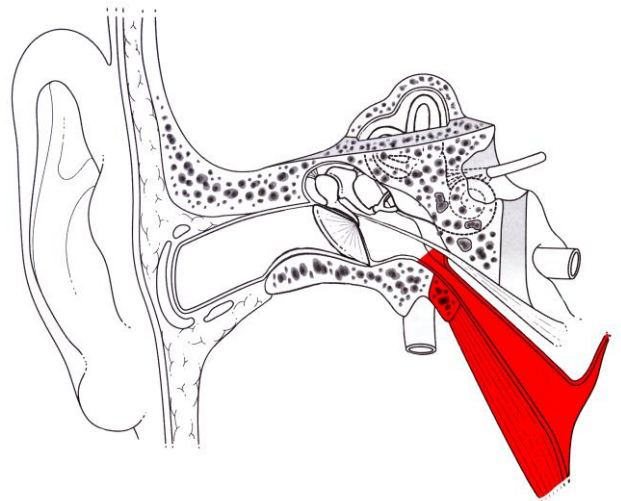

trompe  
d'Eustache



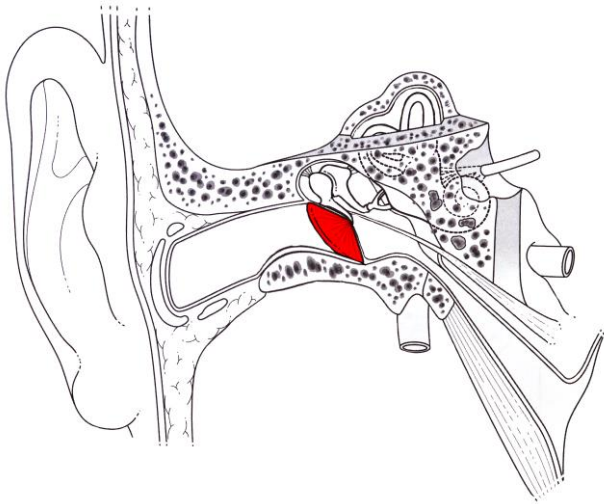

tympan



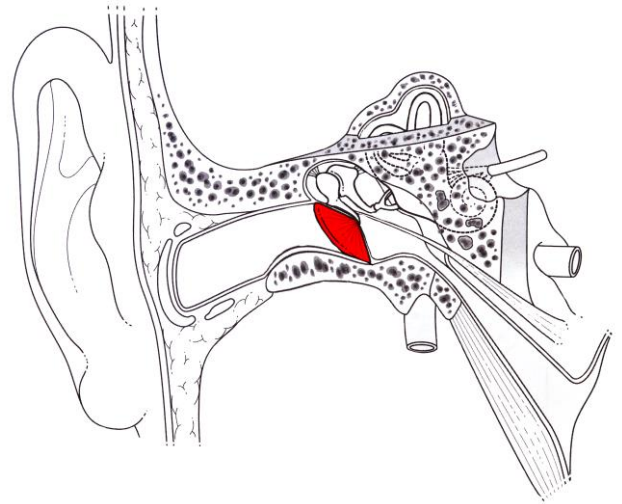

tympan



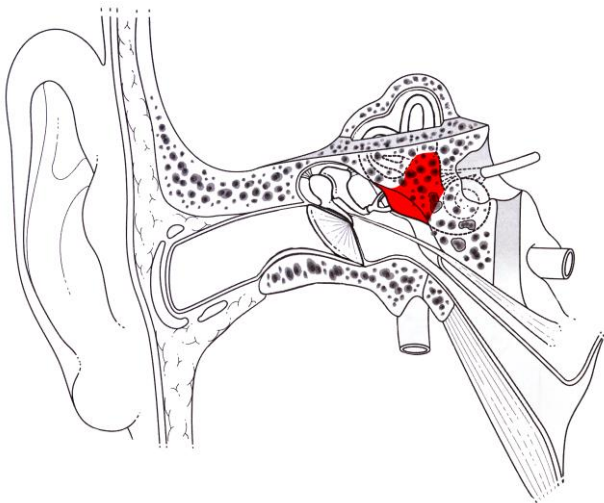

vestibule



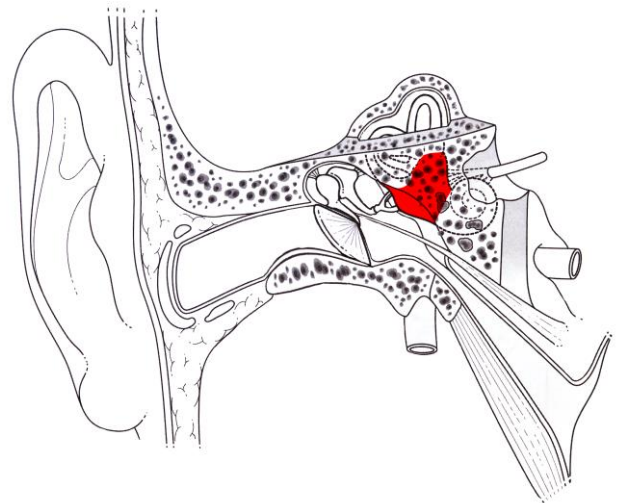

vestibule



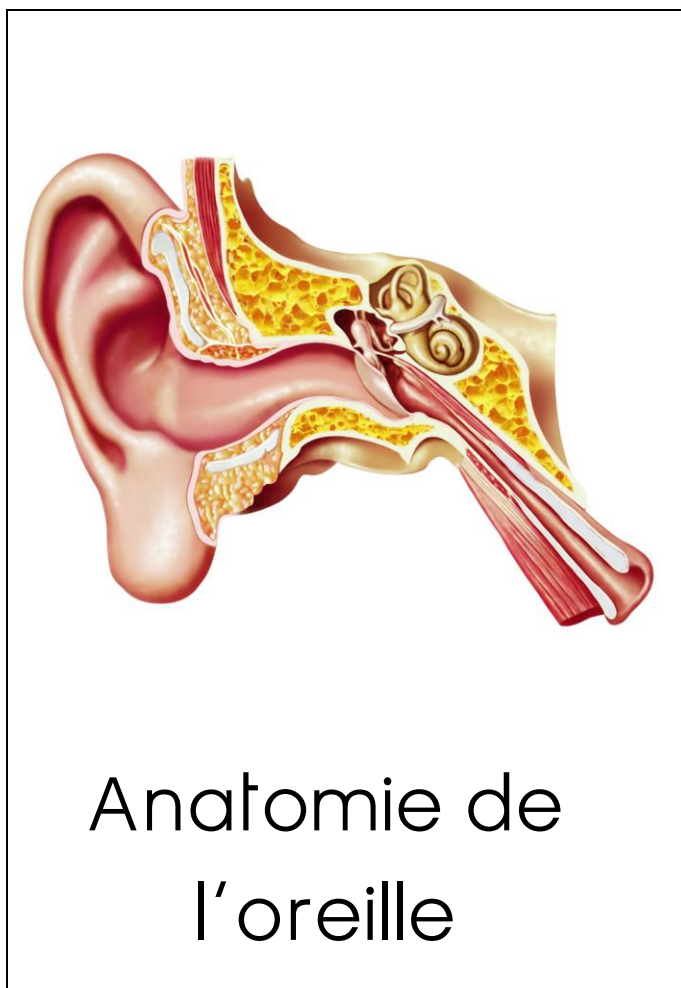

# Anatomie de l'oreille