main

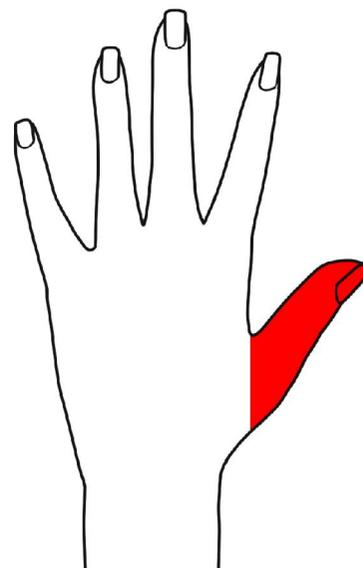

pouce

<http://montessorietcie.eklablog.com/>

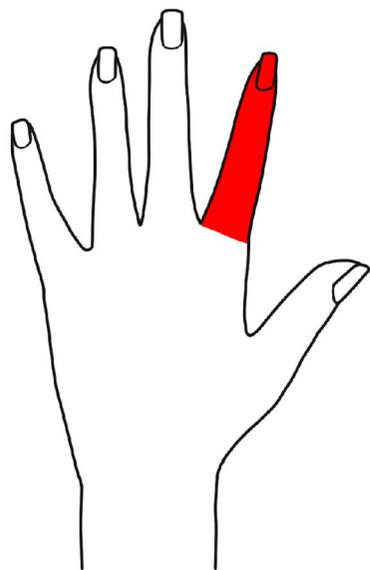

*index*



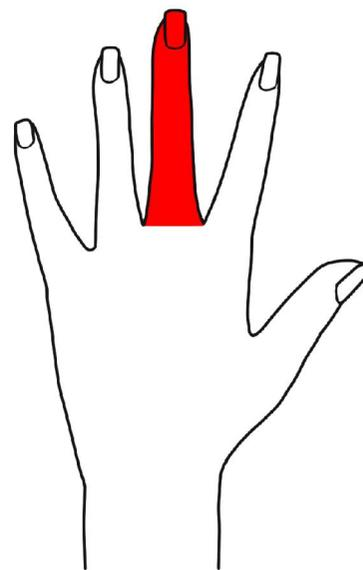

*majeur*



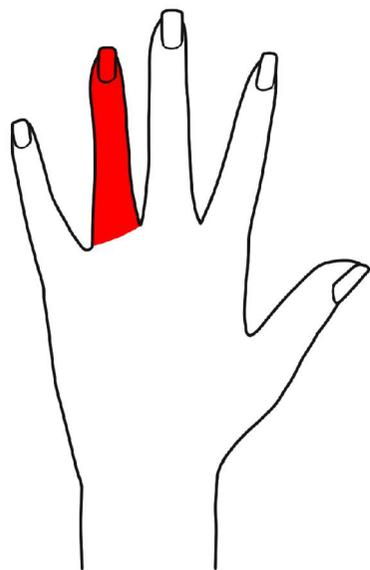

annulaire



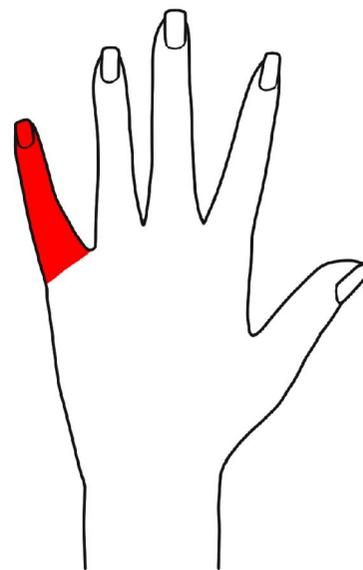

auriculaire



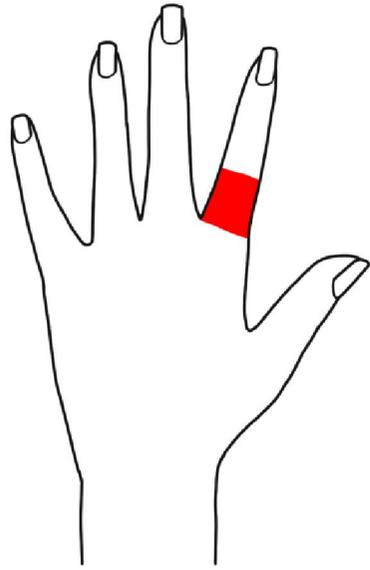

phalange



ongle



poignet

