# Le squelette



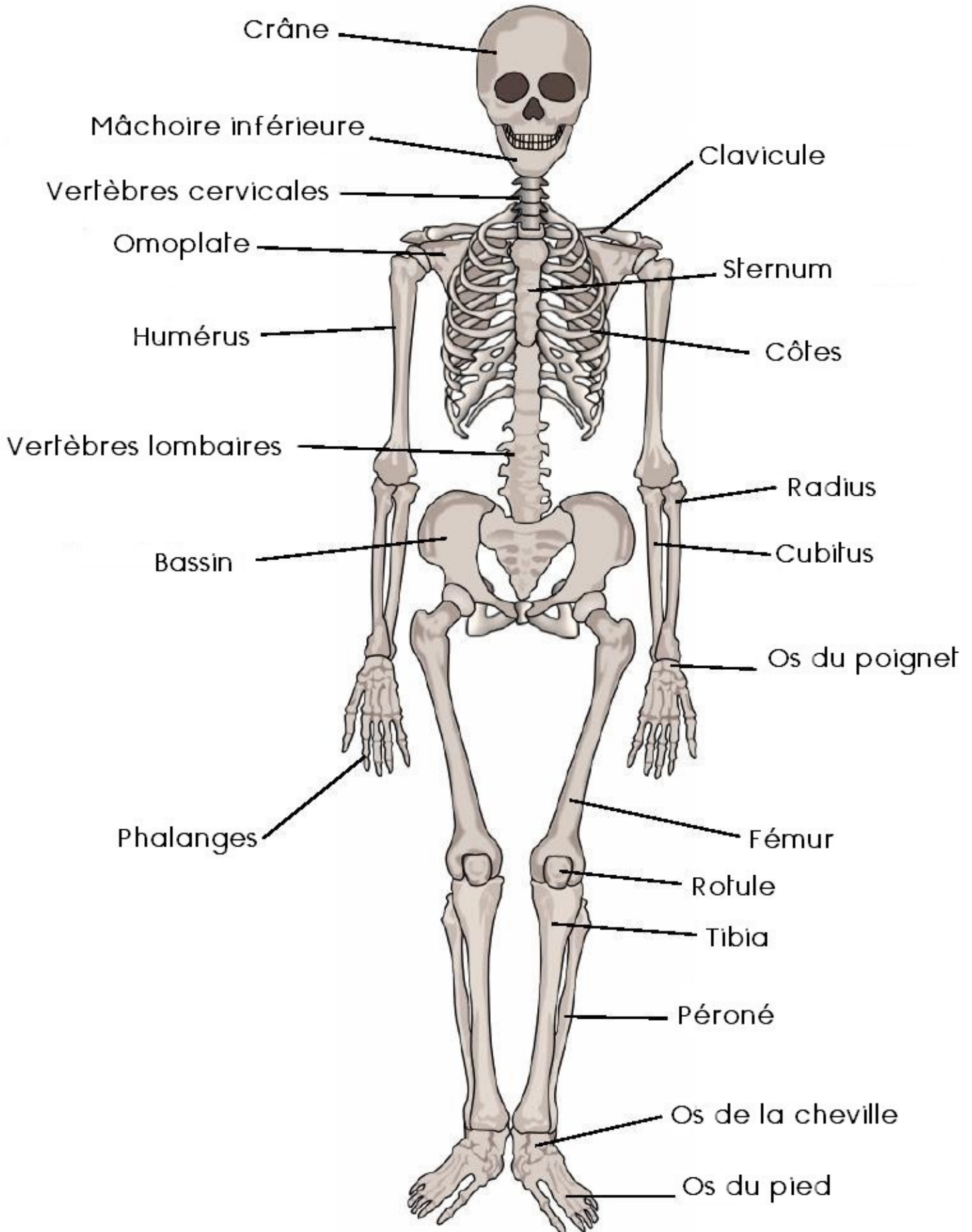

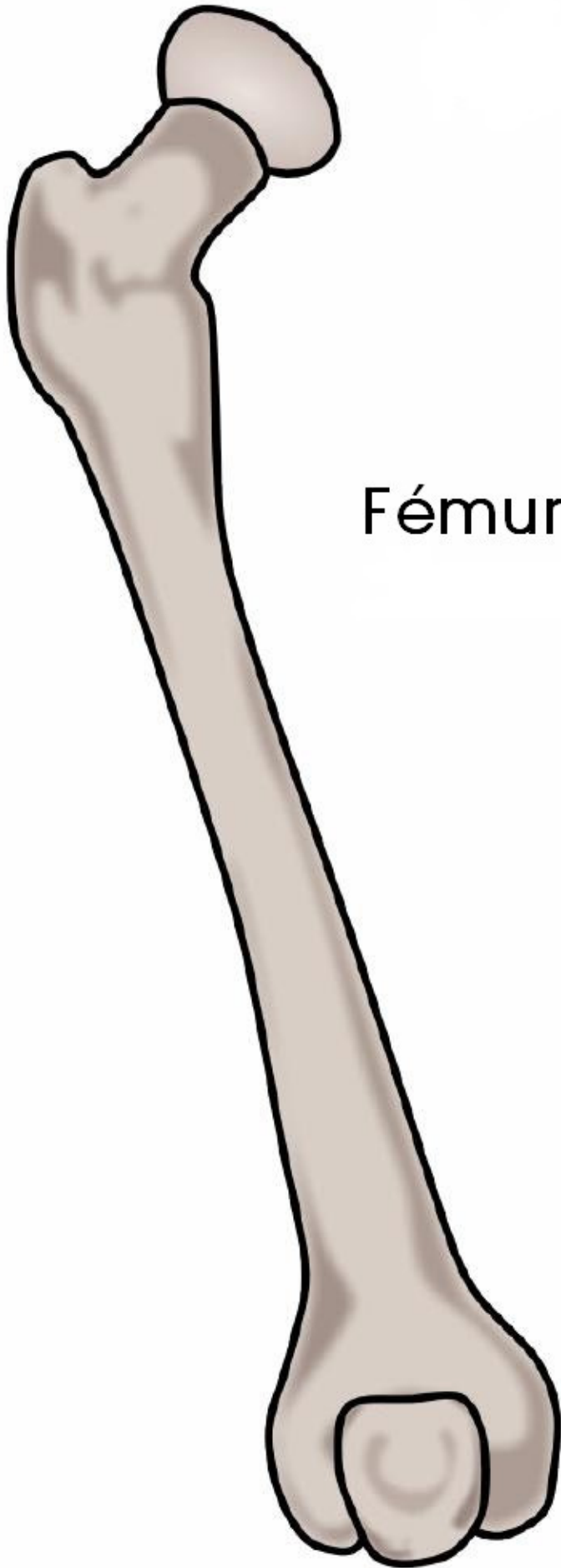

Fémur et rotule



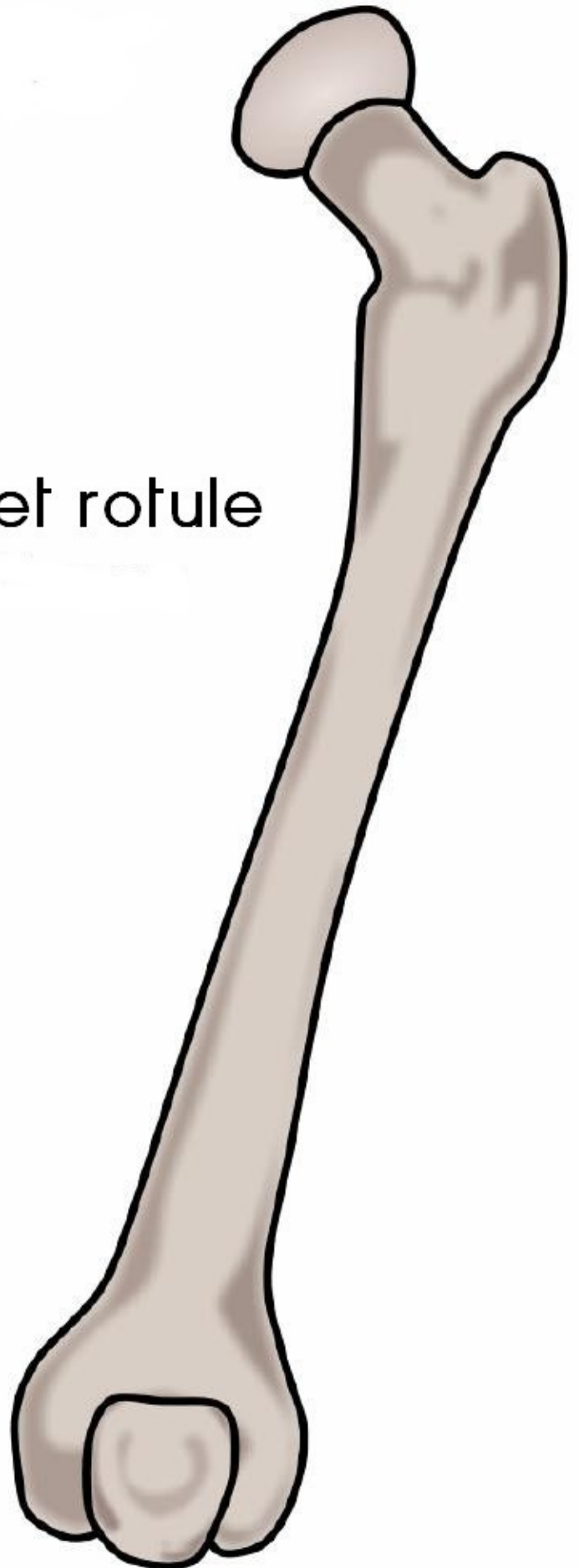

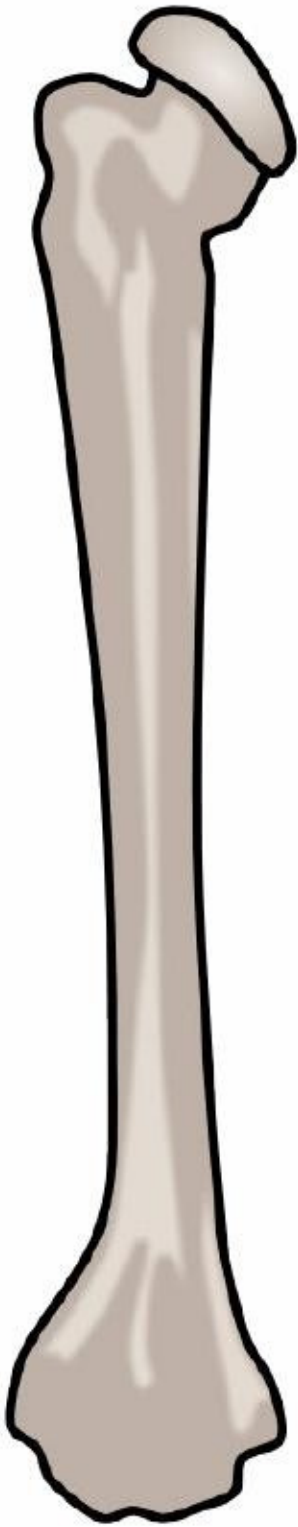

Humérus



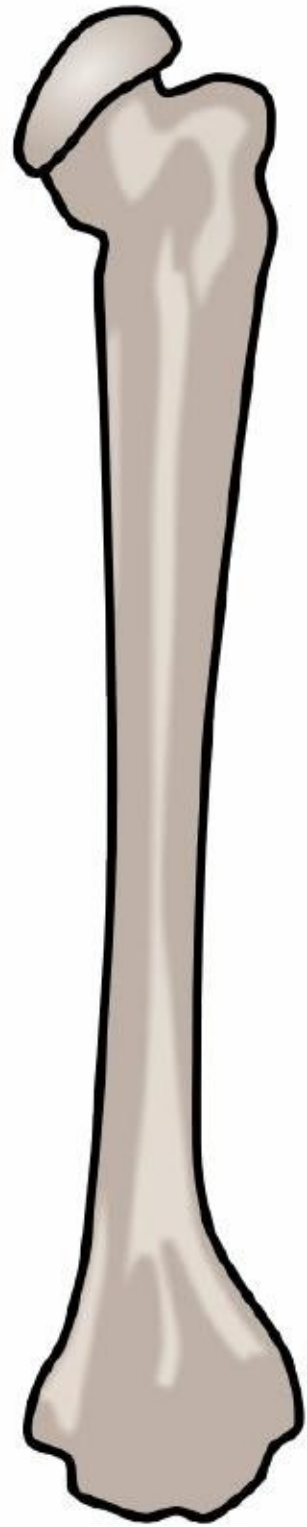

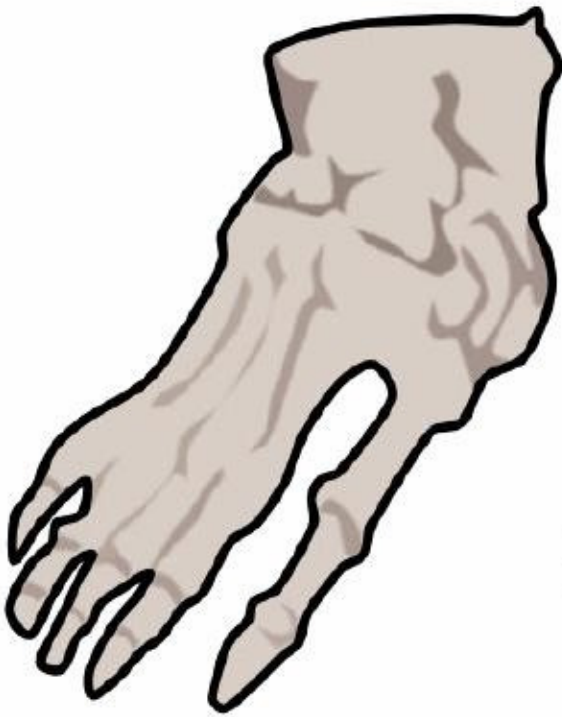

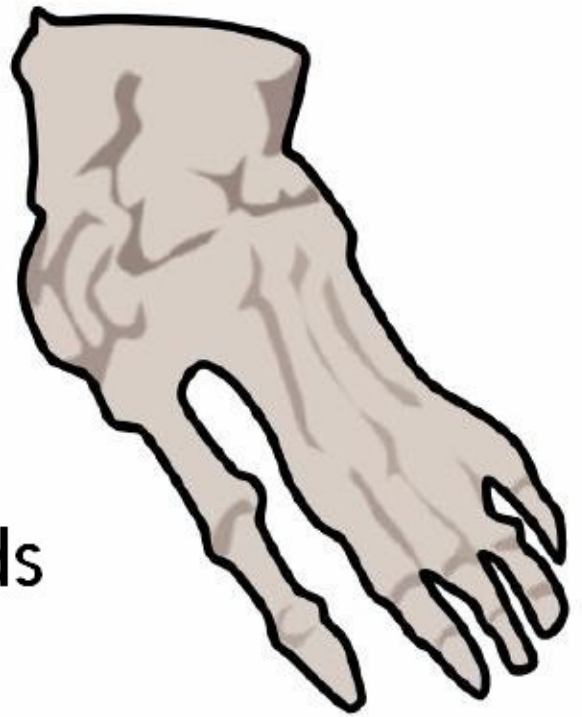

Pieds



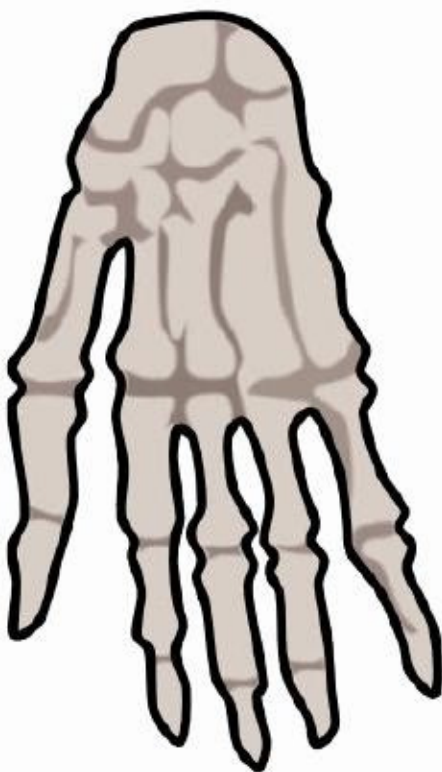

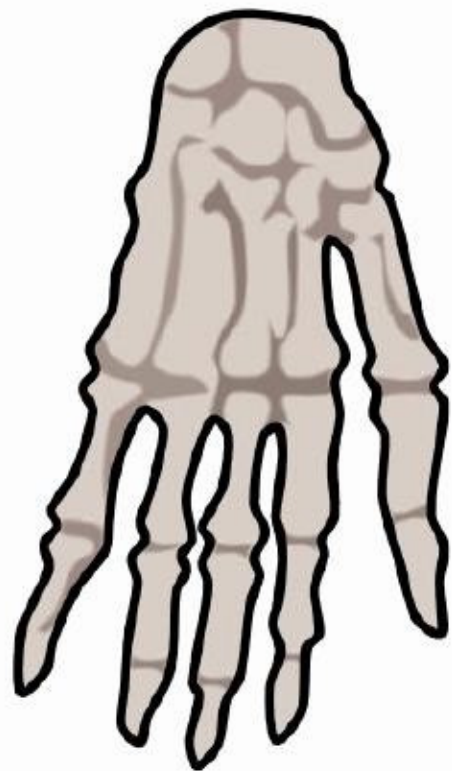

Mains

Vertèbres cervicales



Vertèbres lombaires



Bassin



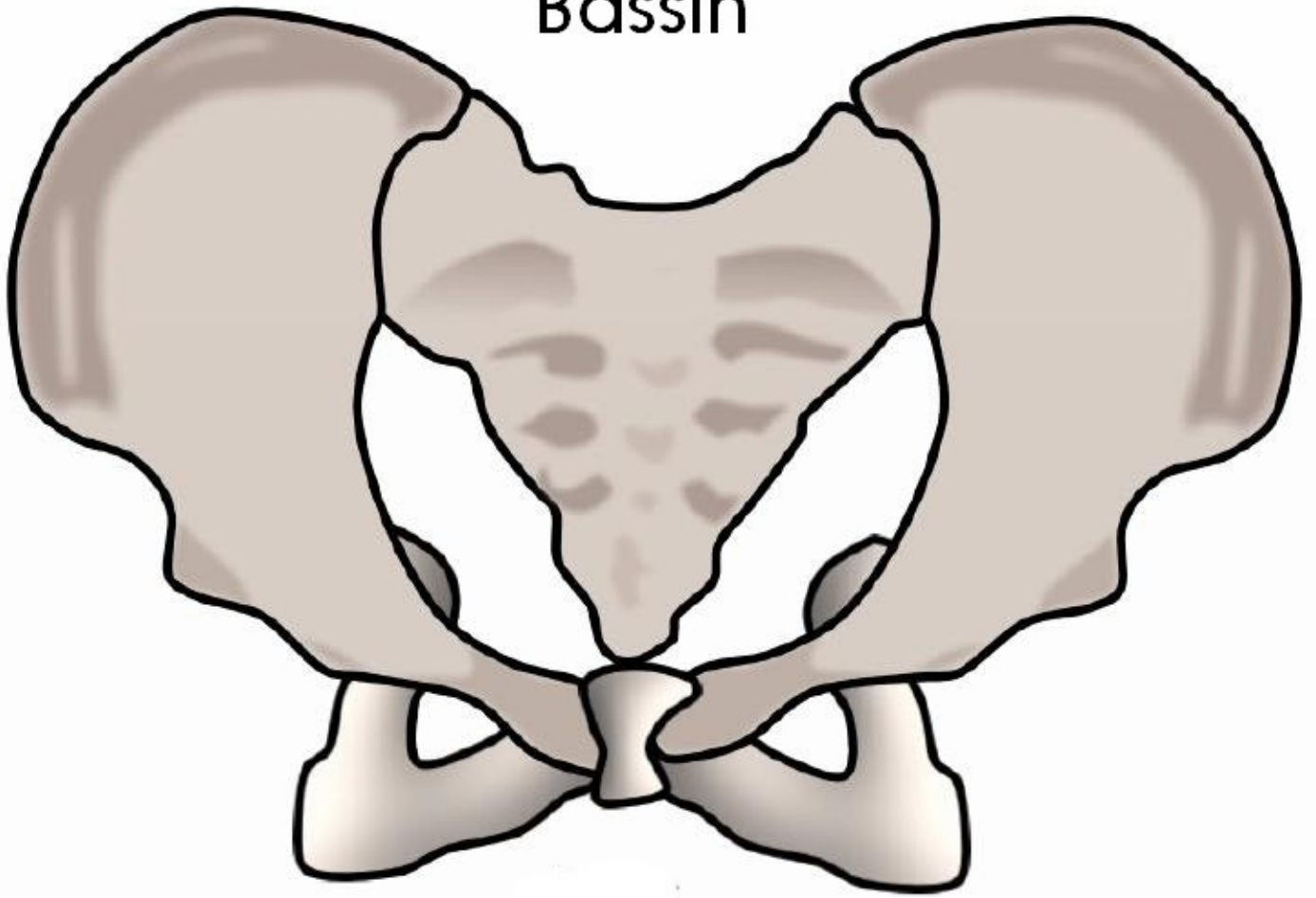

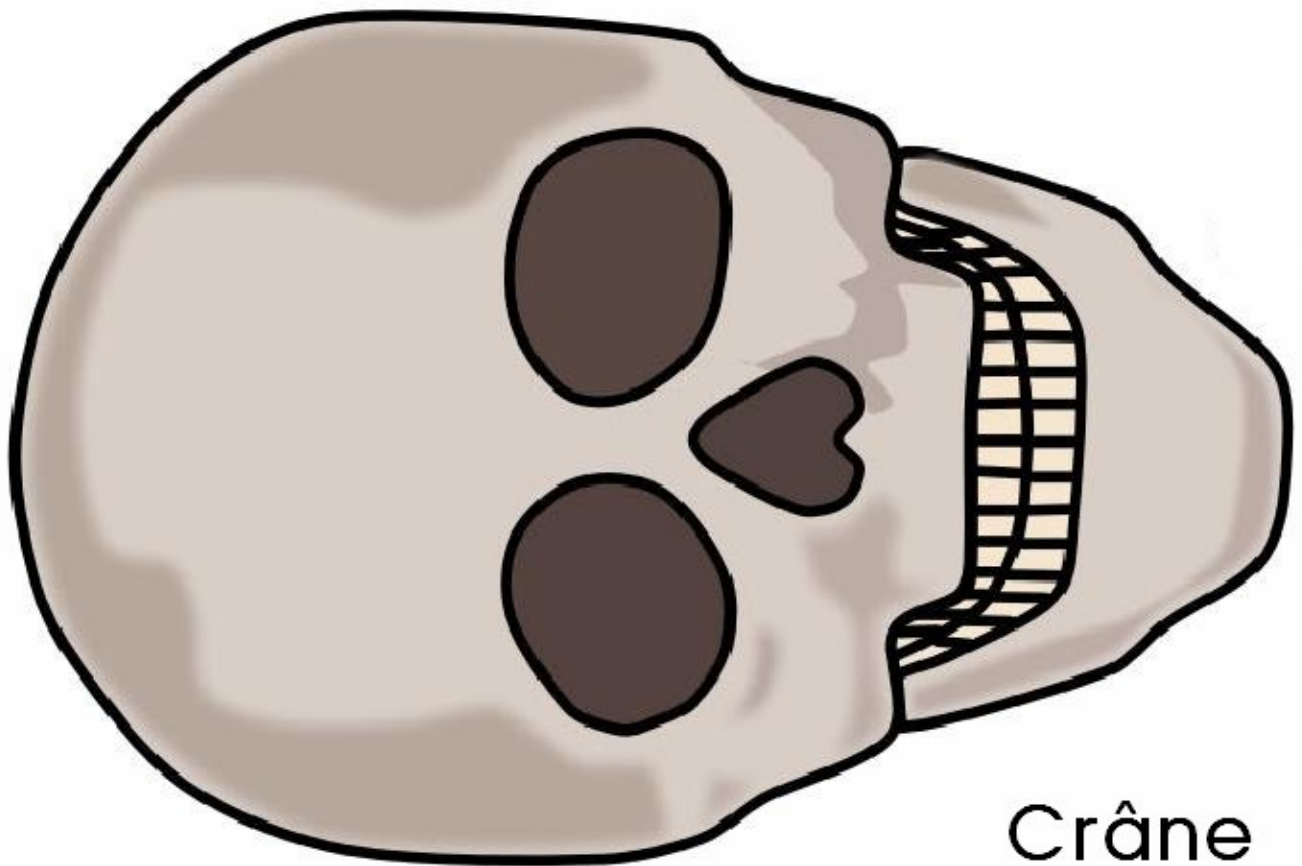

Crâne



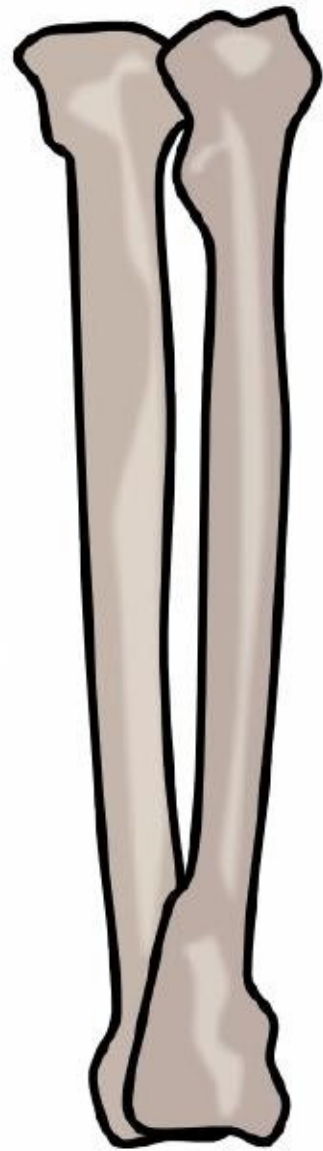

Radius et cubitus



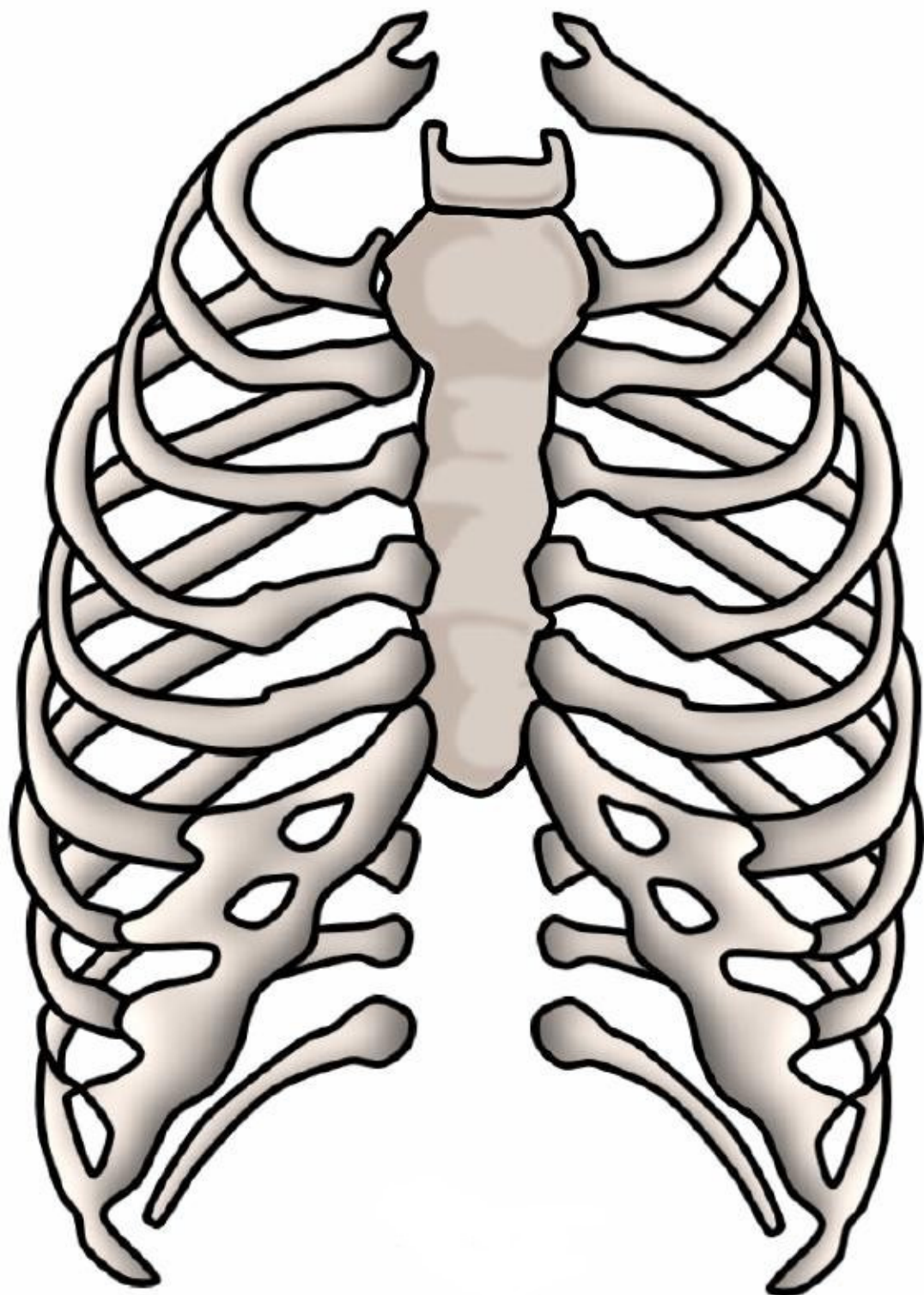

Cage thoracique





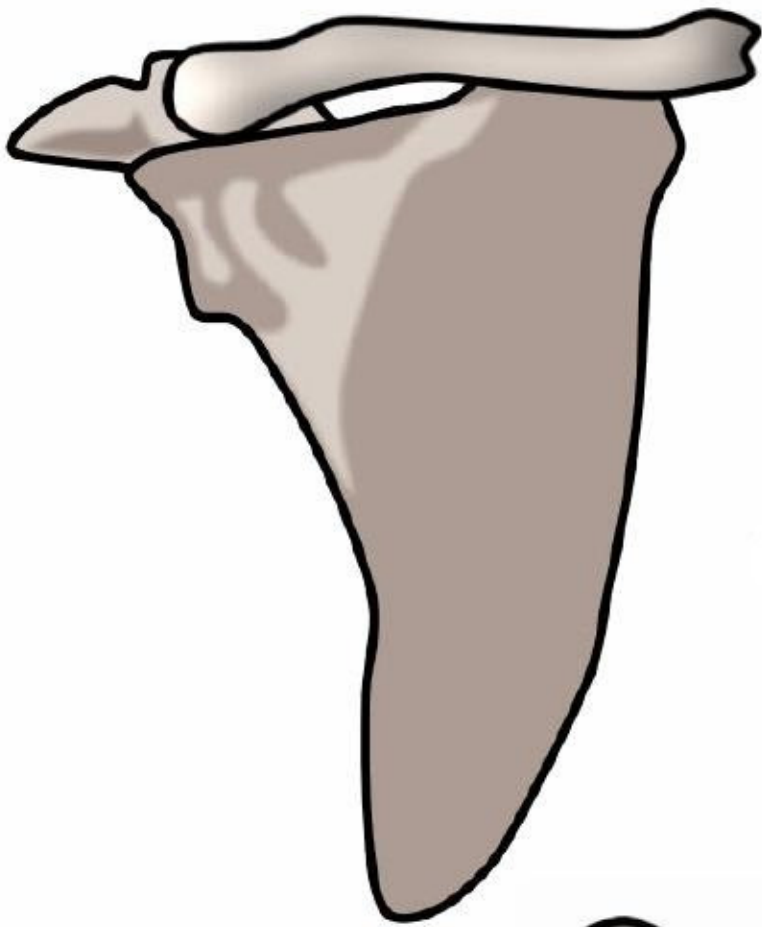

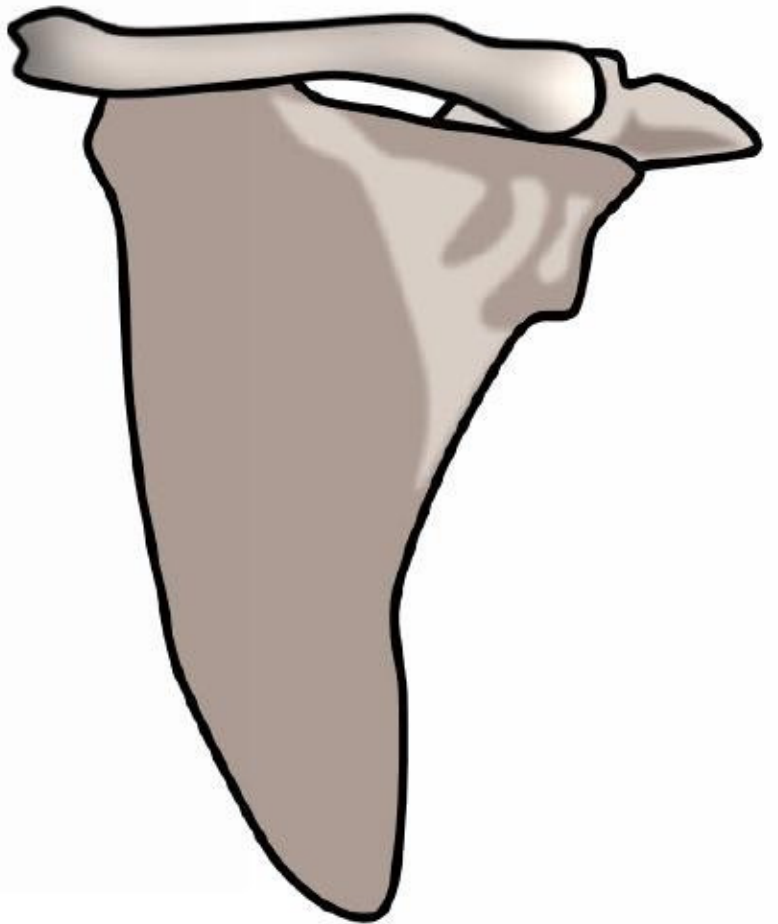

Omoplate et clavicule



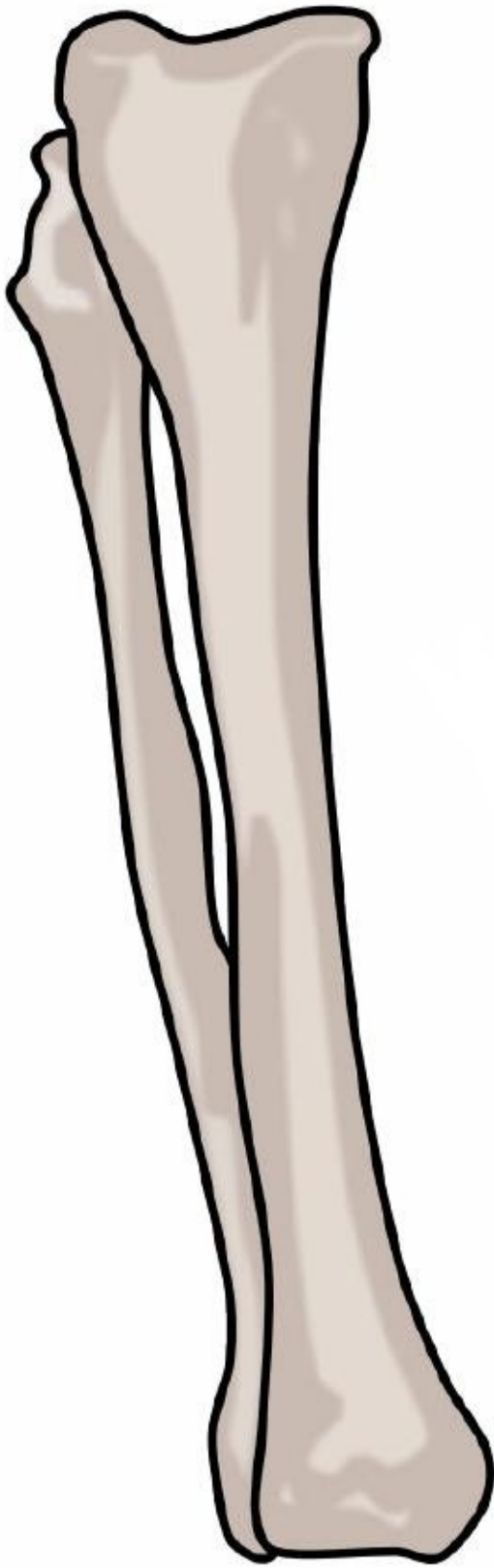

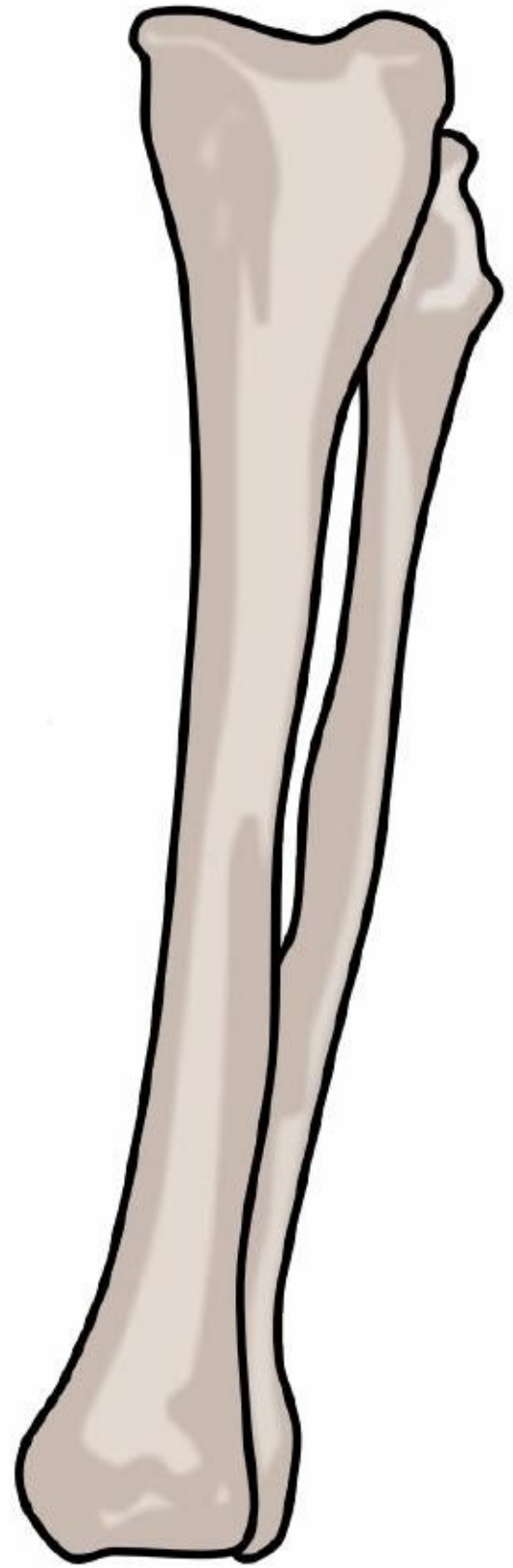

Tibia et péroné