utérus



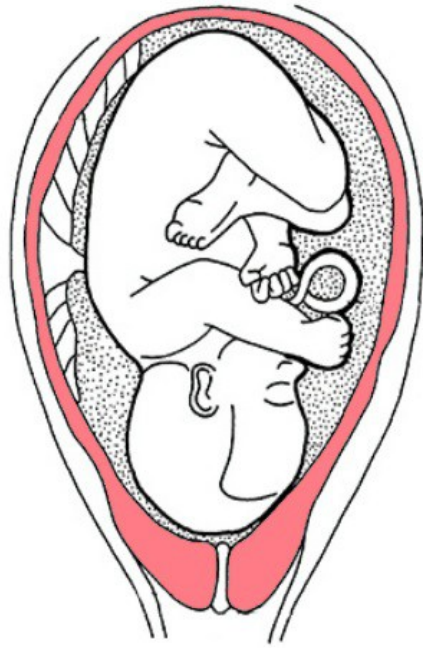

utérus



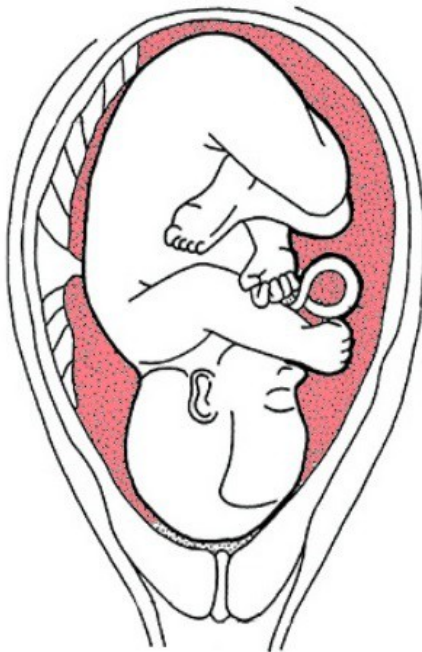

liquide amniotique



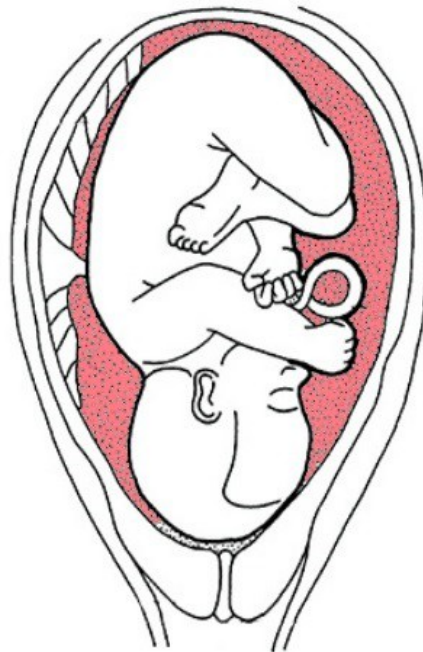

liquide amniotique



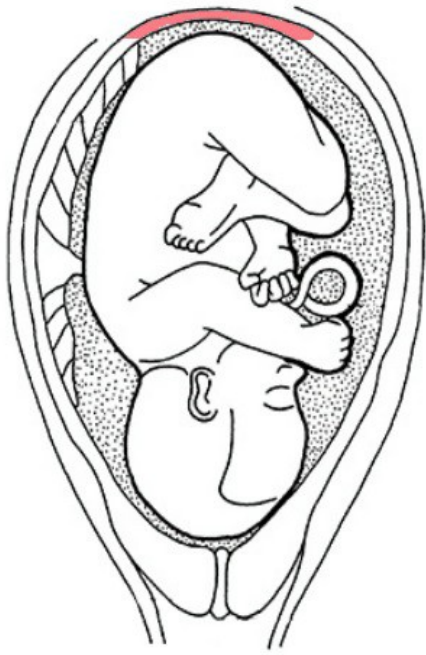

fond utérin



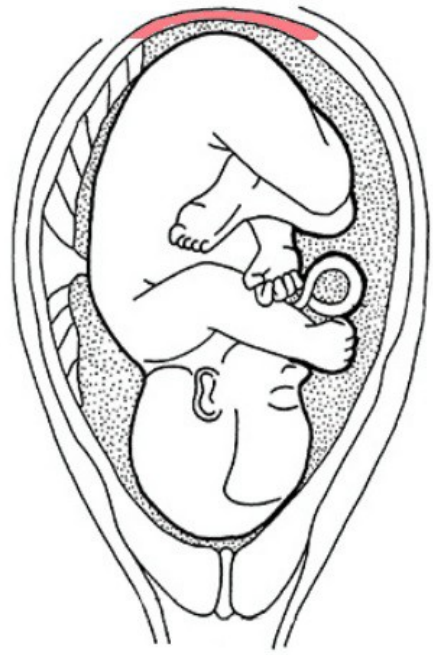

fond utérin



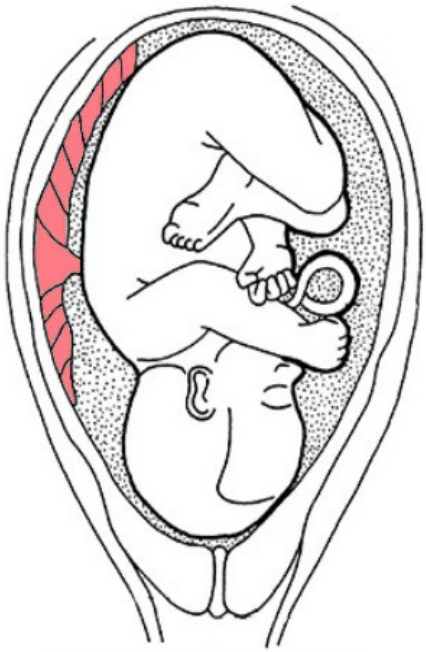

placenta



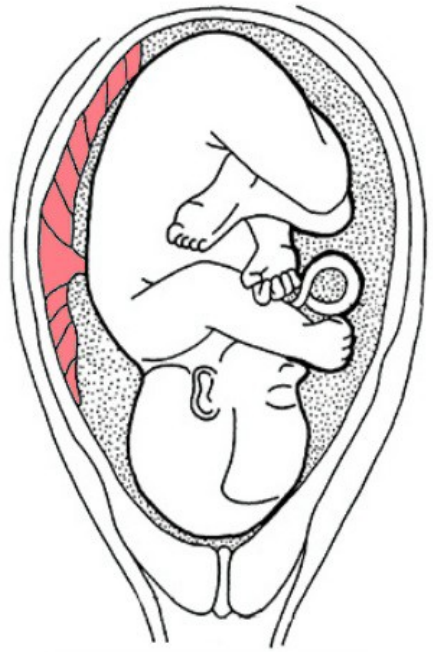

placenta



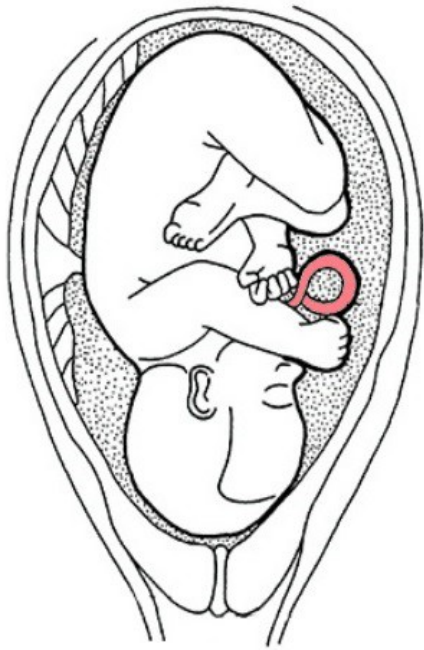

*cordón umbilical*



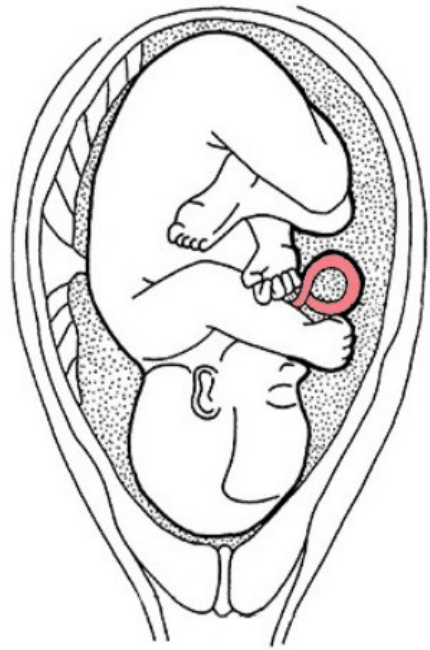

*cordón umbilical*



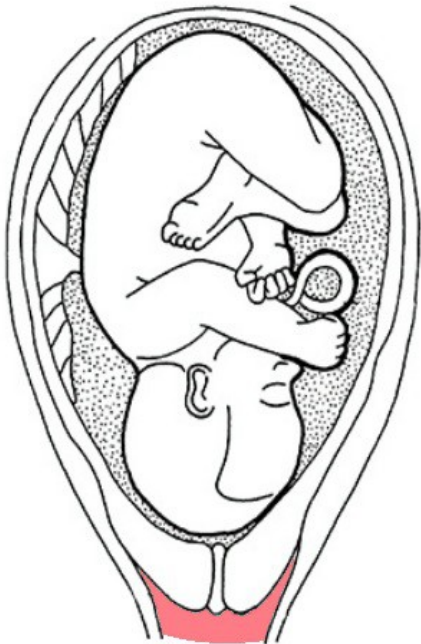

*vagin*



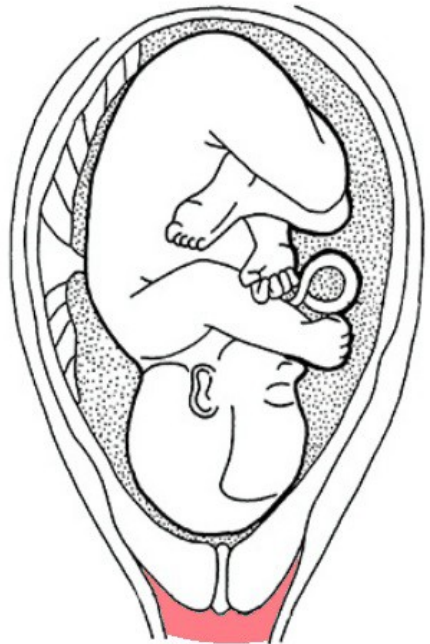

*vagin*



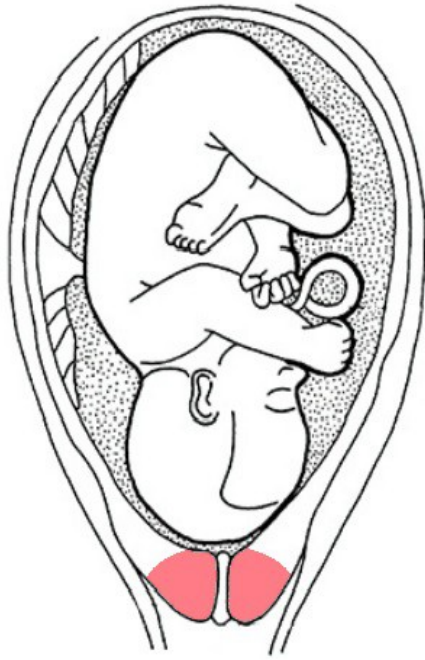

col de l'utérus



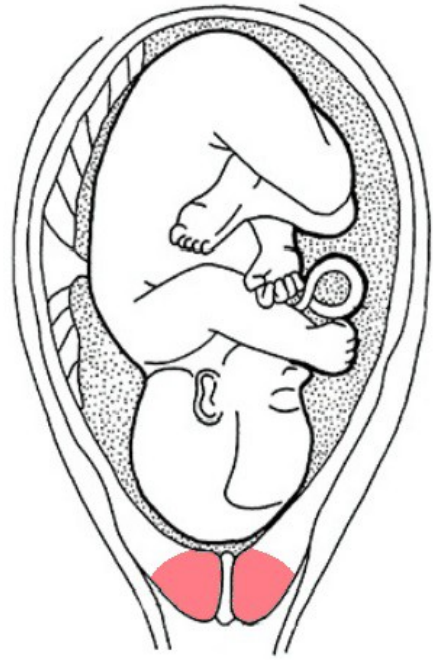

col de l'utérus



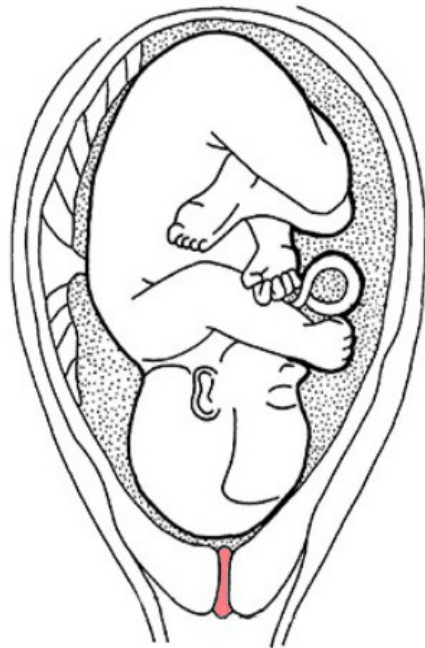

bouchon muqueux



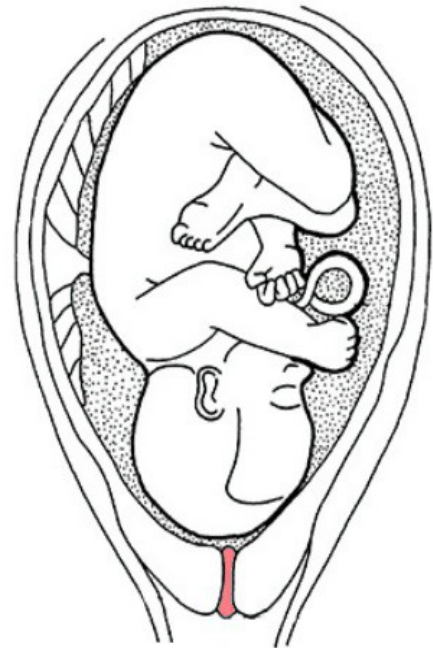

bouchon muqueux