crâne	colonne vertébrale	sacrum

		
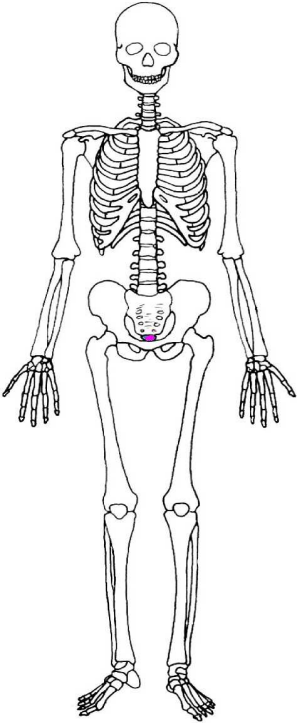

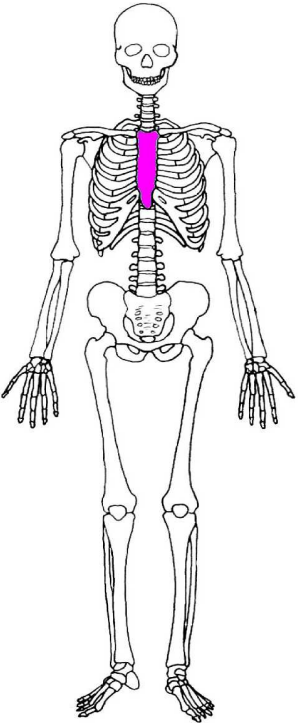

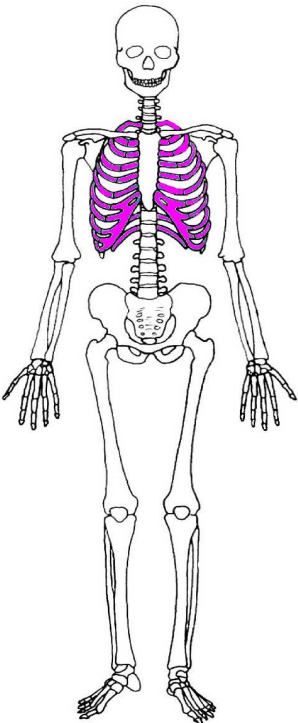

coccyx	sternum	côtes

		
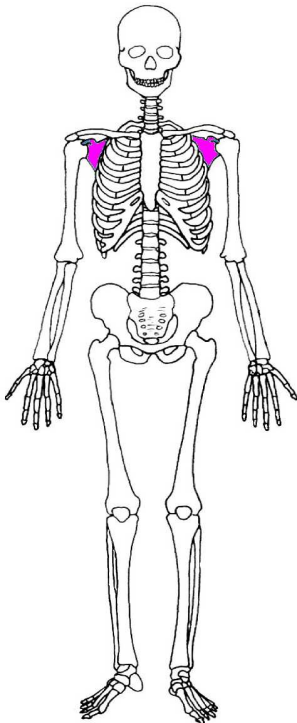

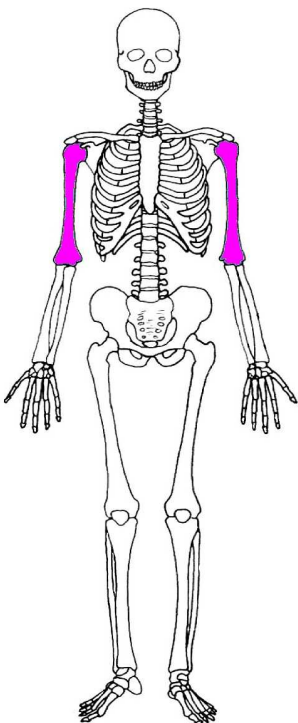

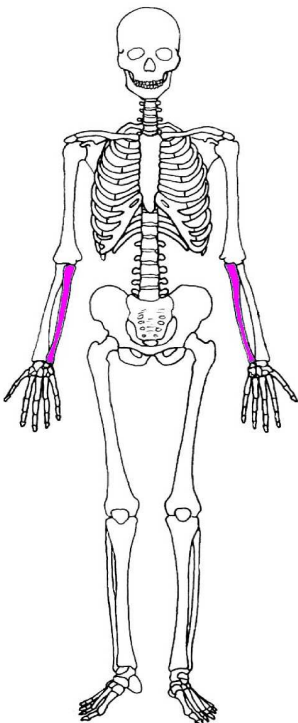

omoplate	humérus	cubitus

		
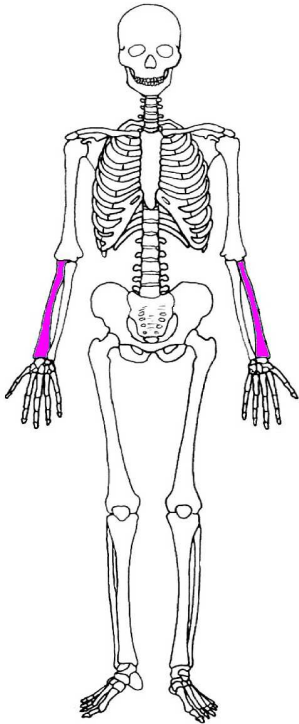

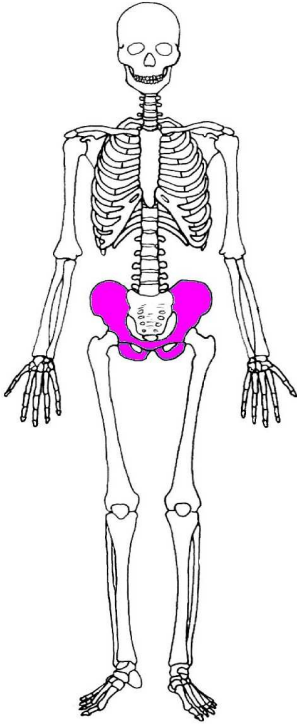

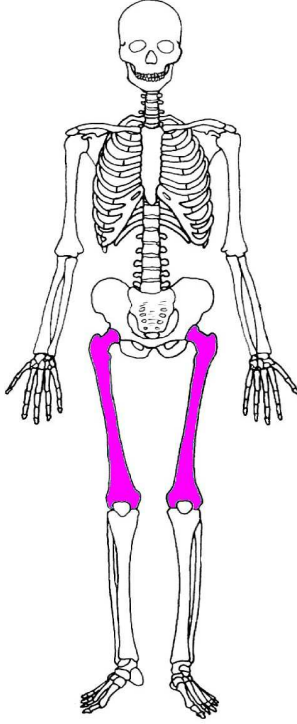

radius	os iliaque	fémur

		
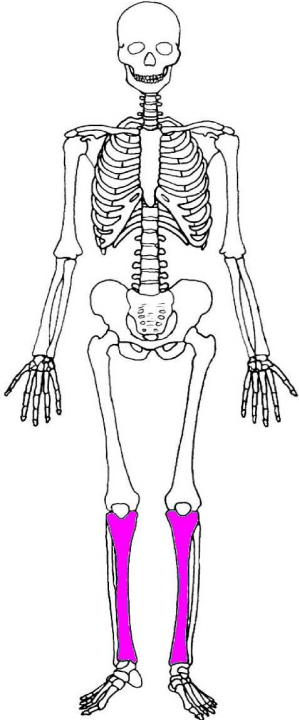

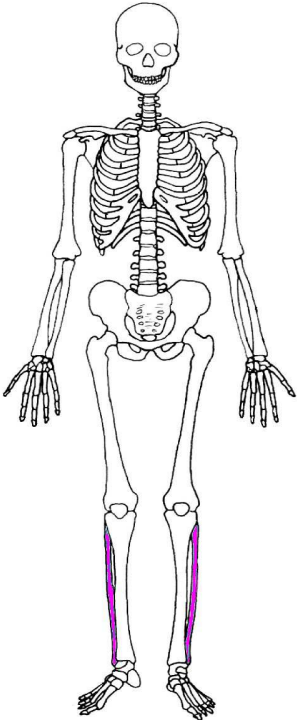

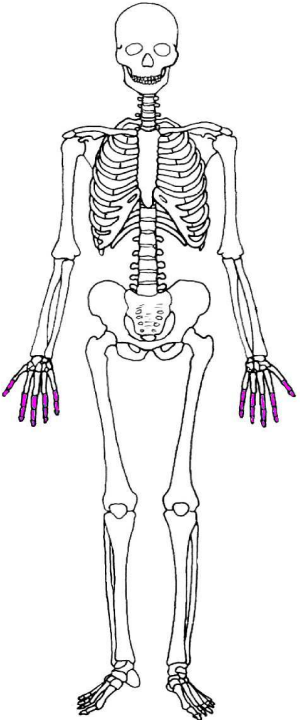

tibia	péroné	phalanges

		
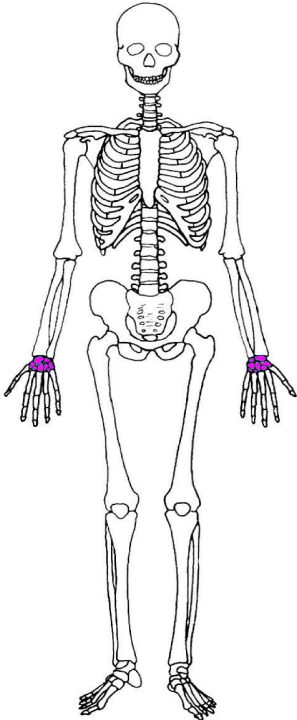

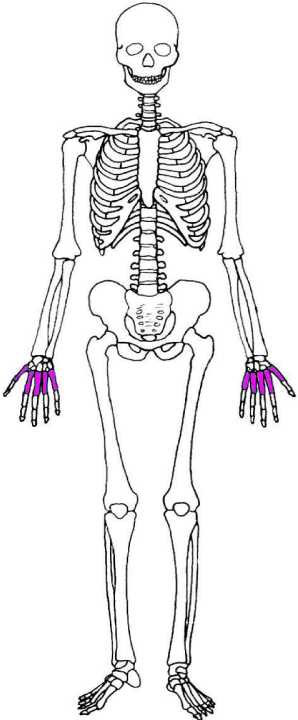

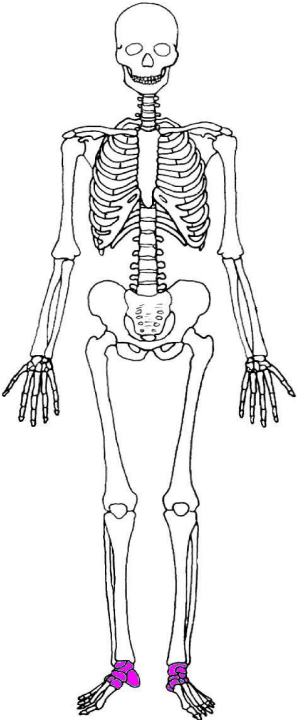

carpe	métacarpe	tarse

		
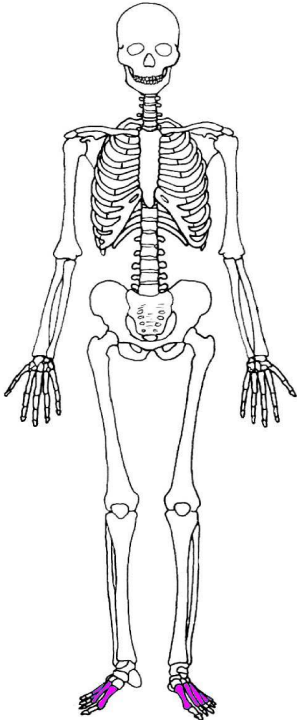

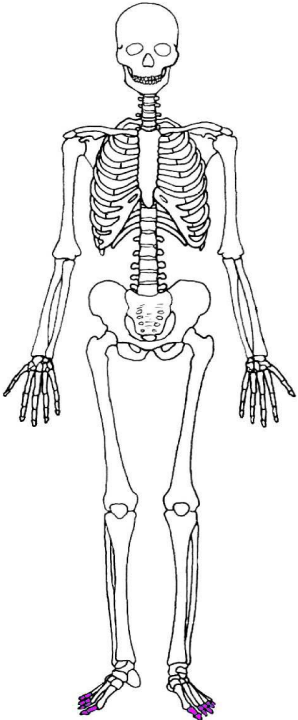

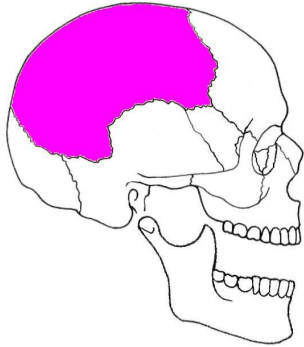

métatarse	phalanges (orteils)	os pariétal



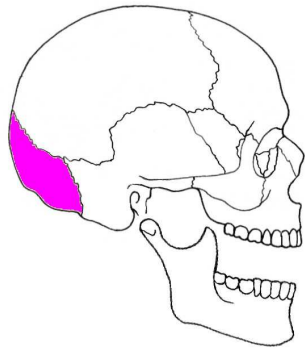

os occipital

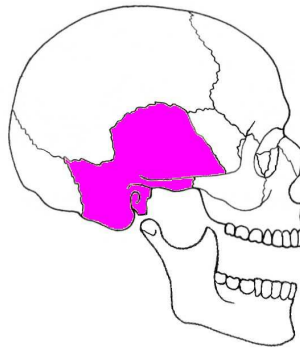

os temporal

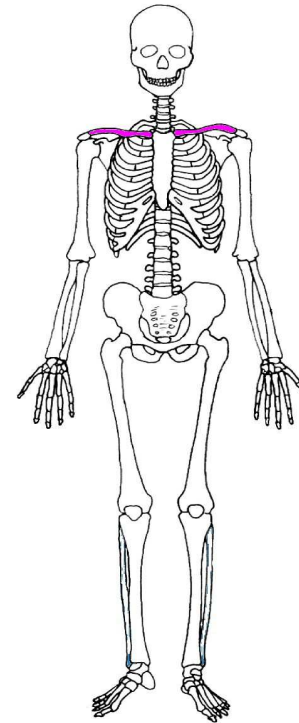

clavicule

		
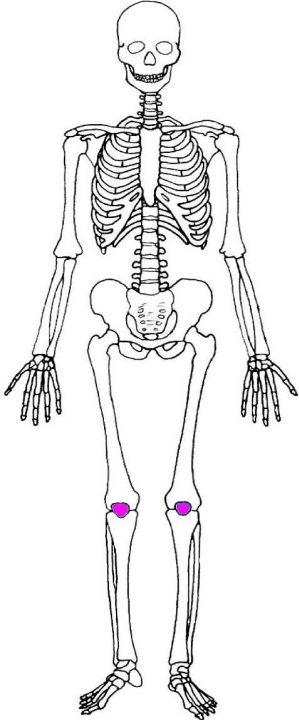

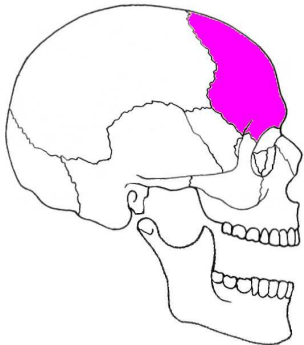

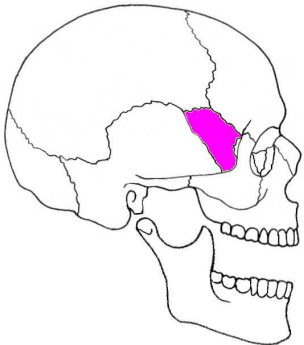

rotule	os frontal	os sphénoïde

		
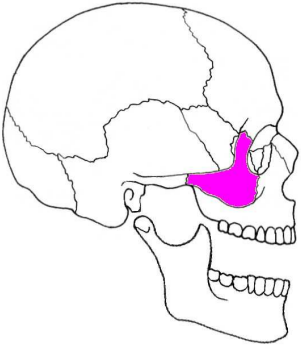

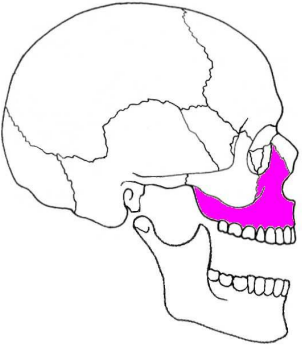

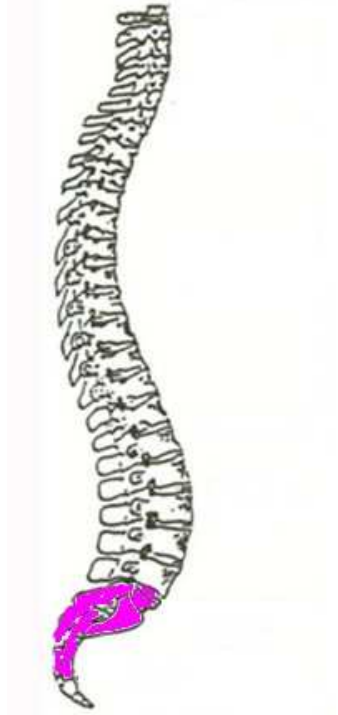

os zygomatique	os maxillaire	vertèbres sacrées (sacrum)

		
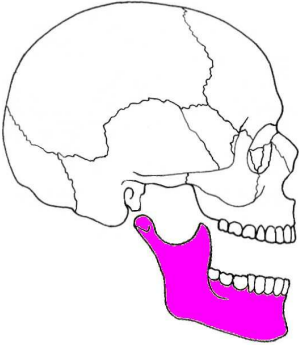

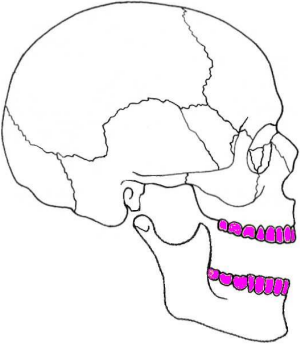

mandibule	dents	vertèbres cervicales



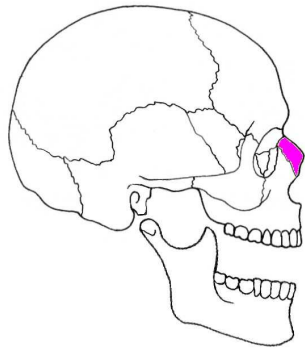

os nasal

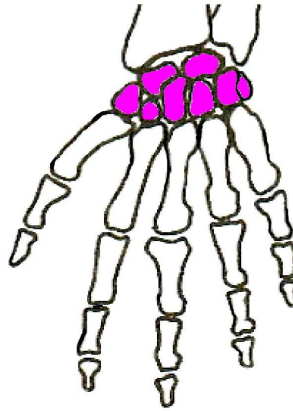

carpe

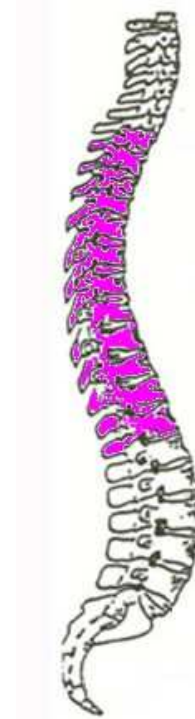

vertèbres dorsales

		
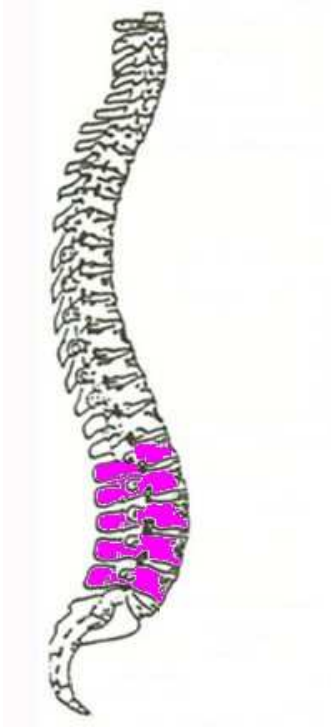

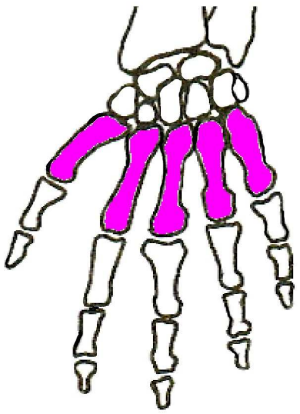

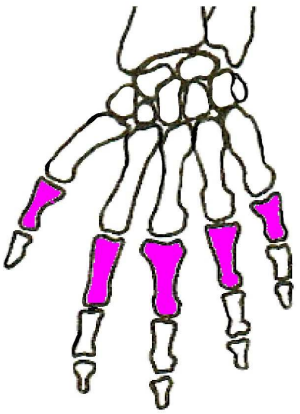

vertèbres lombaires	métacarpe	phalanges

		
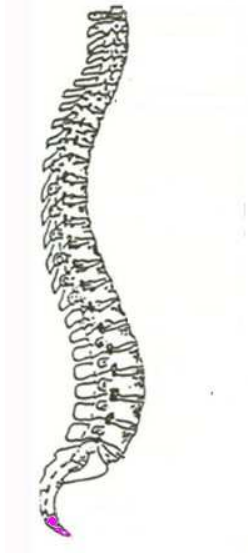

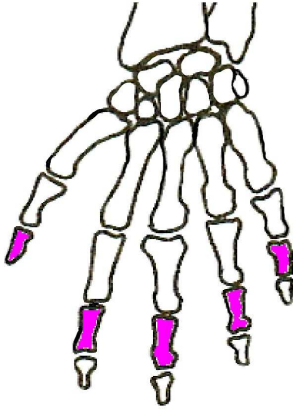

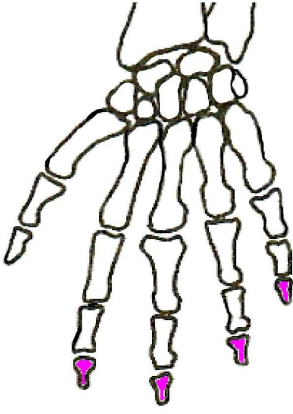

vertèbres coccygiennes (coccyx)	phalanges	phalangettes

		
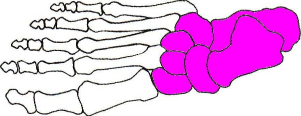

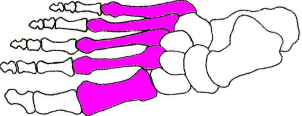

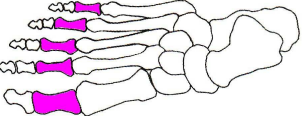

tarse	métatarse	premières phalanges

		
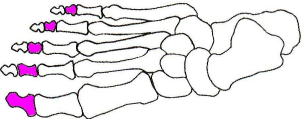

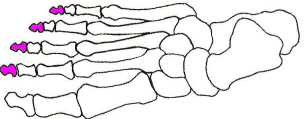

deuxièmes phalanges	troisièmes phalanges	