

Appartient à :

---

Mon livret du squelette

Date :

---



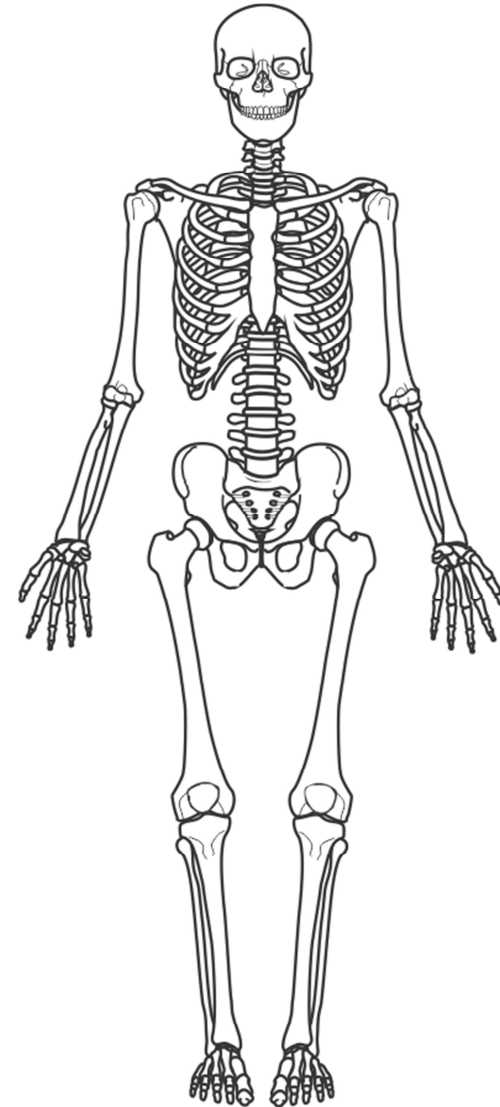

<http://montessorietcie.eklablog.com/>



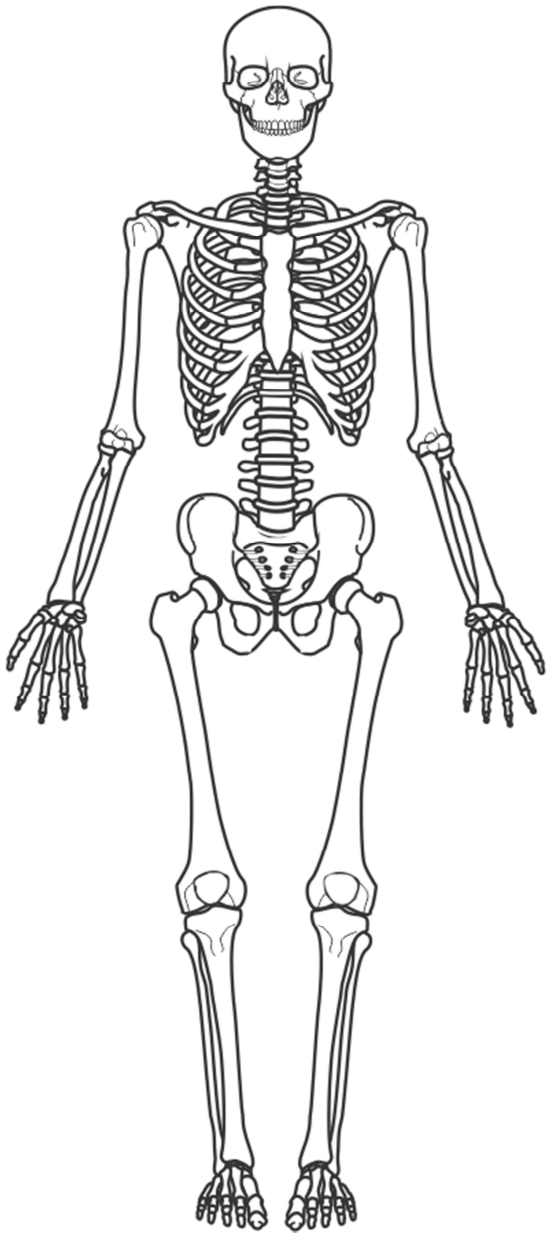

*fibula*



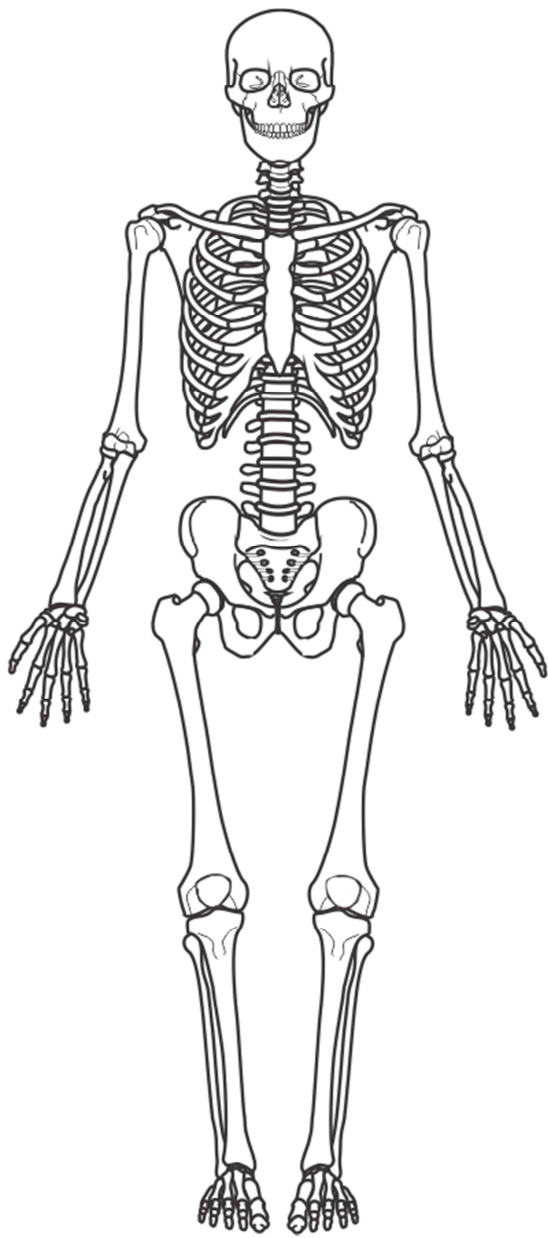

tibia



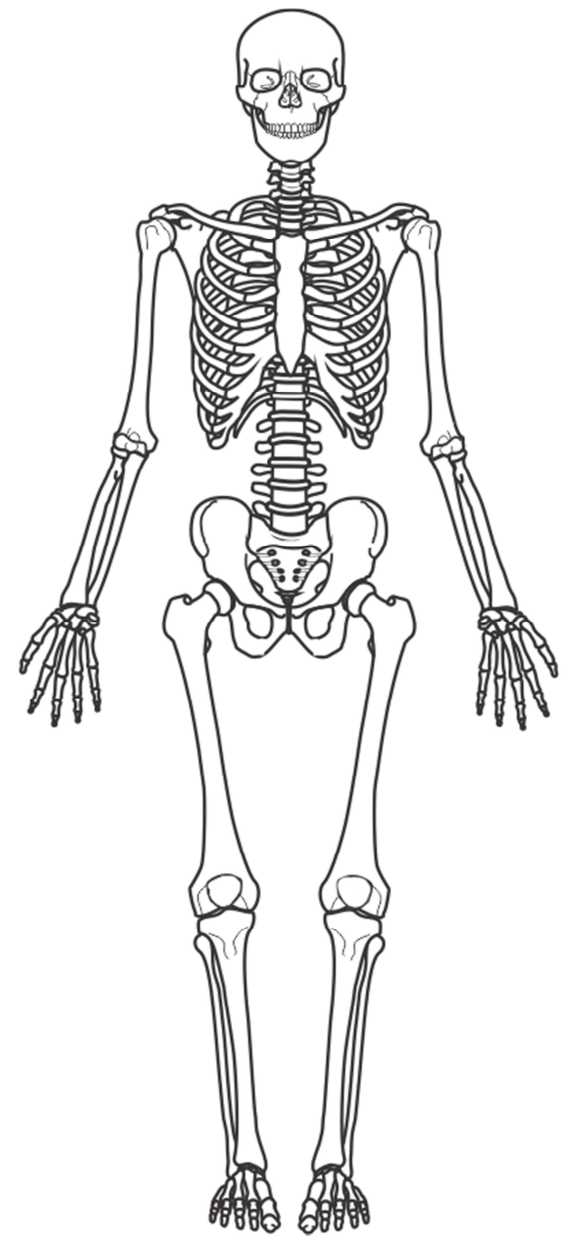

squelette



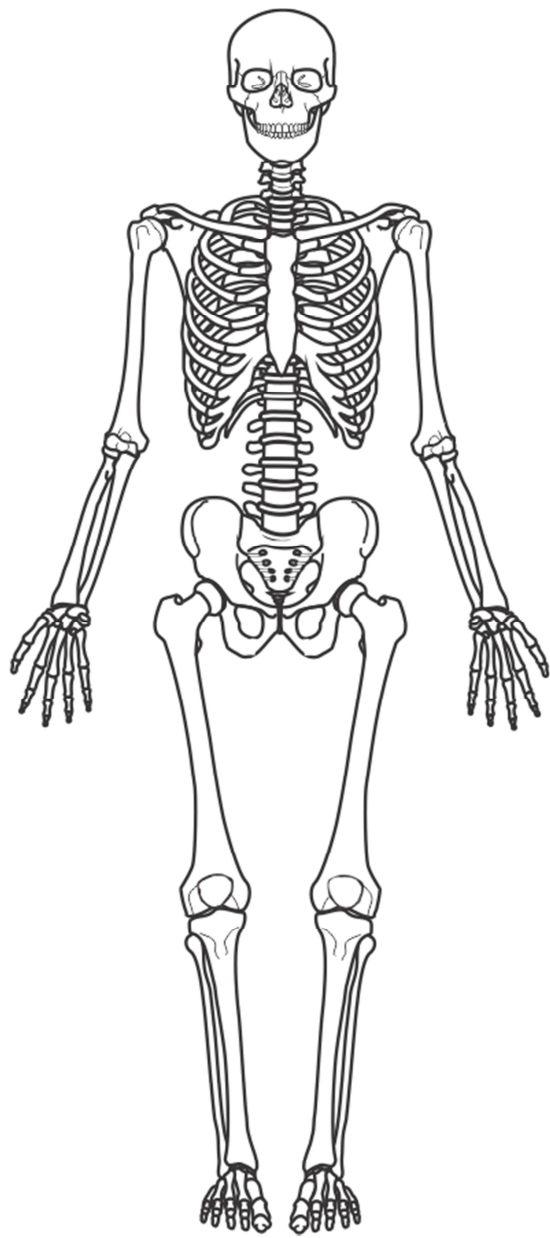

squelette appendiculaire



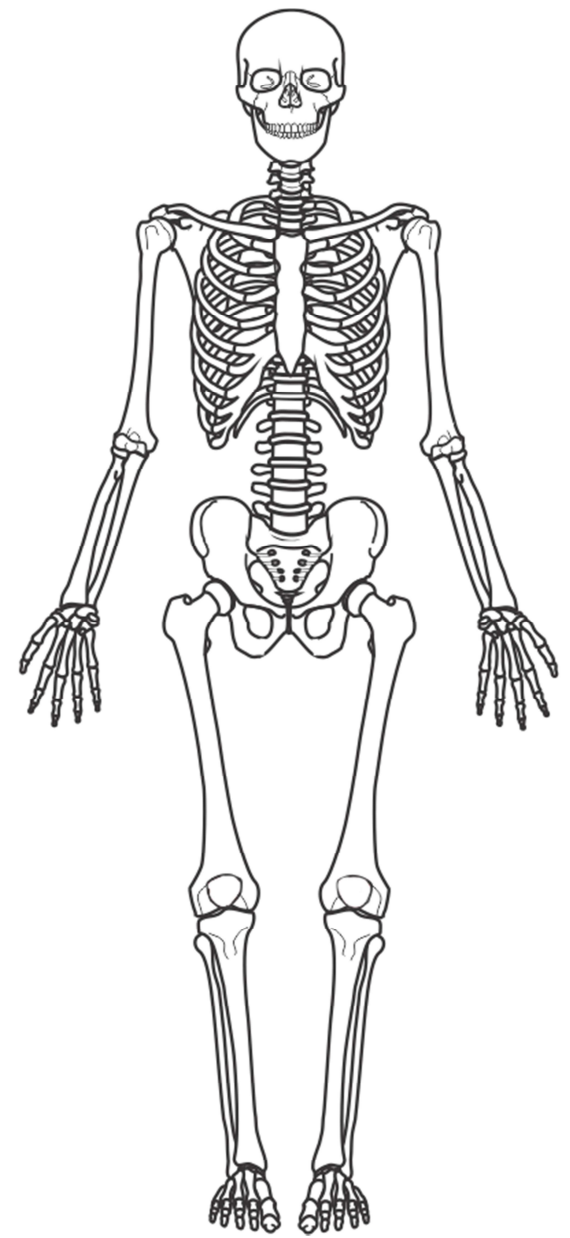

patella



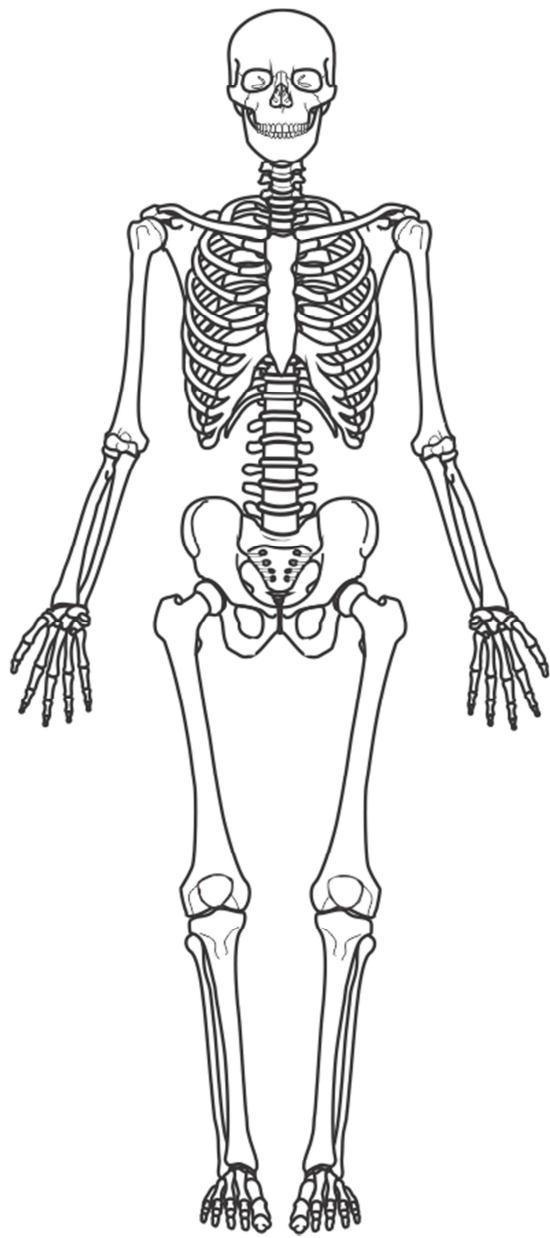

fémur



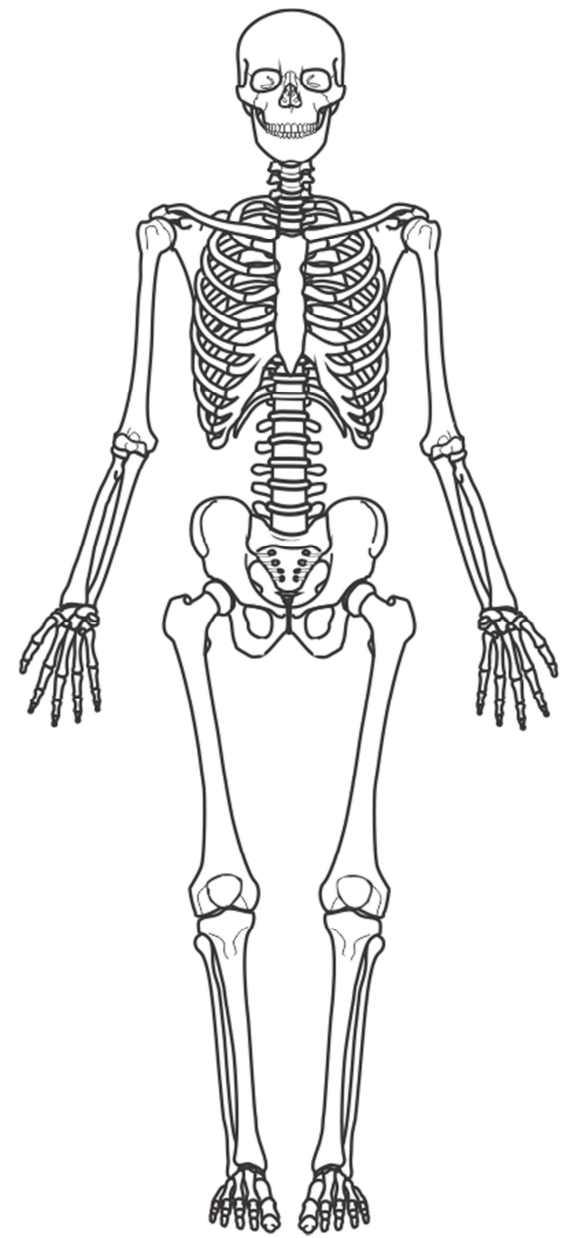

squelette axial



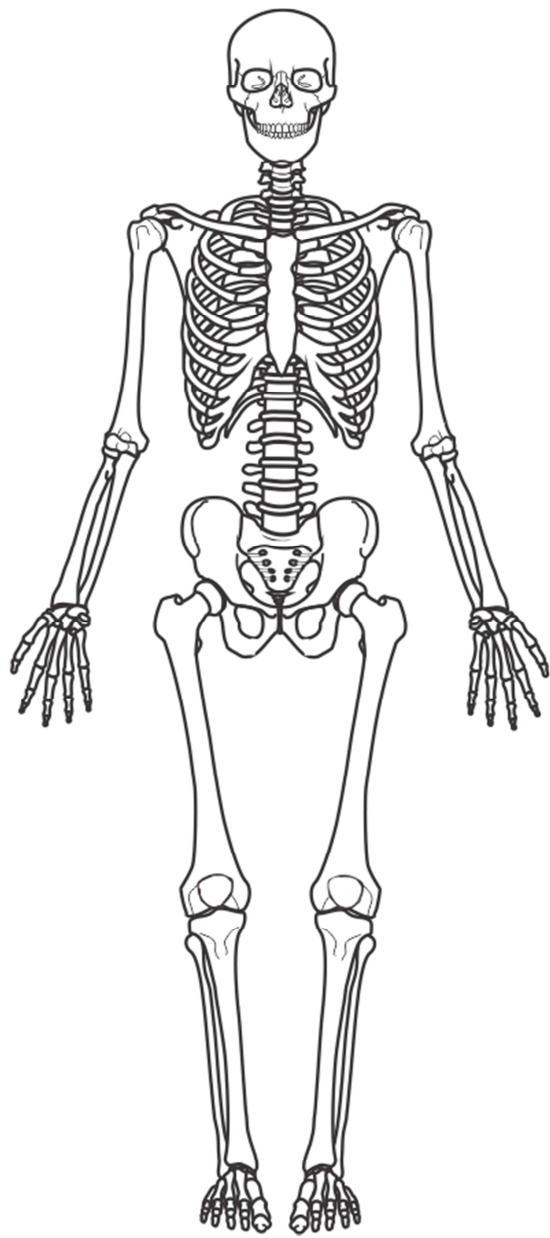

crâne



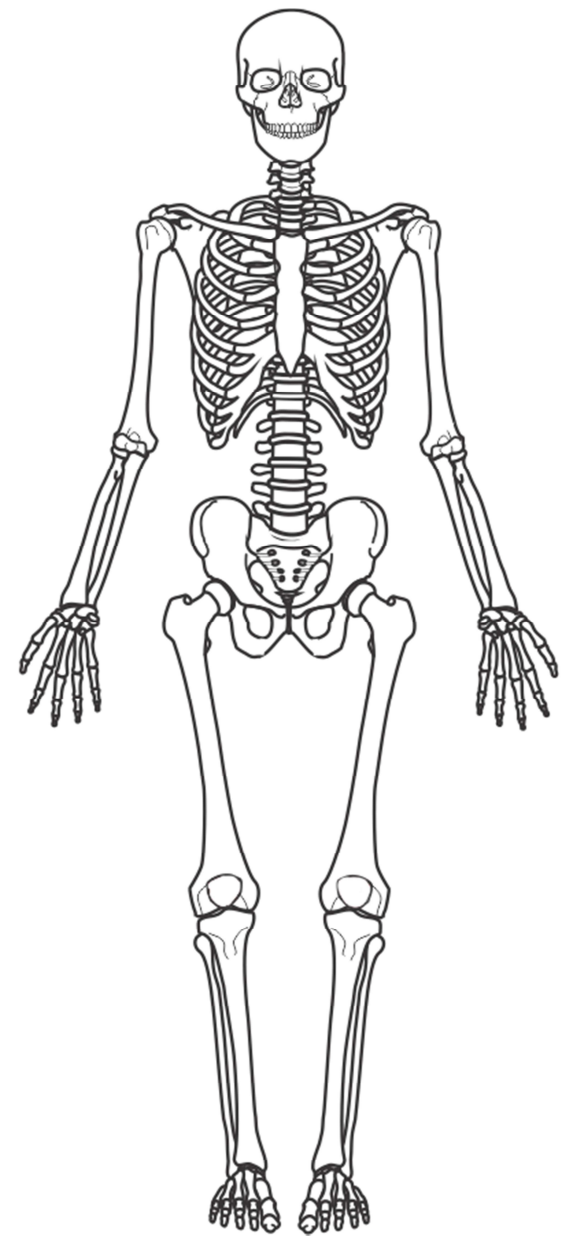

os iliaque



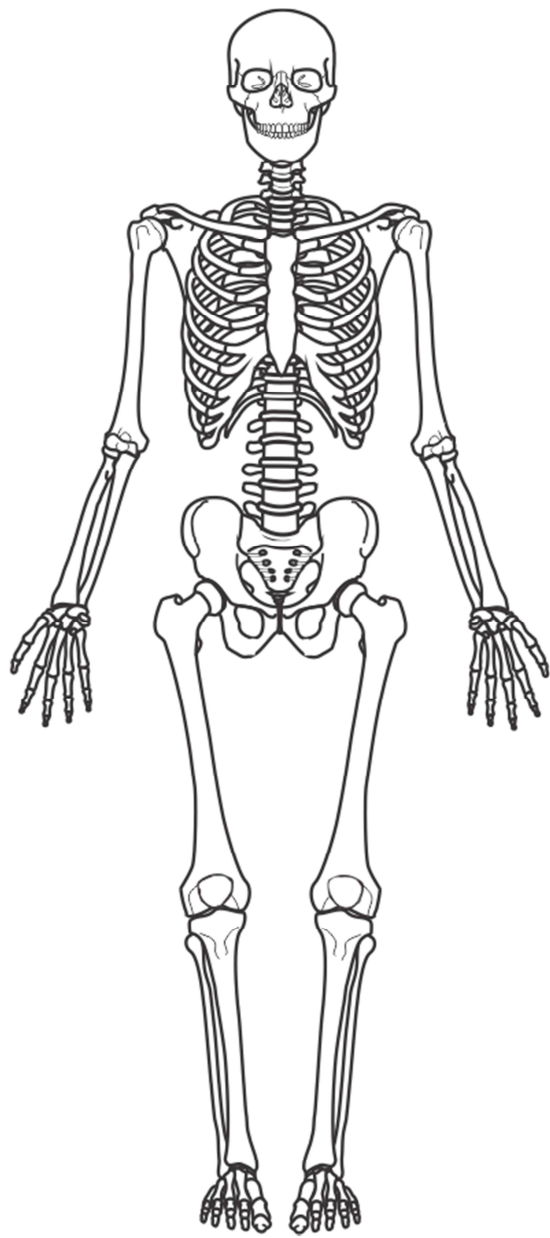

ulna



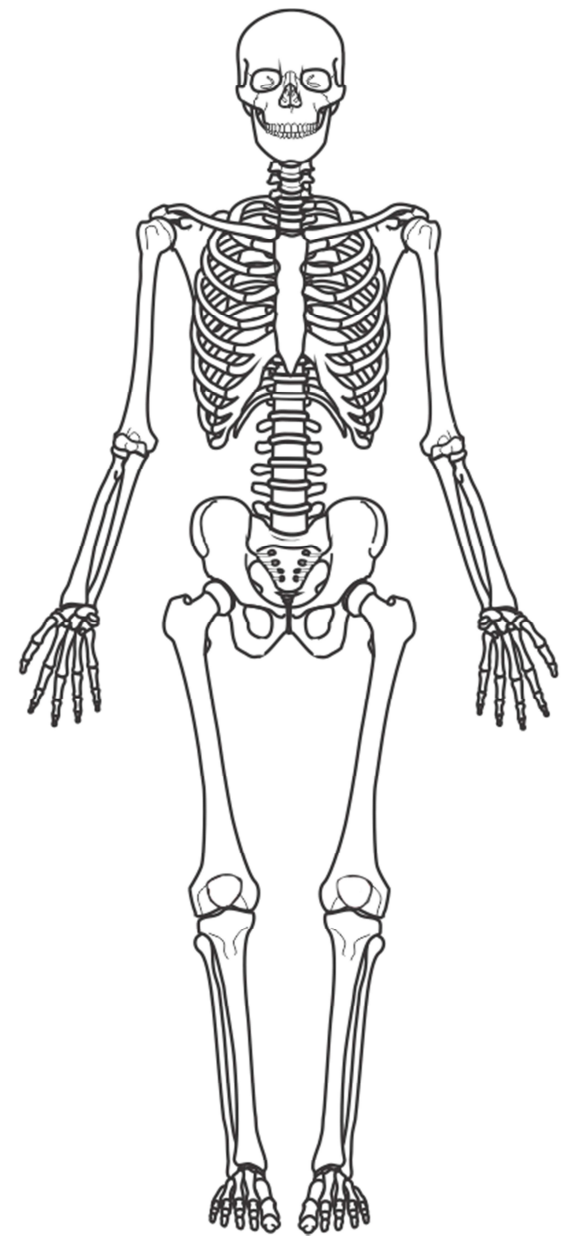

colonne vertébrale

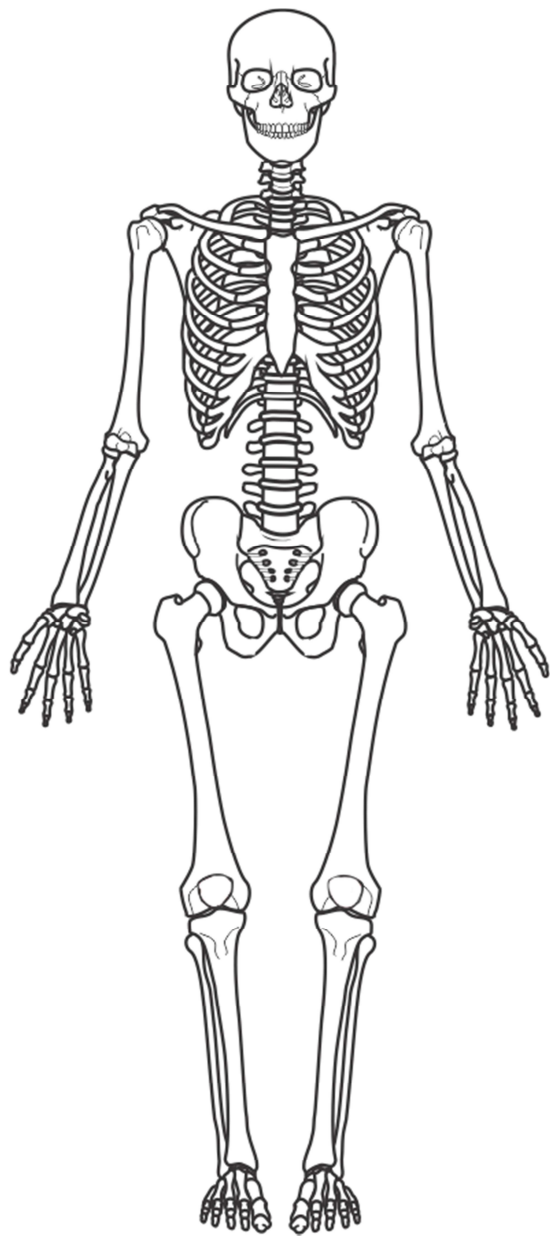

côtes

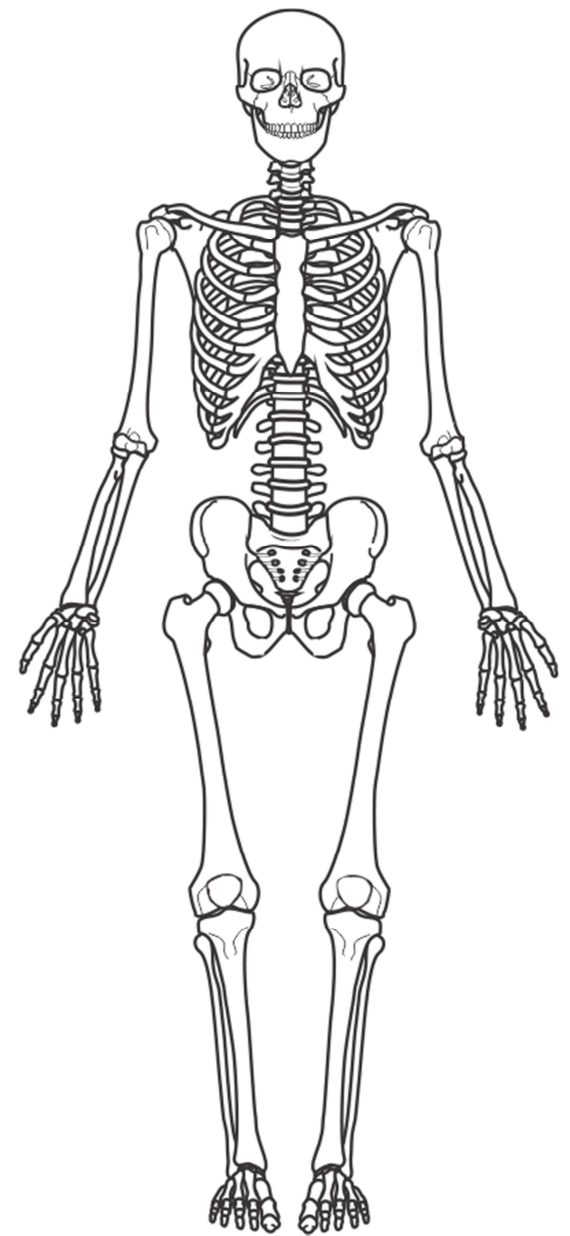

scapula

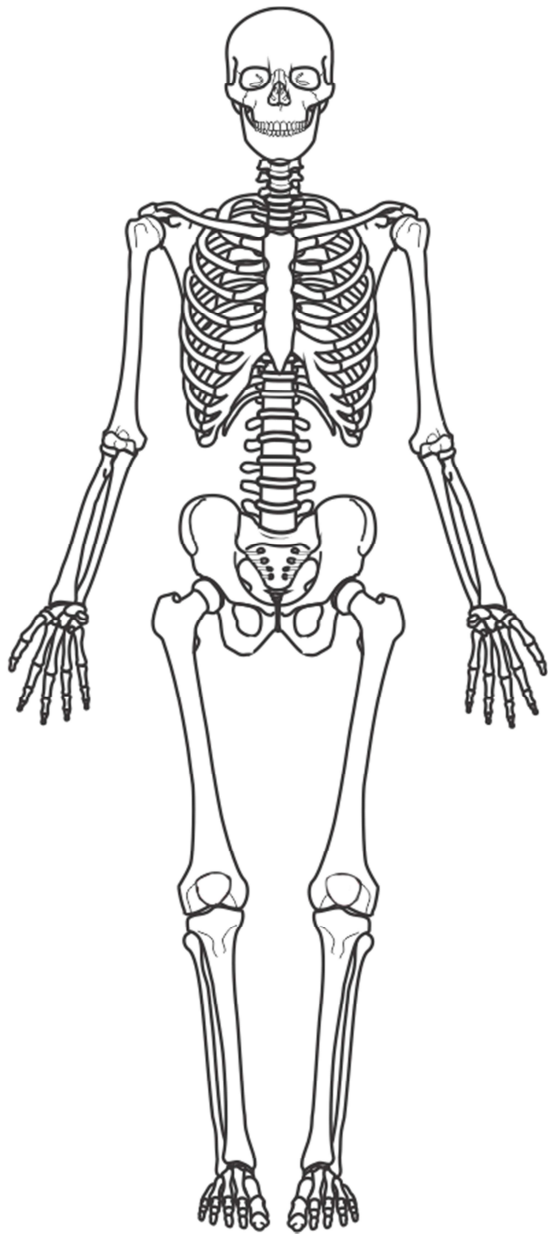

*radius*



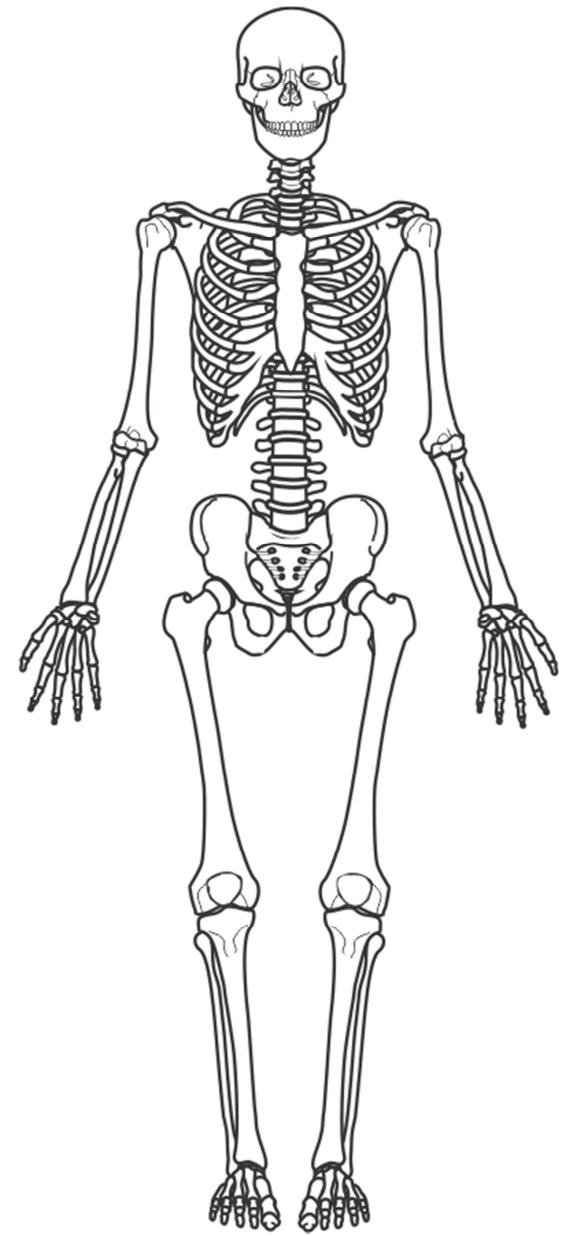

*sternum*



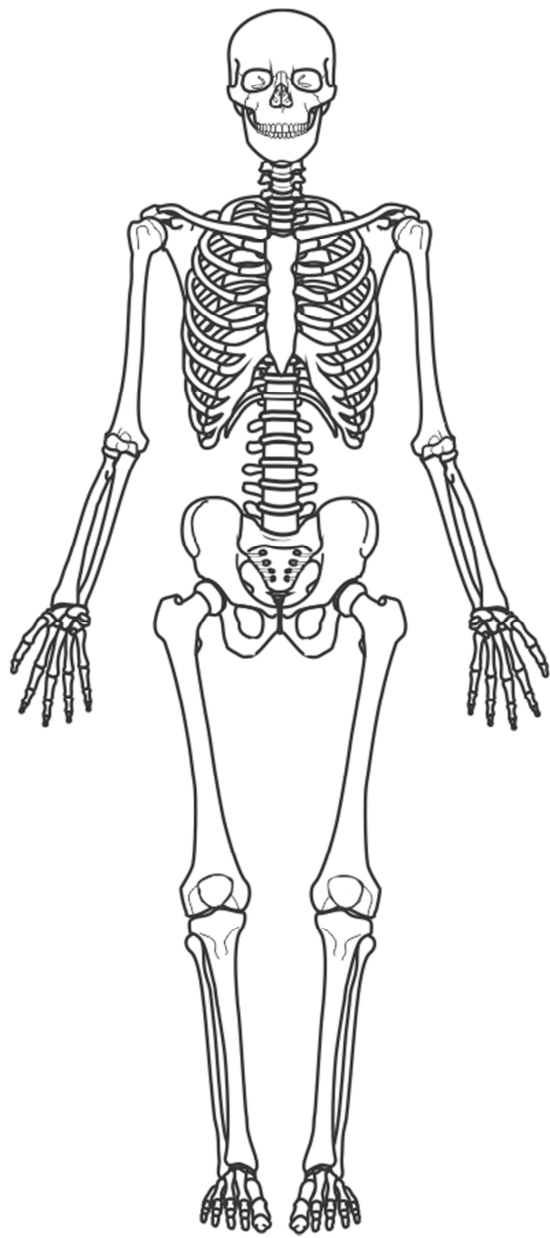

clavicule



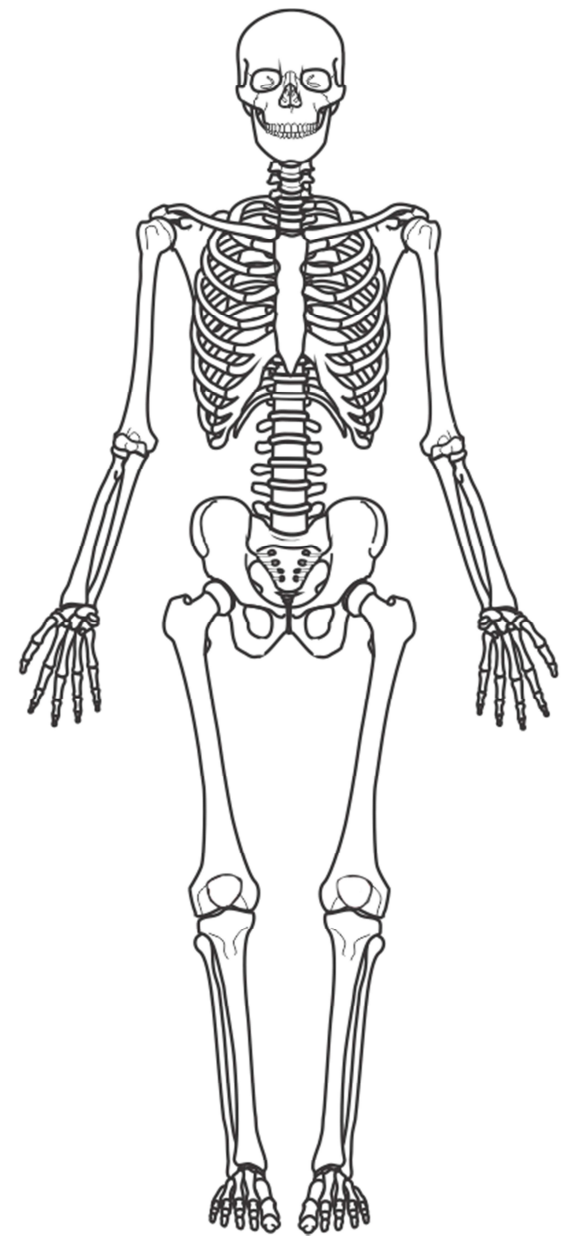

humérus