

Appartient à :

---

Date :

---

<http://montessorietcie.eklablog.com/>

Mon livret du squelette

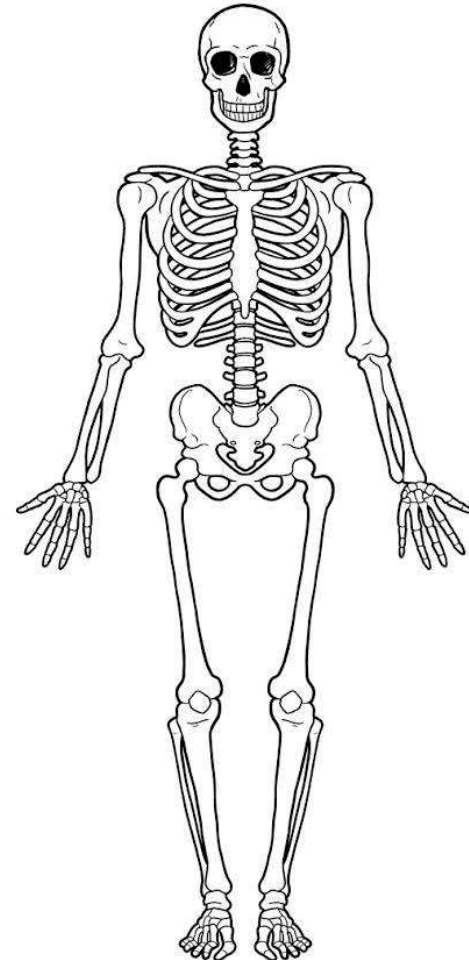

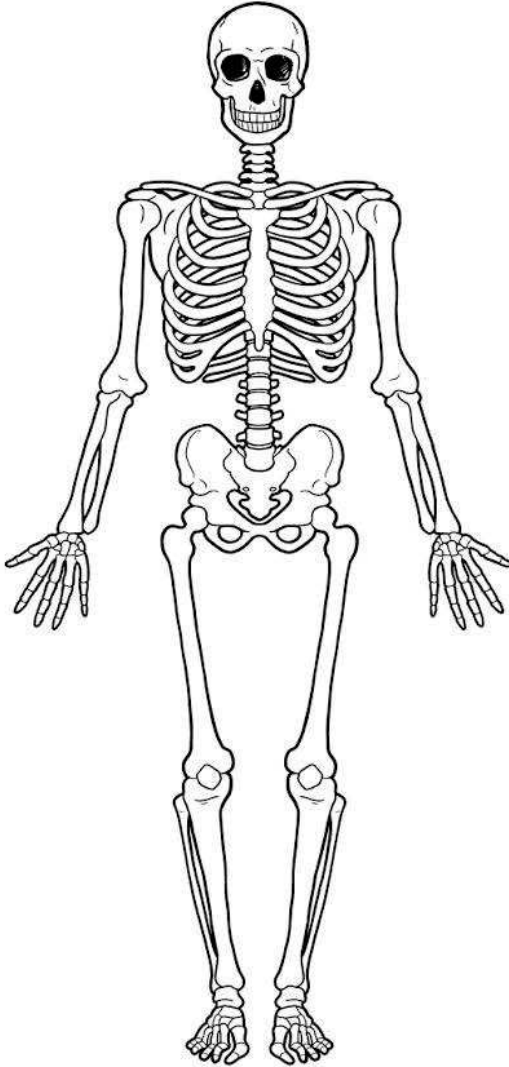

*fibula*



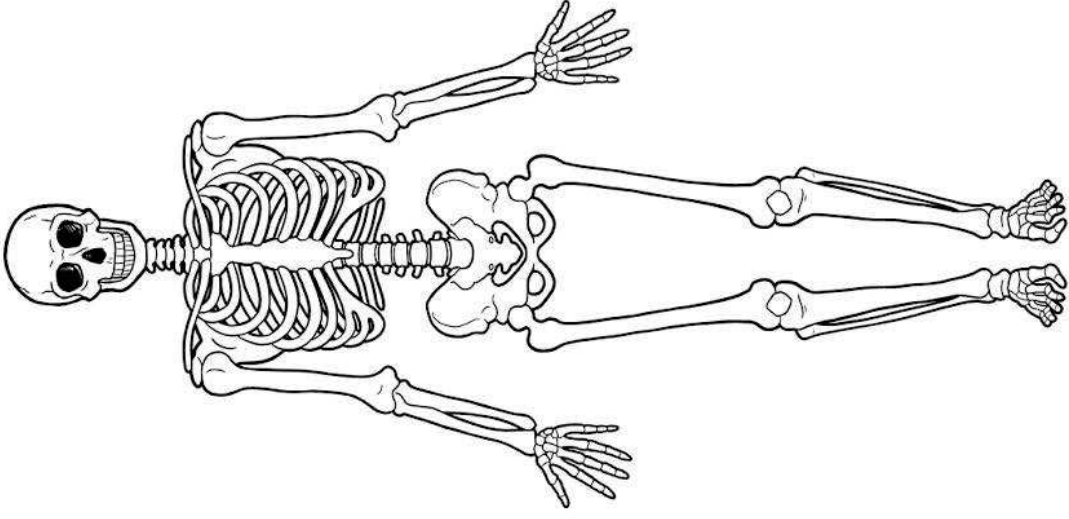

*squelette*



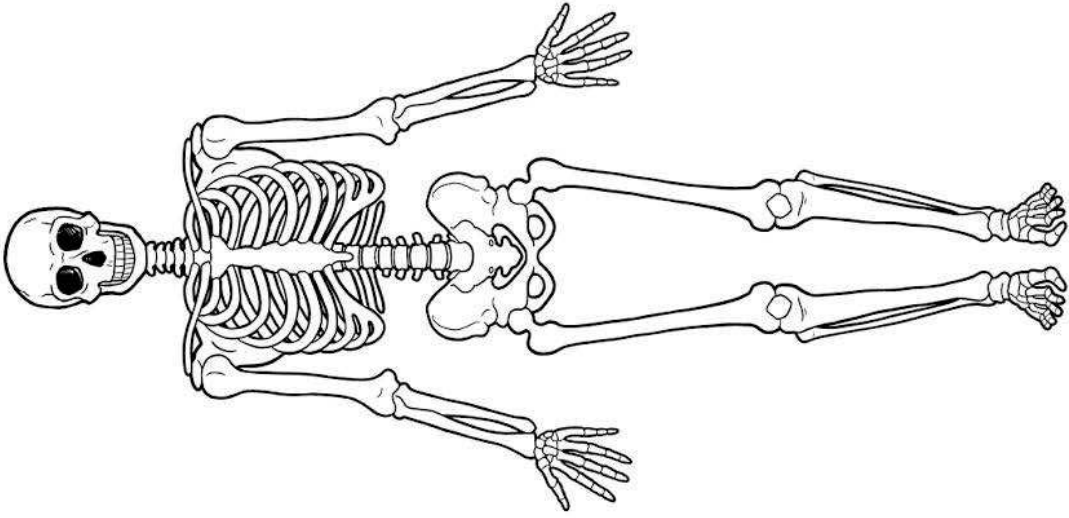

*tibia*



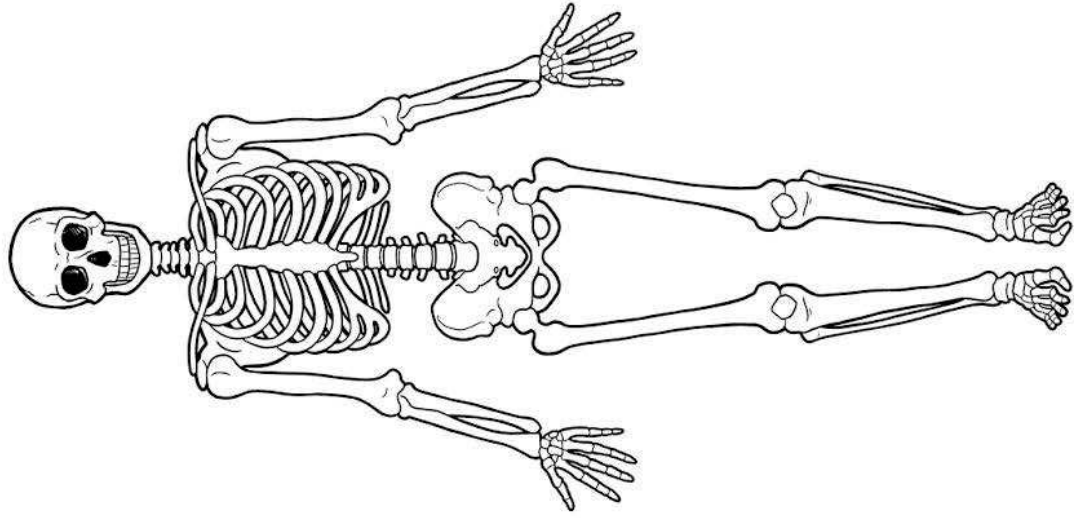

squelette appendiculaire



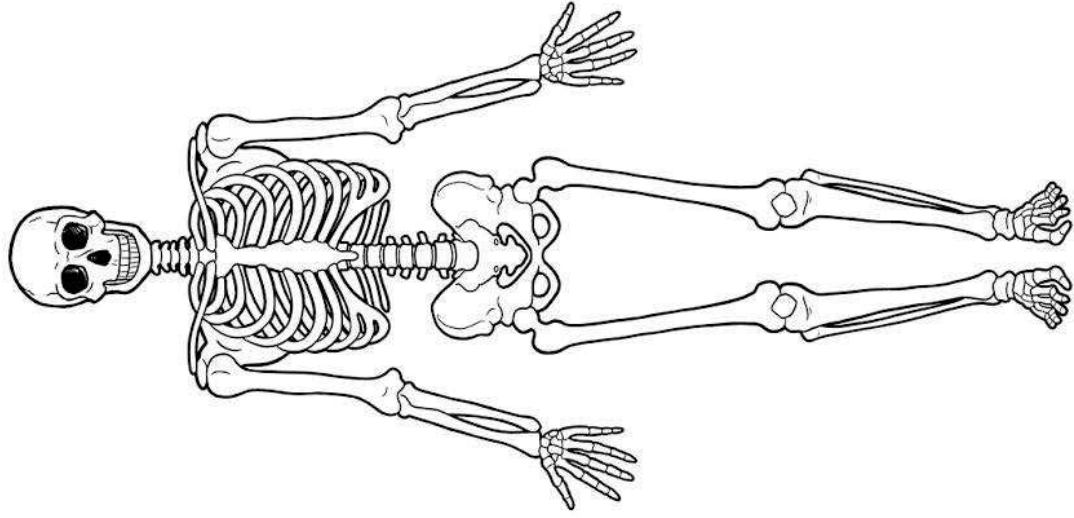

patella



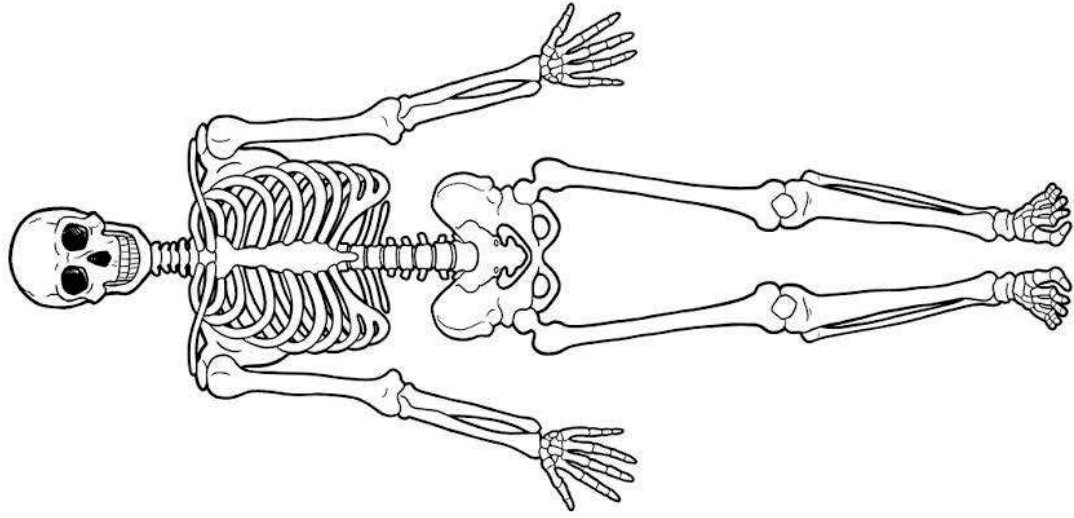

*kémur*

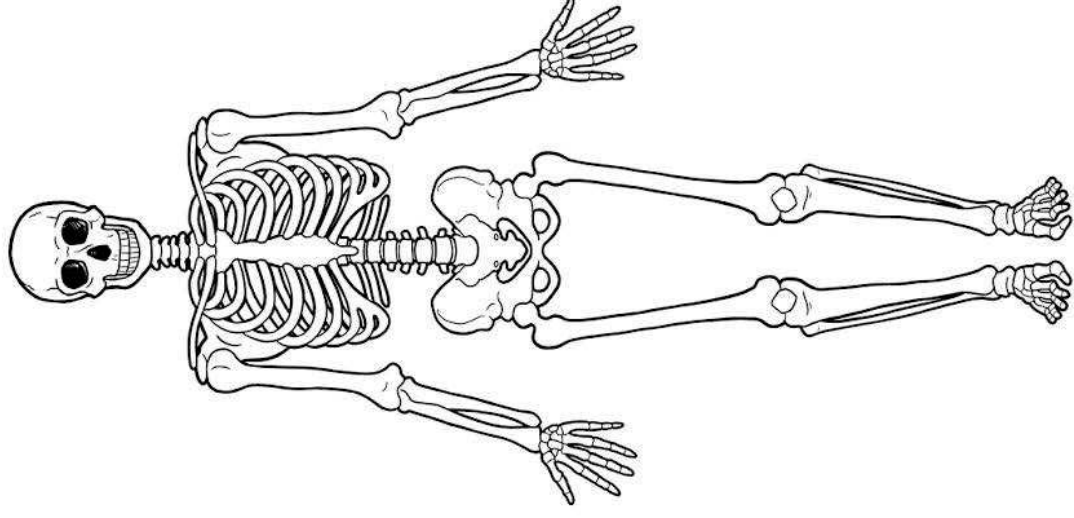

*squelette assial*

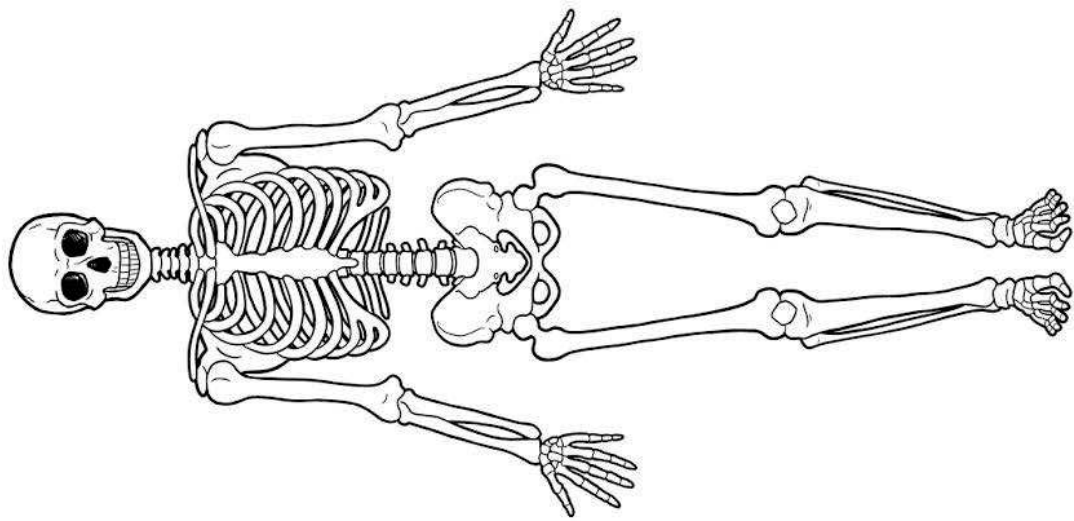

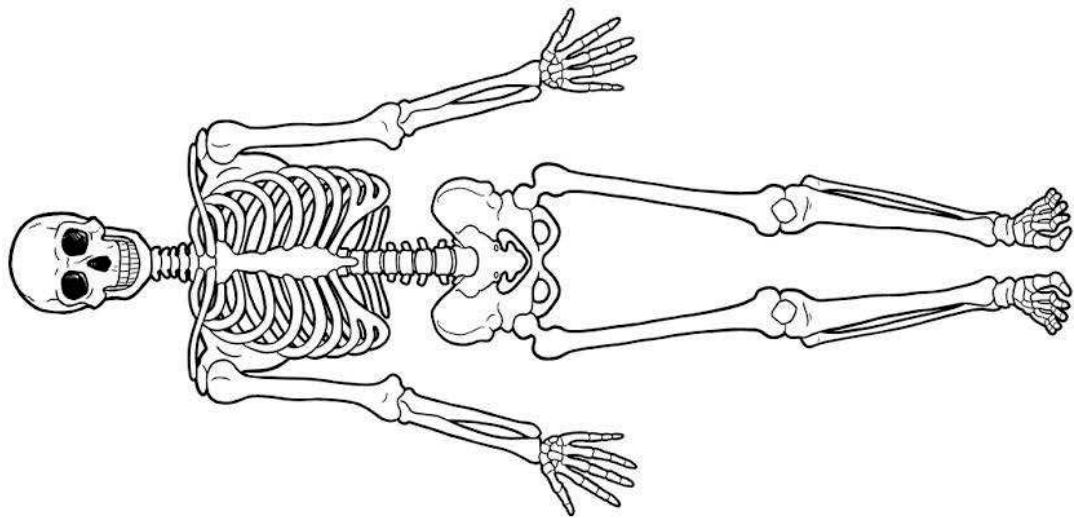

*os ilíaque*

*crânio*



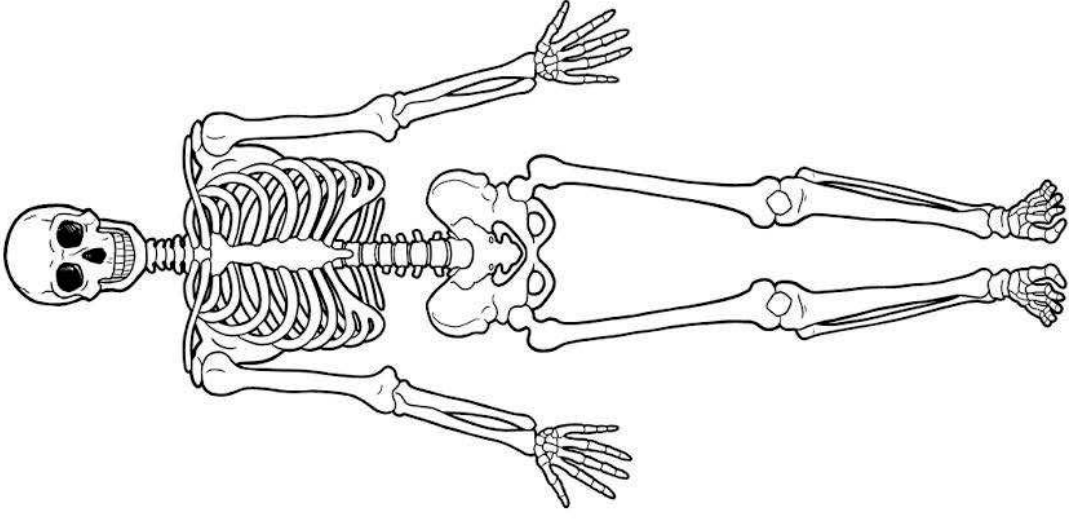

*colonne vertébrale*



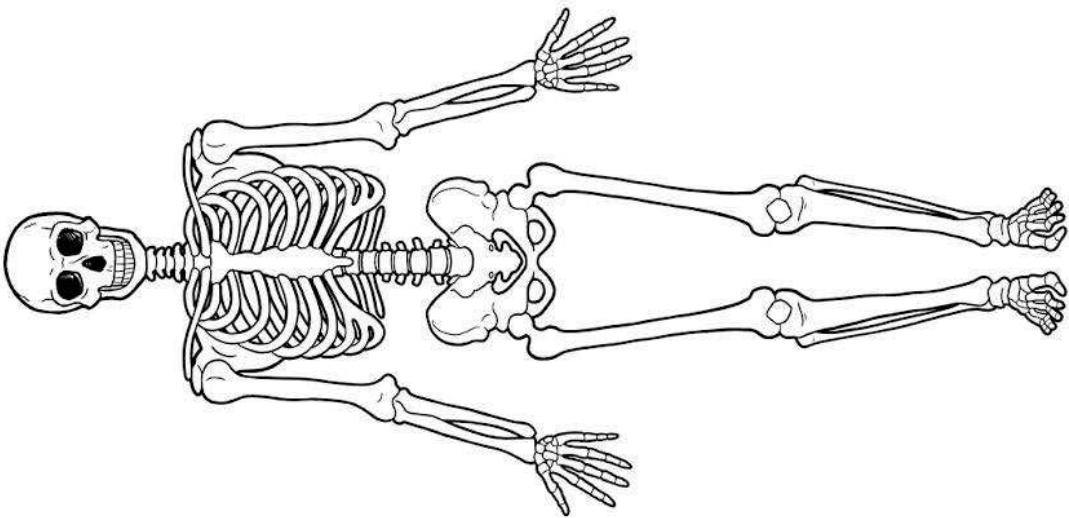

*radius*

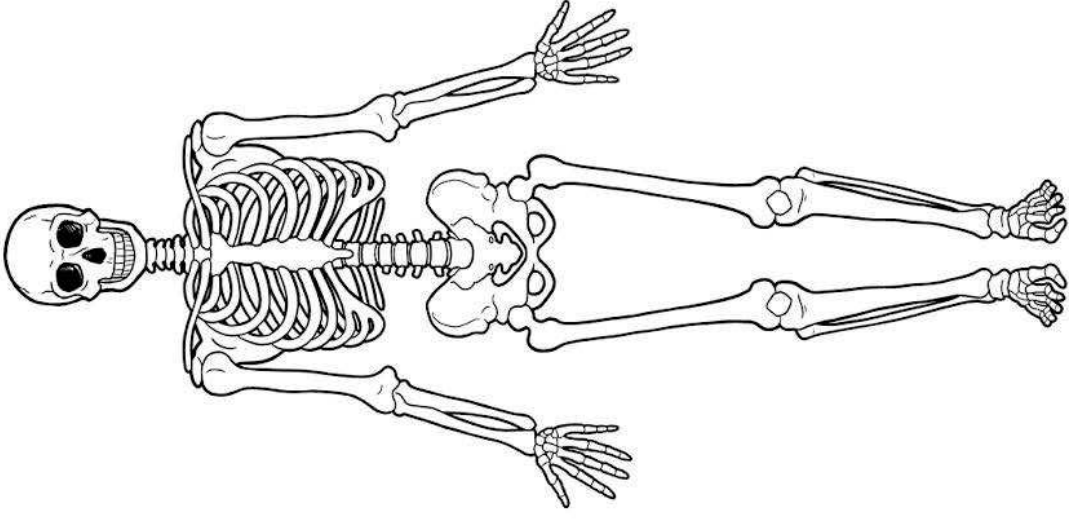

ulna

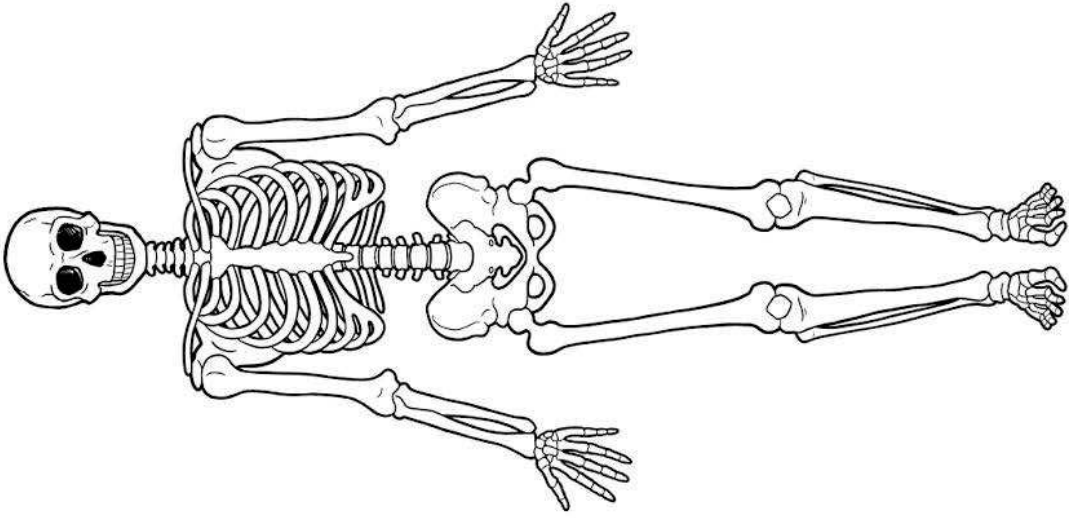

côtes

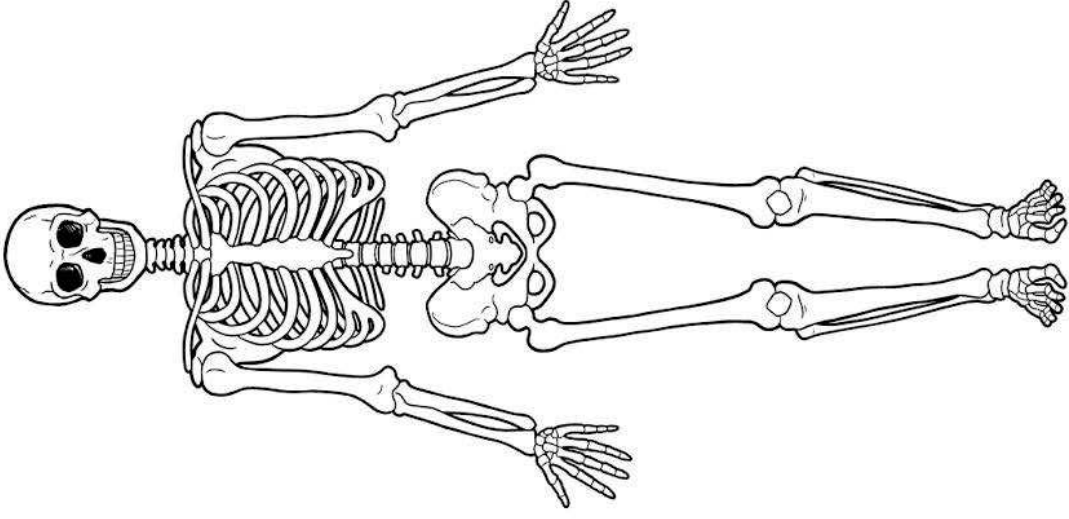

sternum



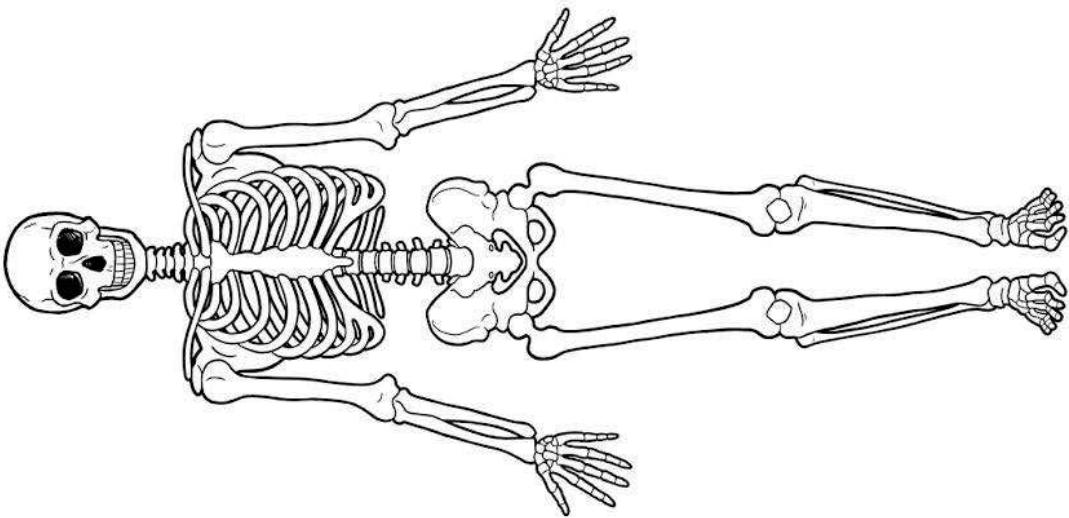

humerus



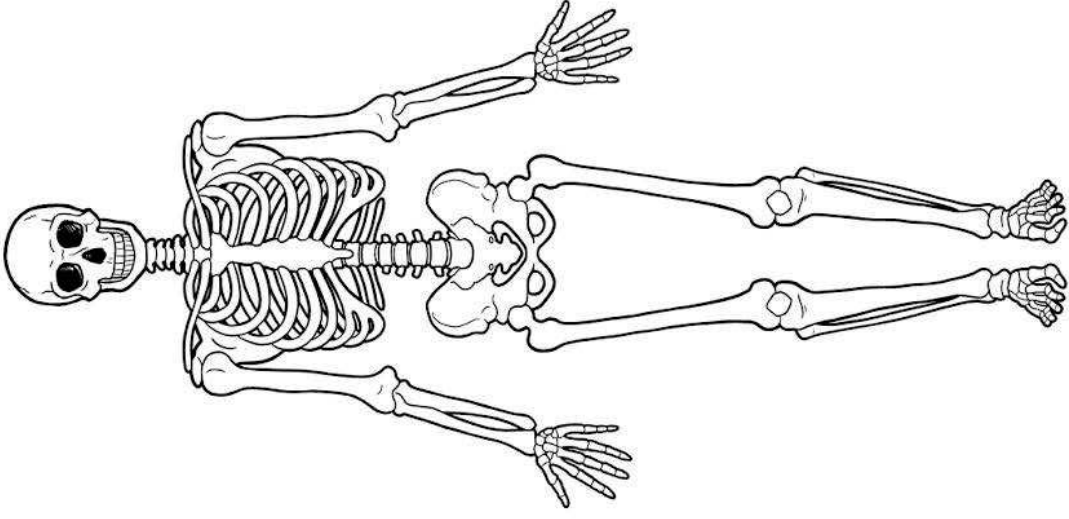

*scapula*



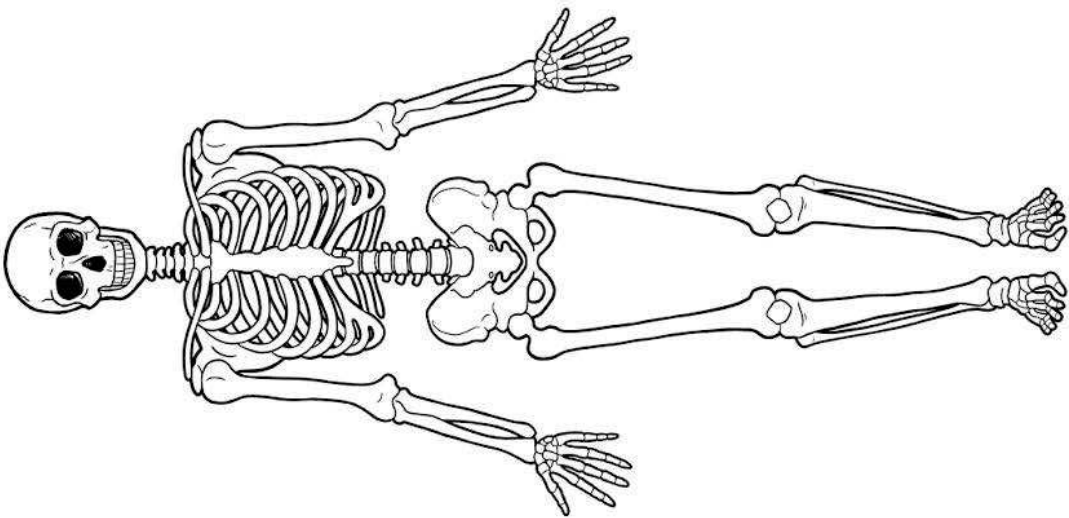

*clavicule*