

Appartient à :

Mon livret du squelette

---

Date :

---



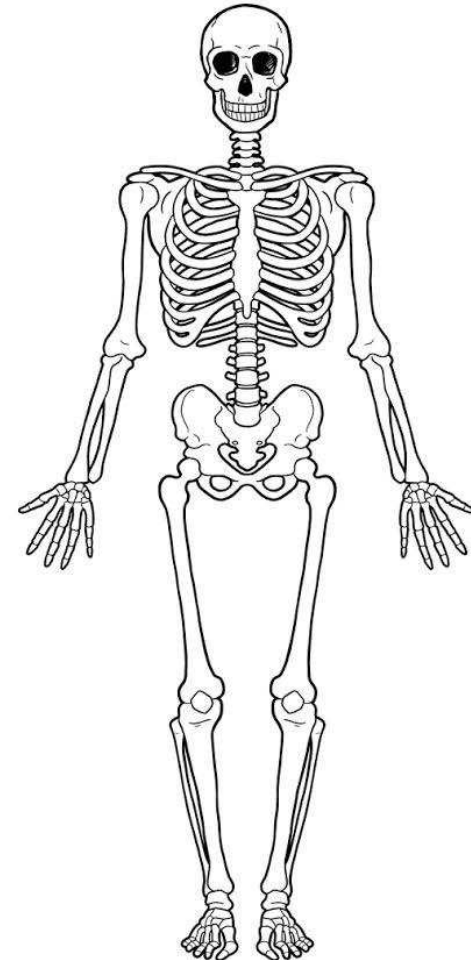

<http://montessorietcie.eklablog.com/>



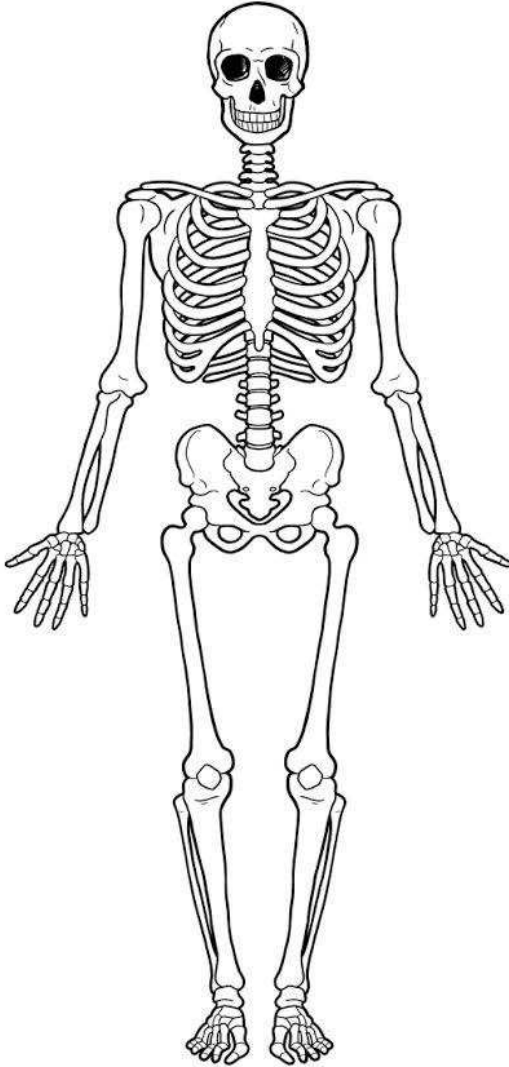

fibula



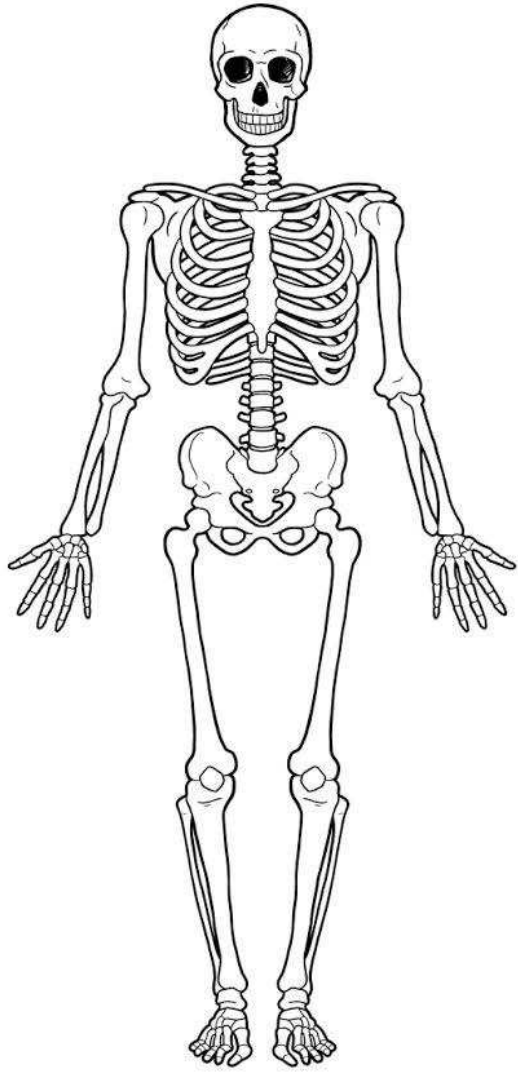

tibia



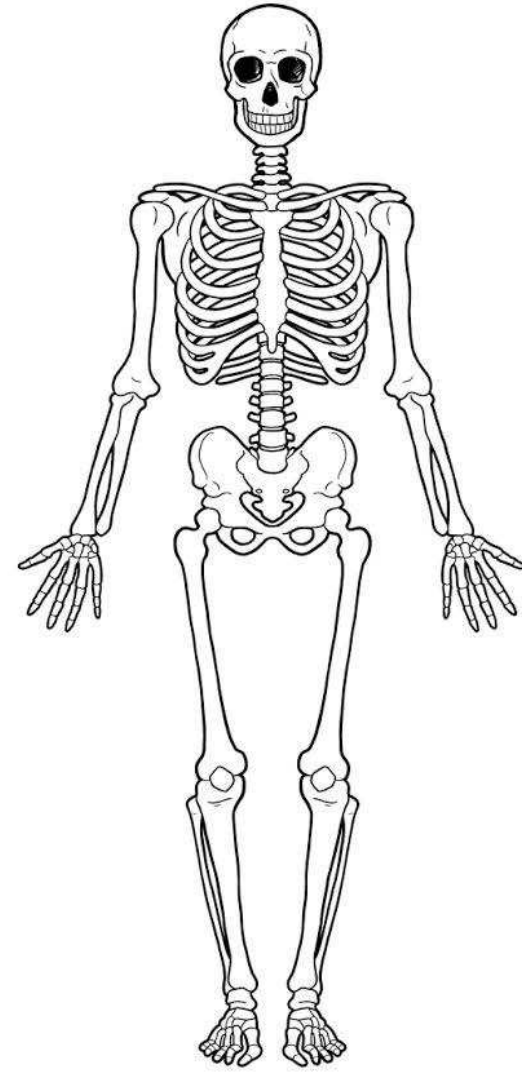

squelette



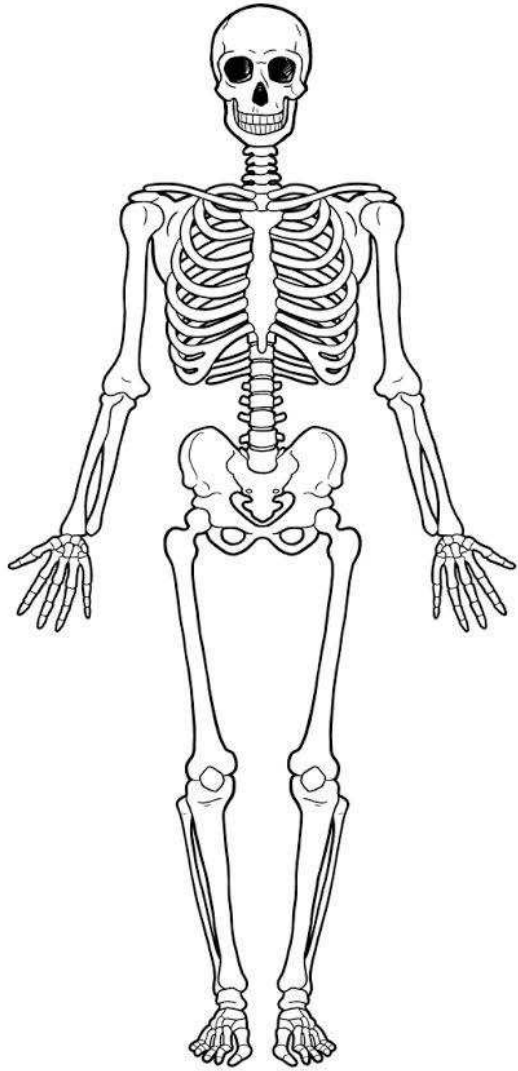

squelette appendiculaire



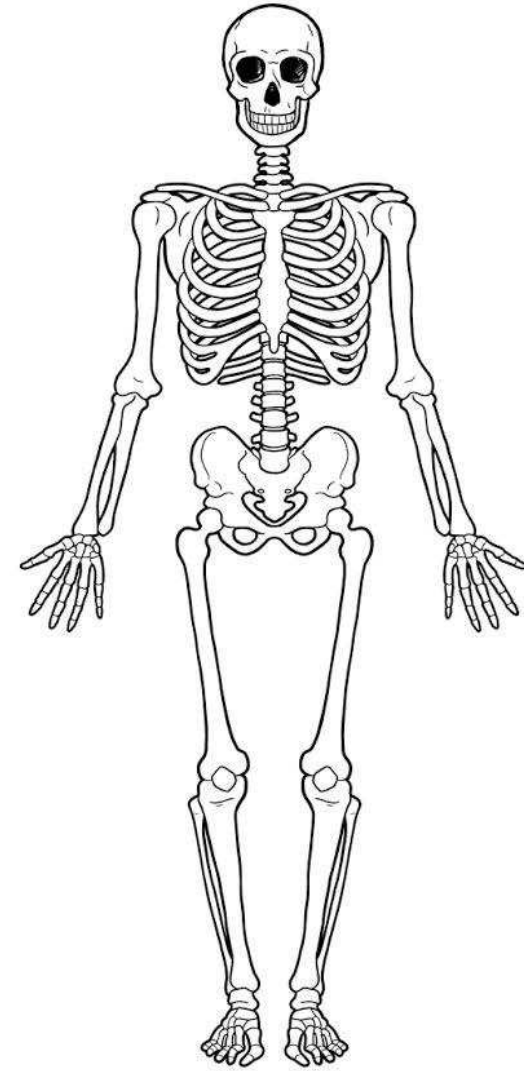

patella



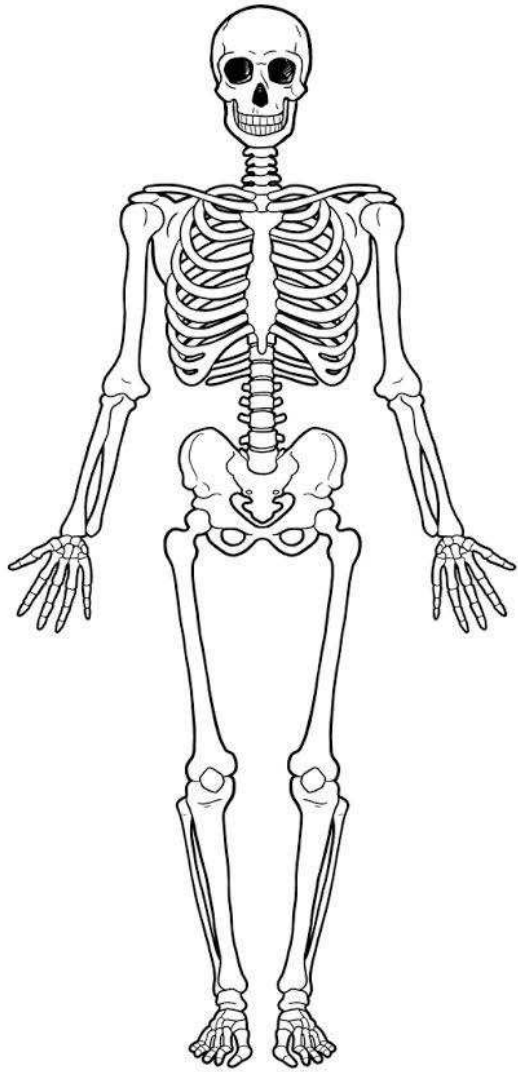

fémur



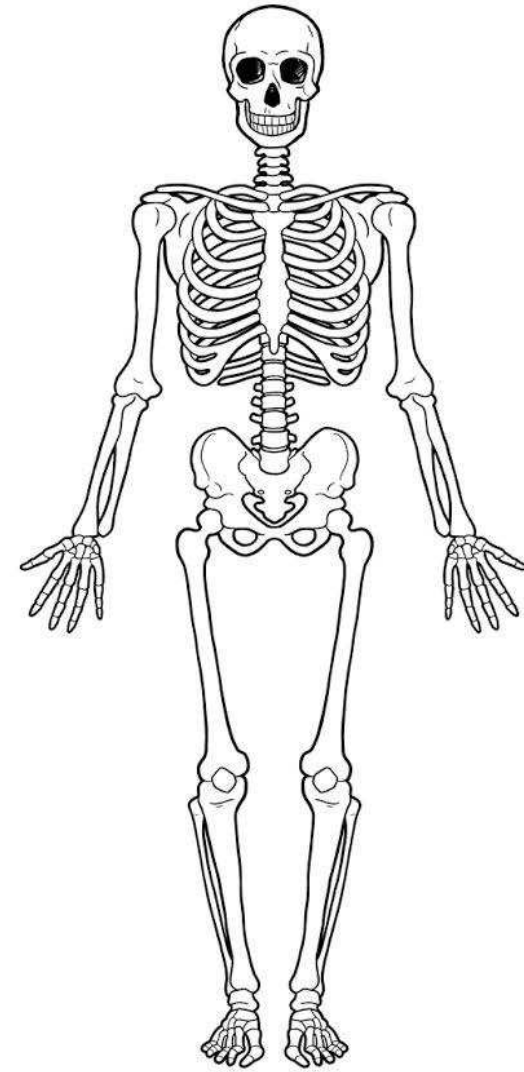

squelette axial



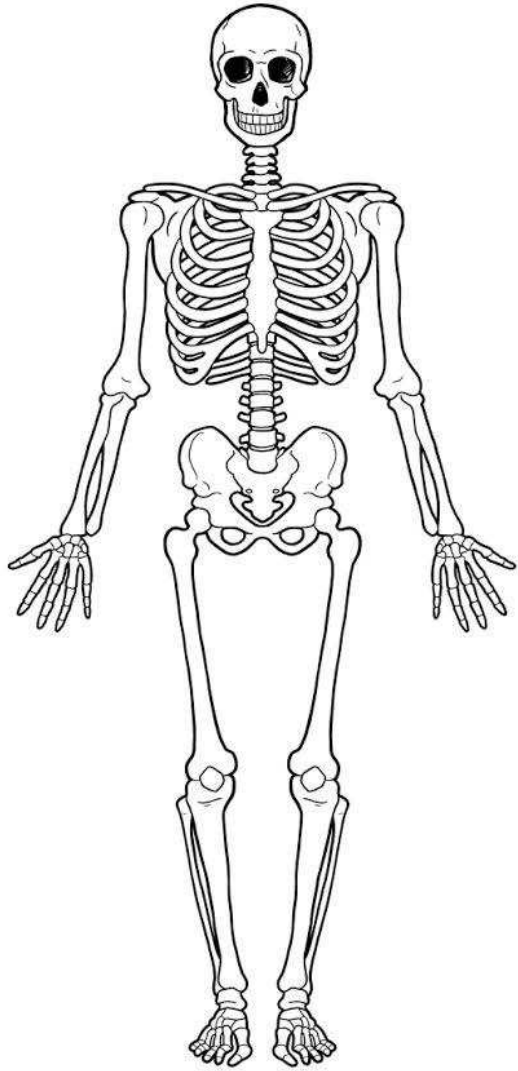

crâne



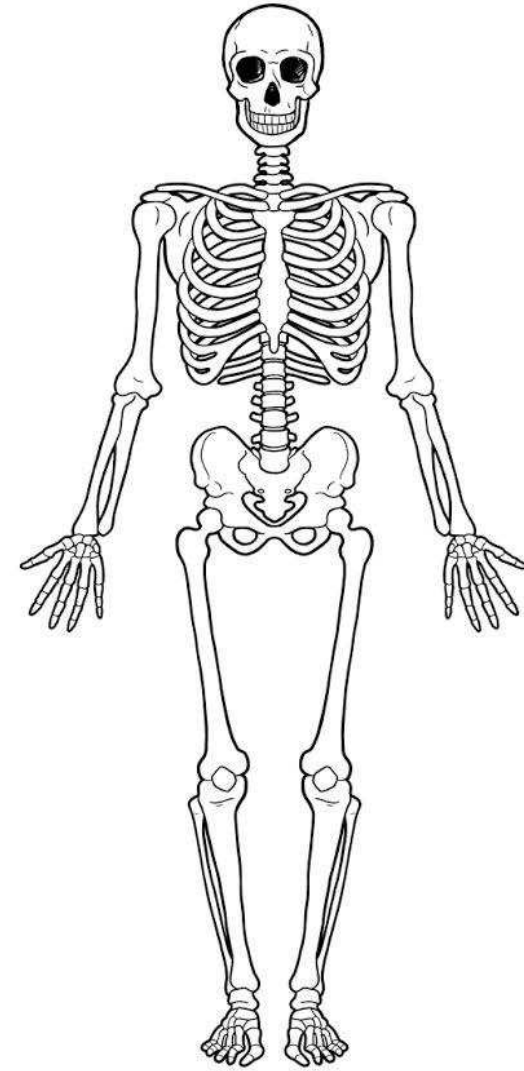

os iliaque



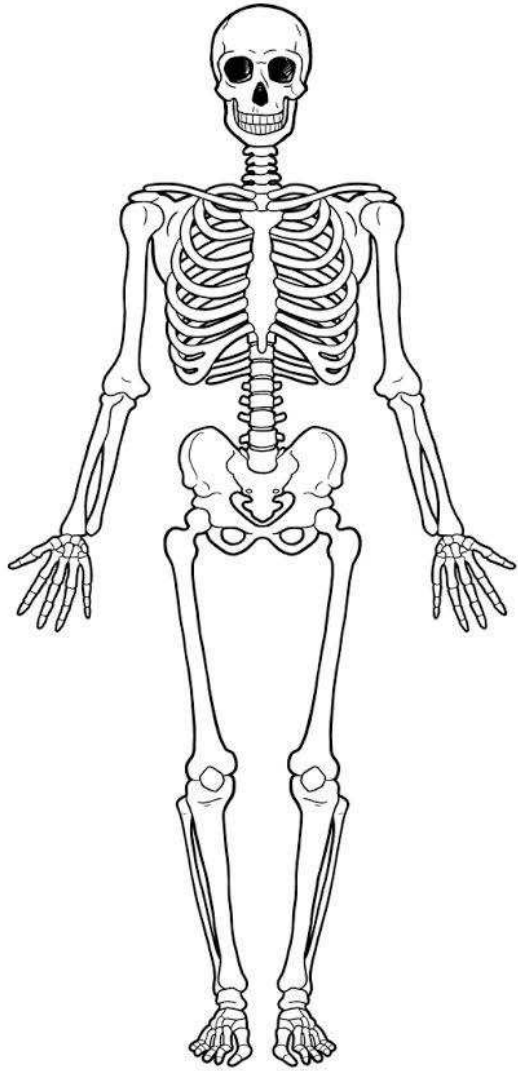

radius



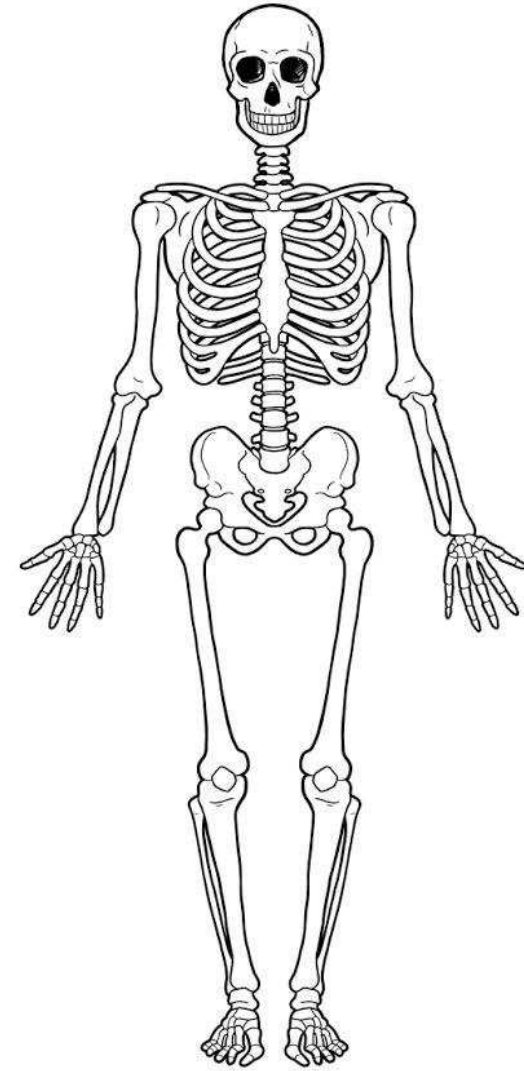

colonne vertébrale

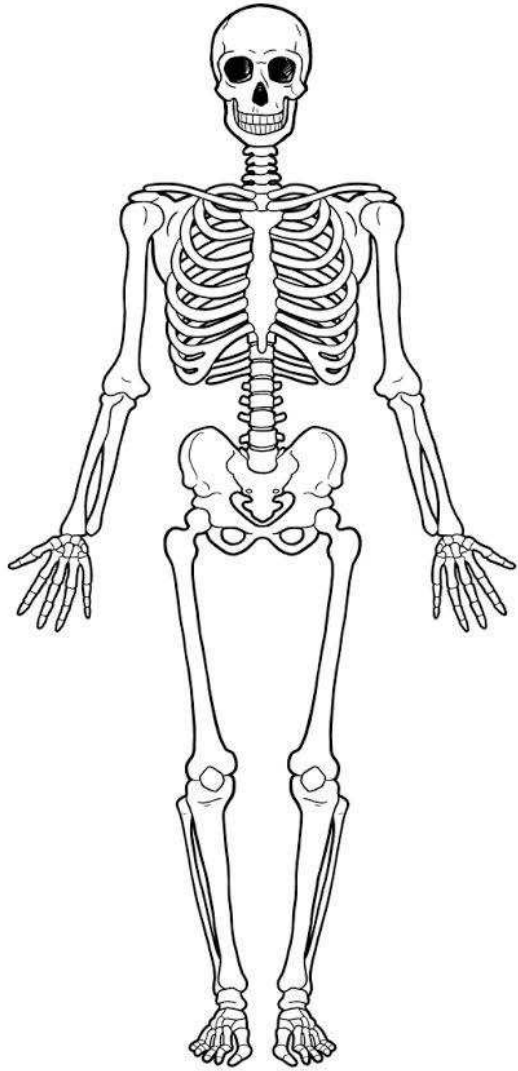

côtes

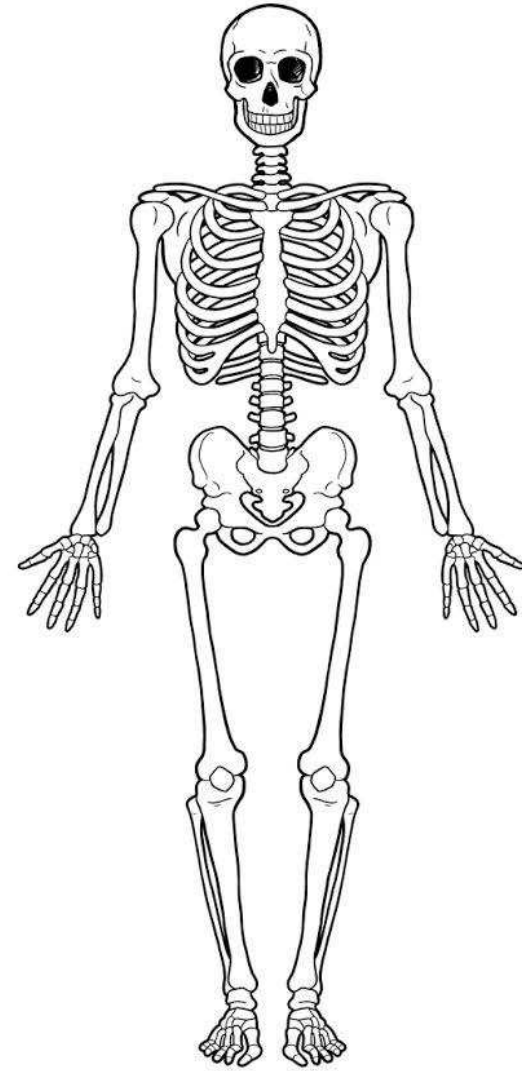

ulna

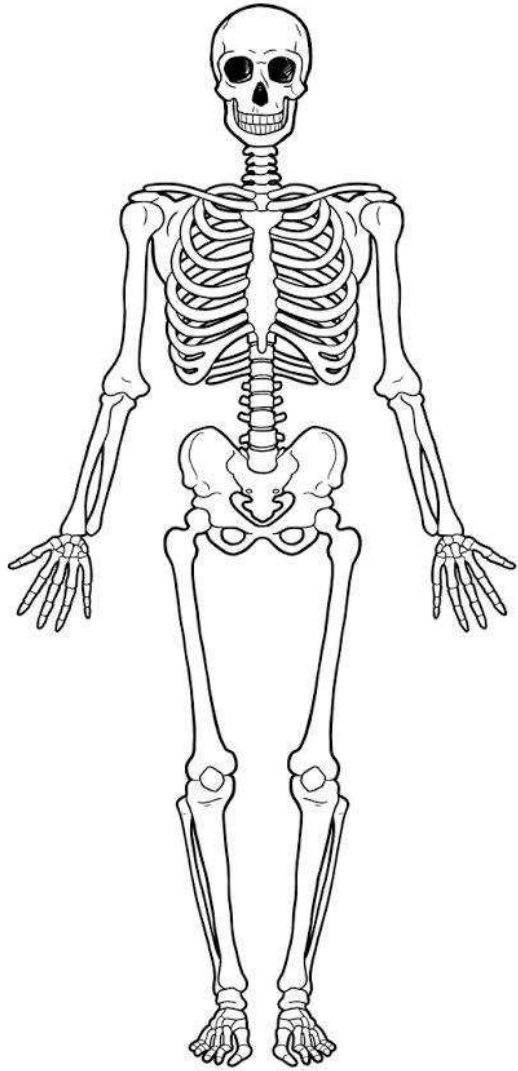

humérus



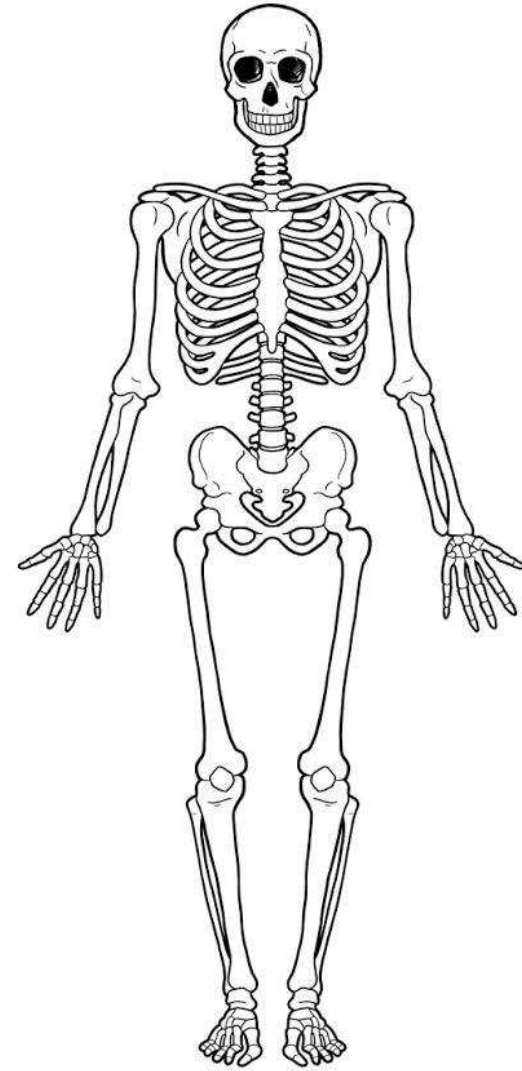

sternum



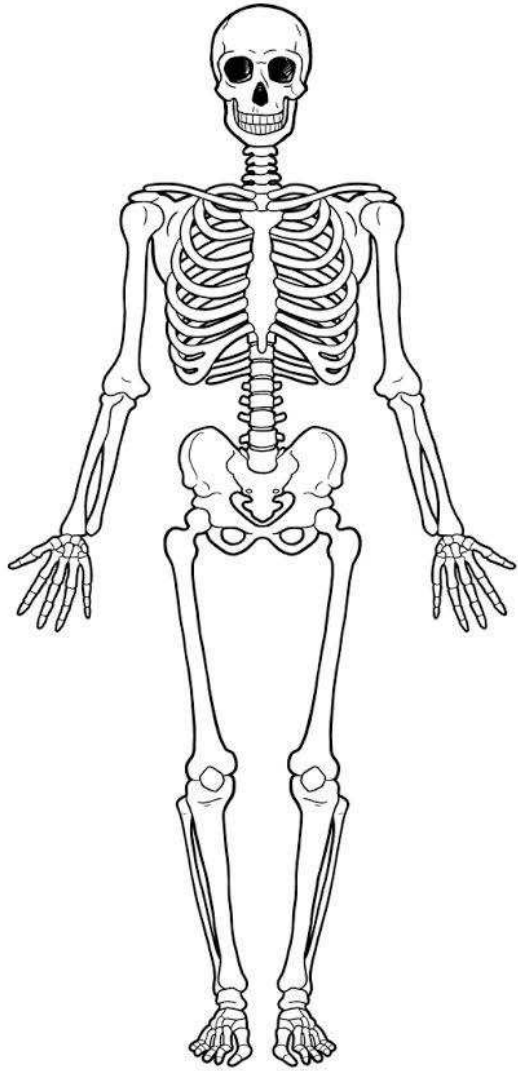

clavicle



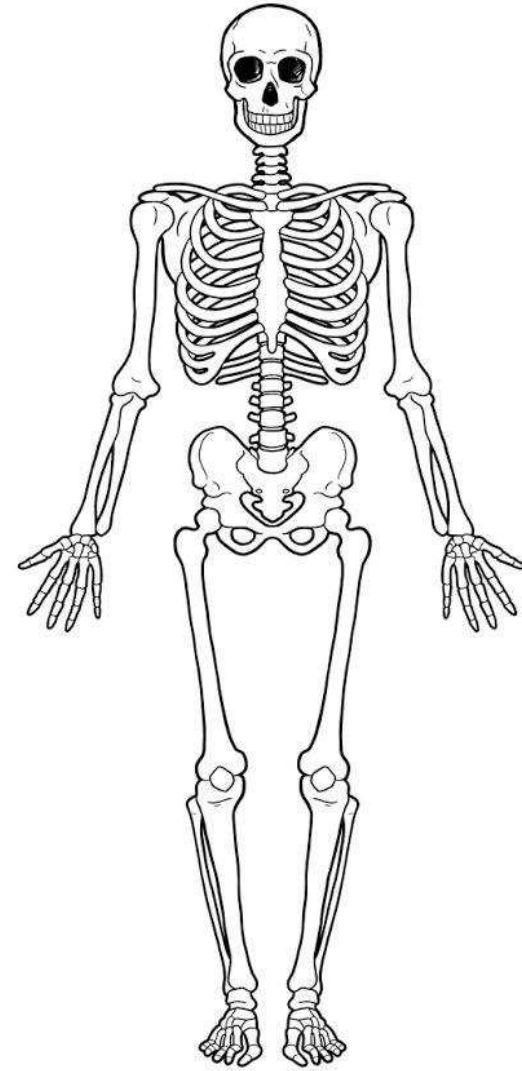

scapula