Appartient à :

Mon livret du squelette

Date :



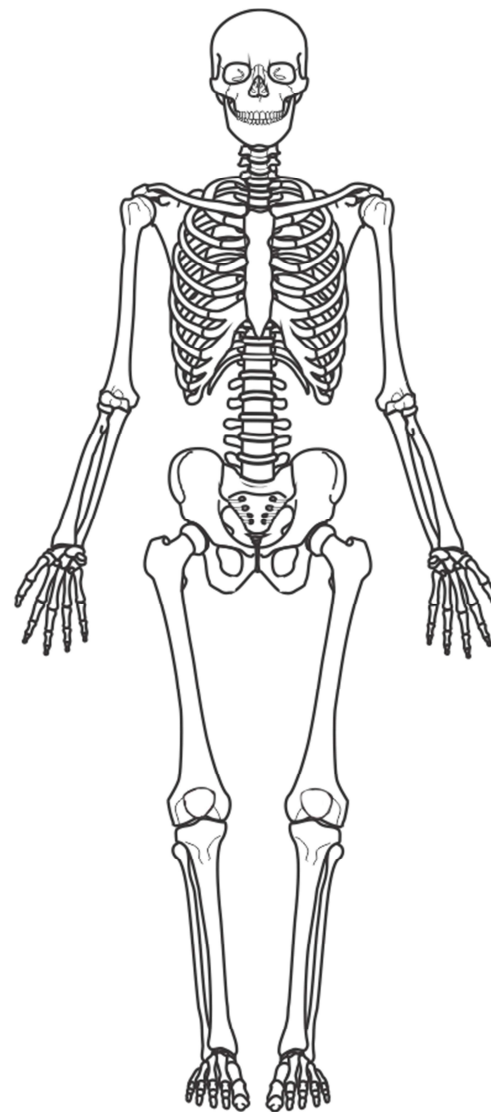

<http://montessorietcie.eklablog.com/>



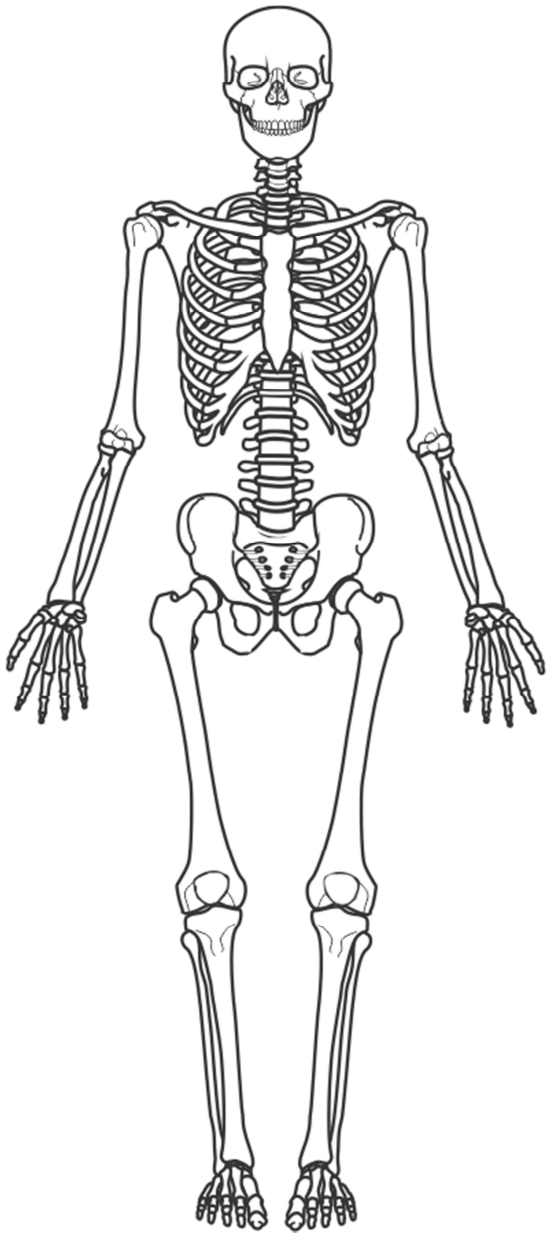

fibula



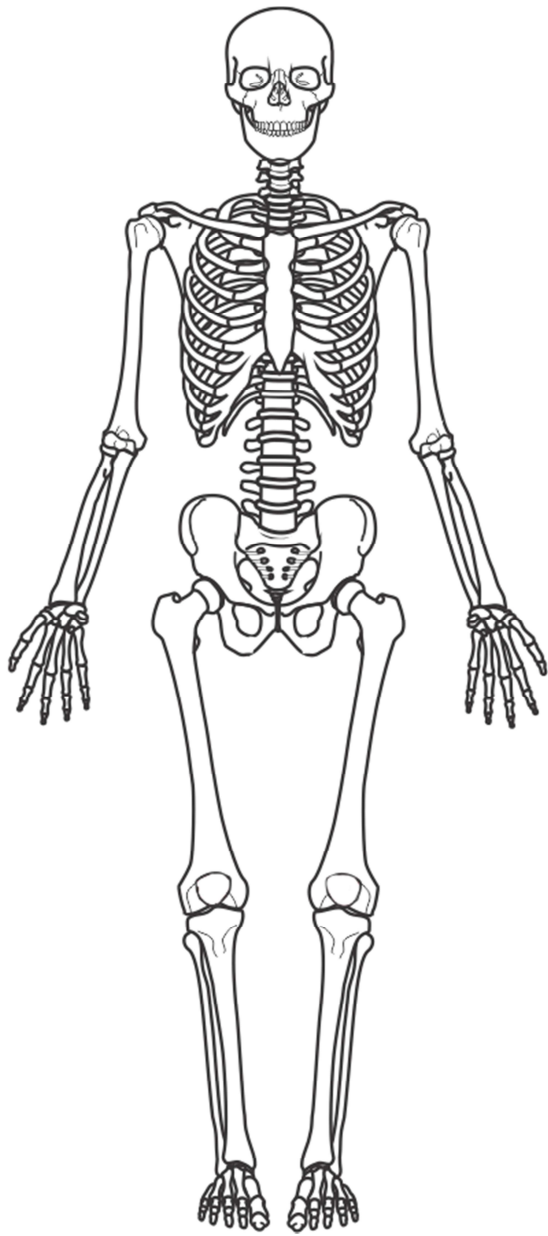

tibia



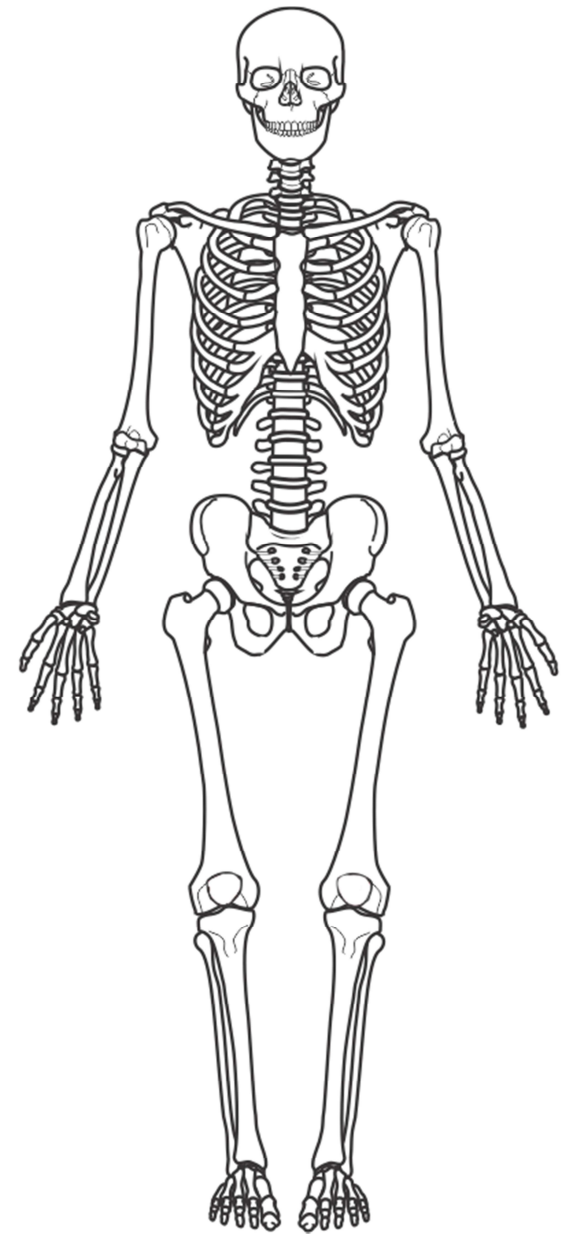

squelette



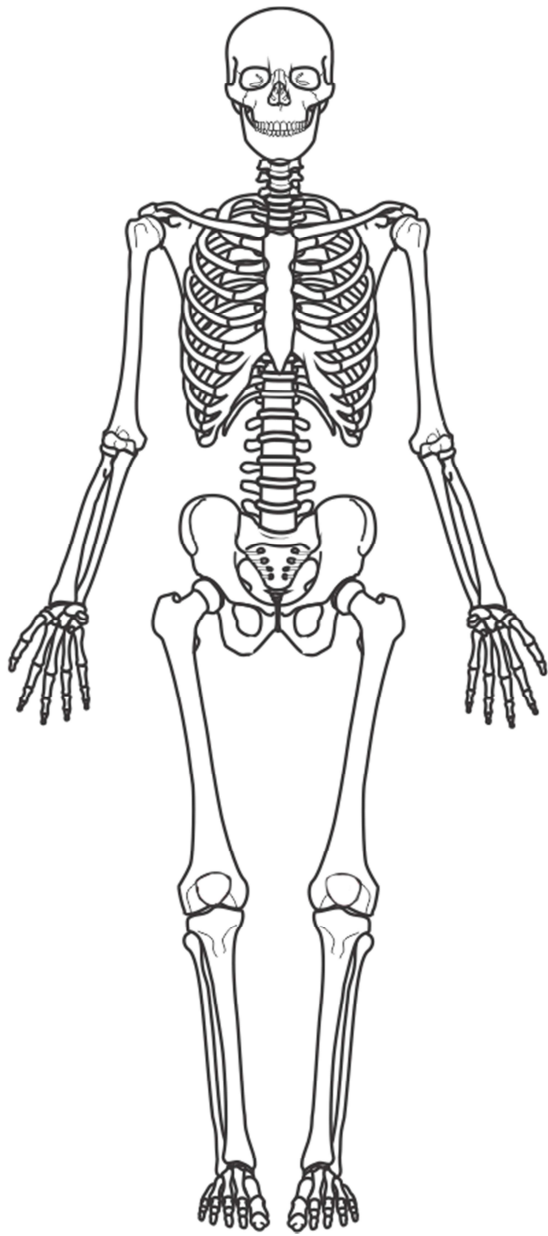

squelette appendiculaire



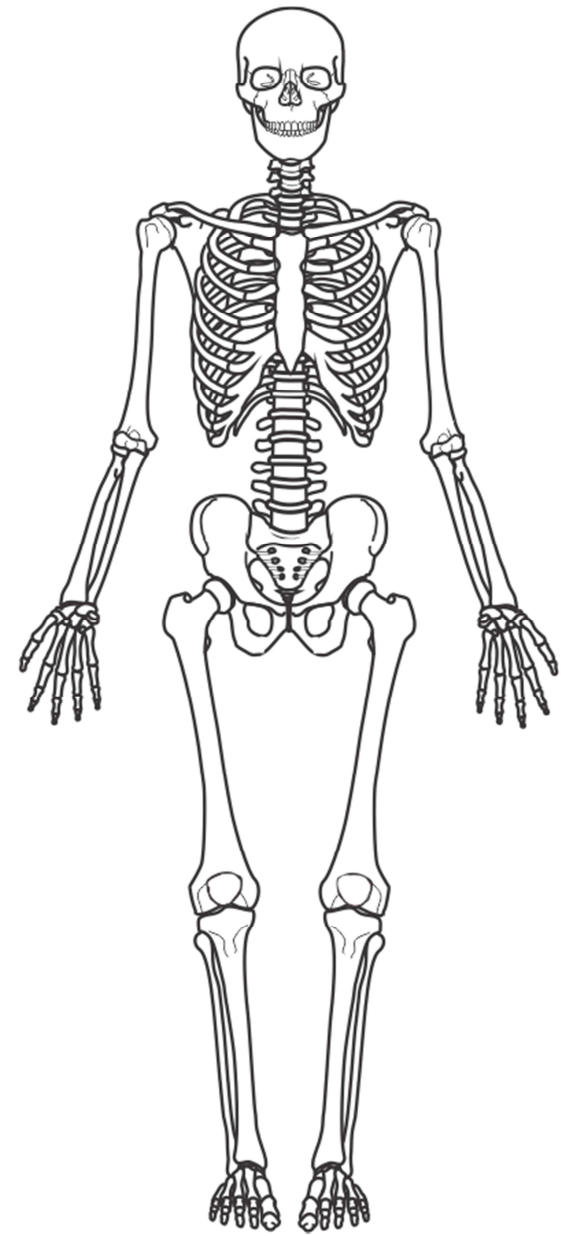

patella



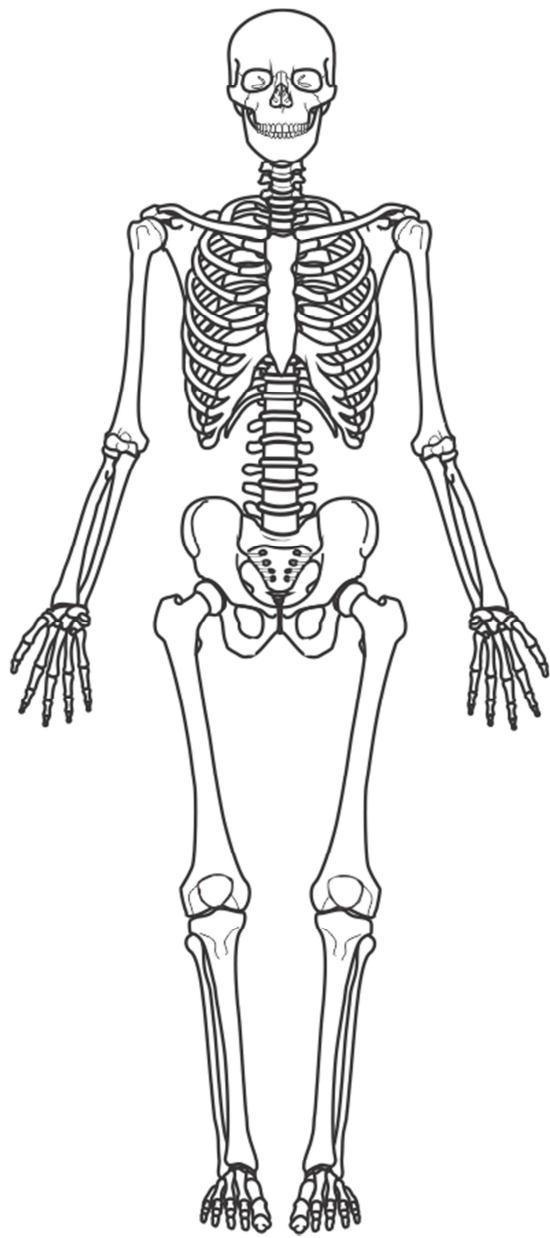

fémur



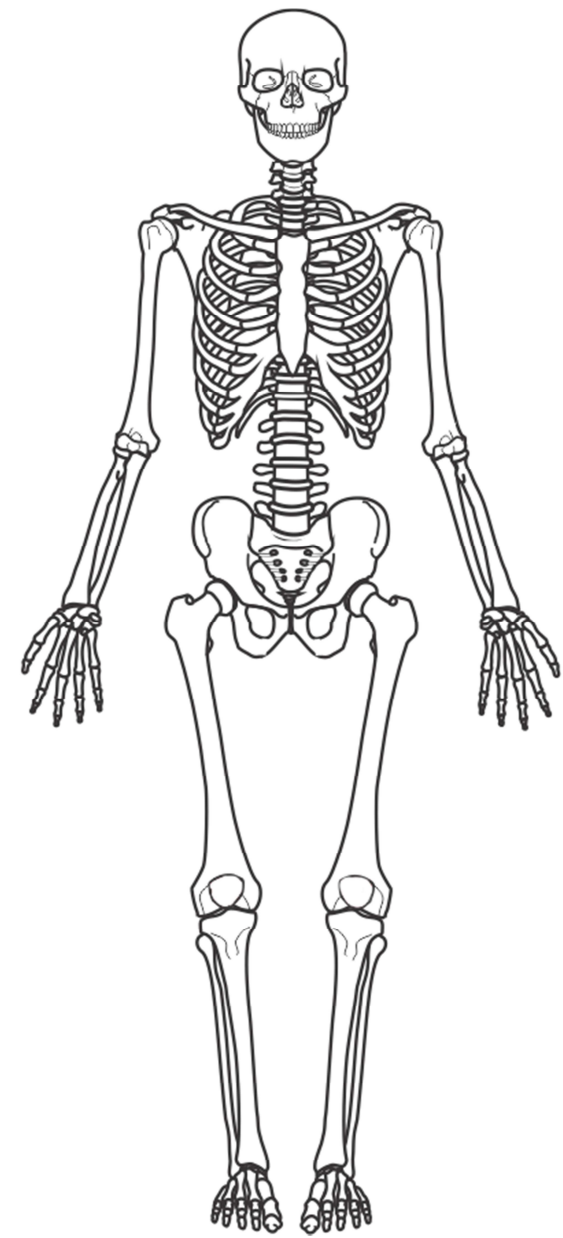

squelette axial



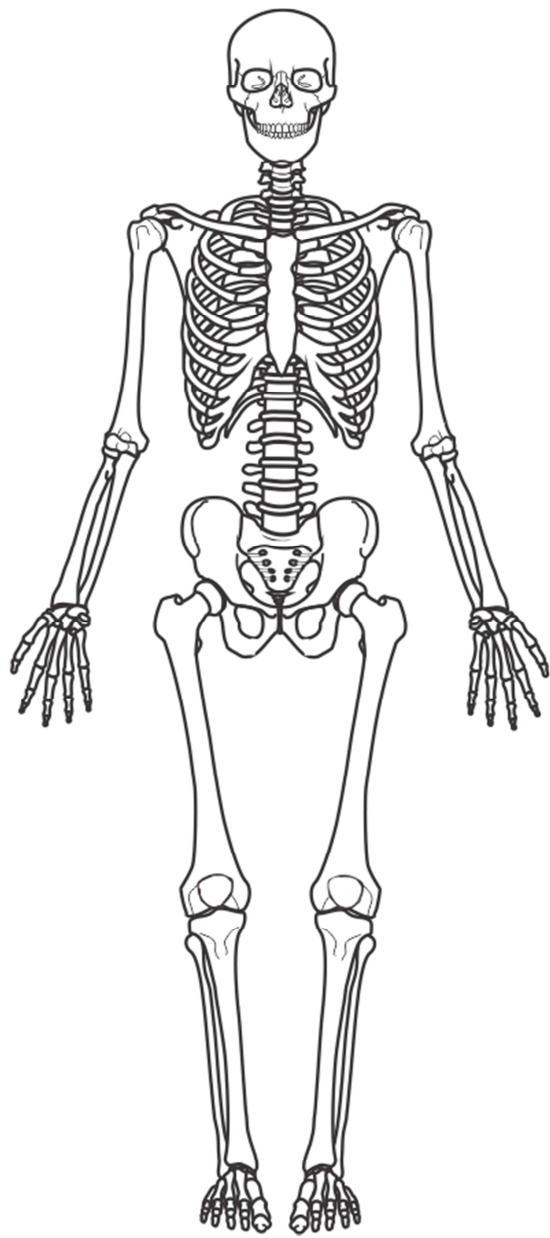

crâne



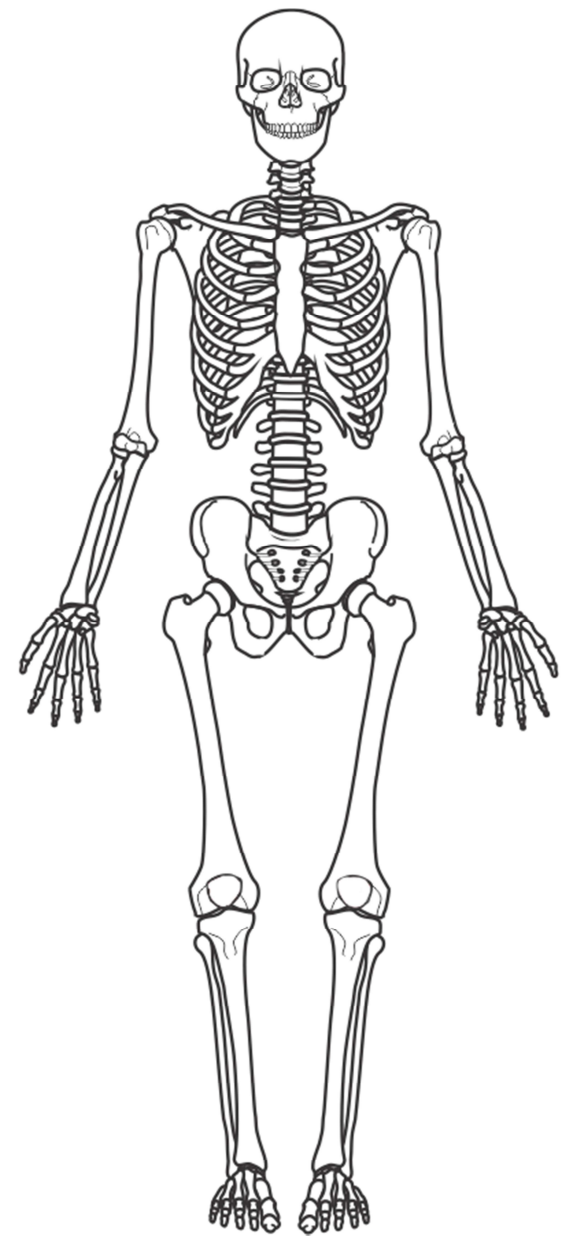

os iliaque



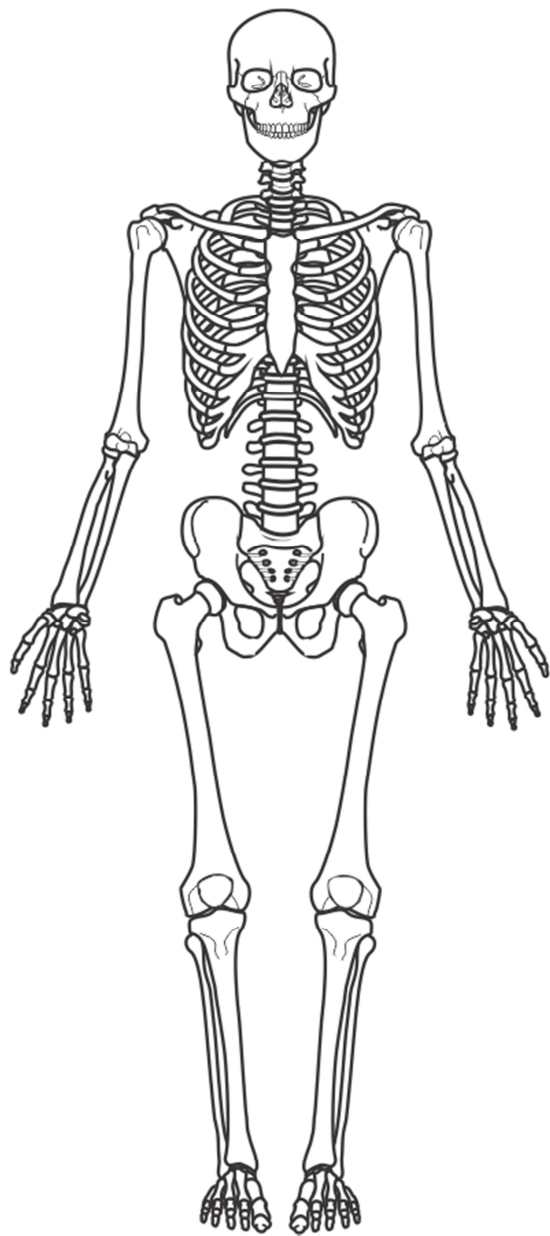

ulna



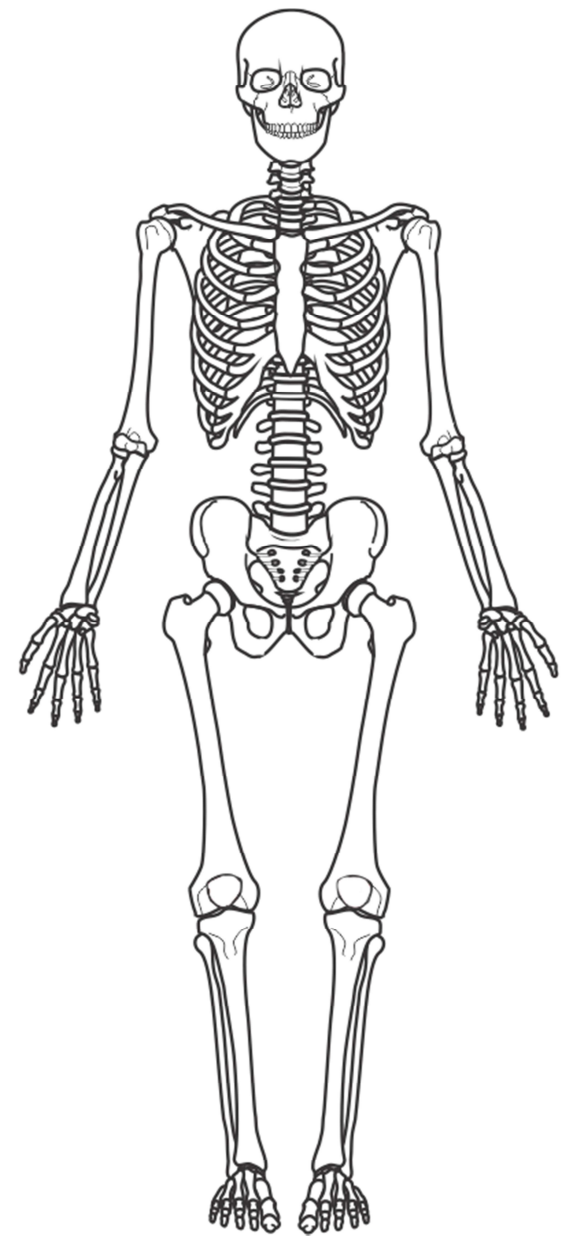

colonne vertébrale

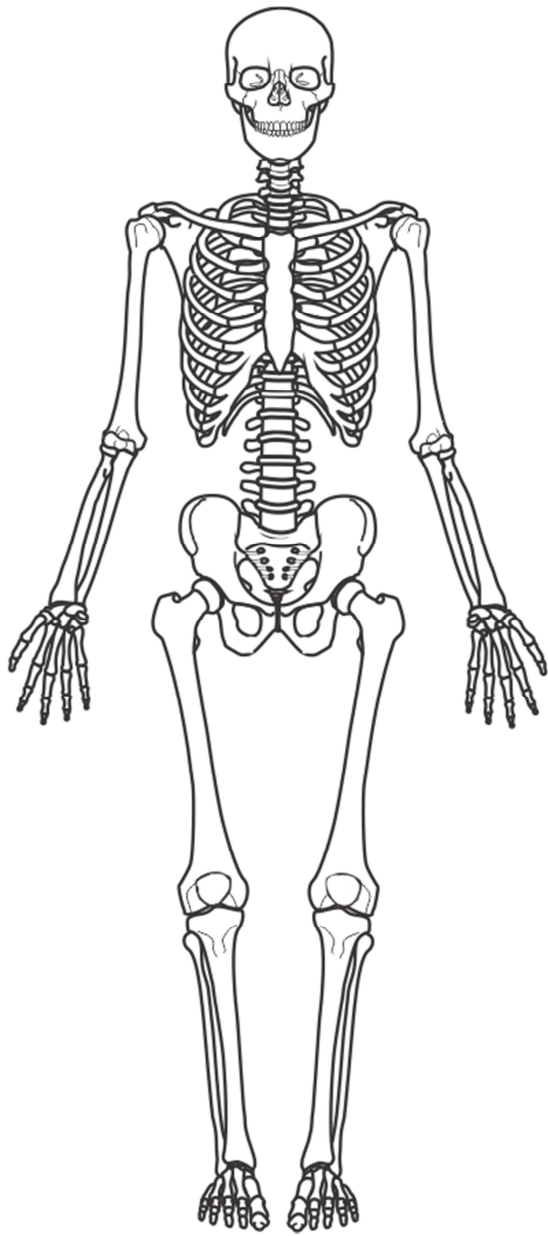

côtes

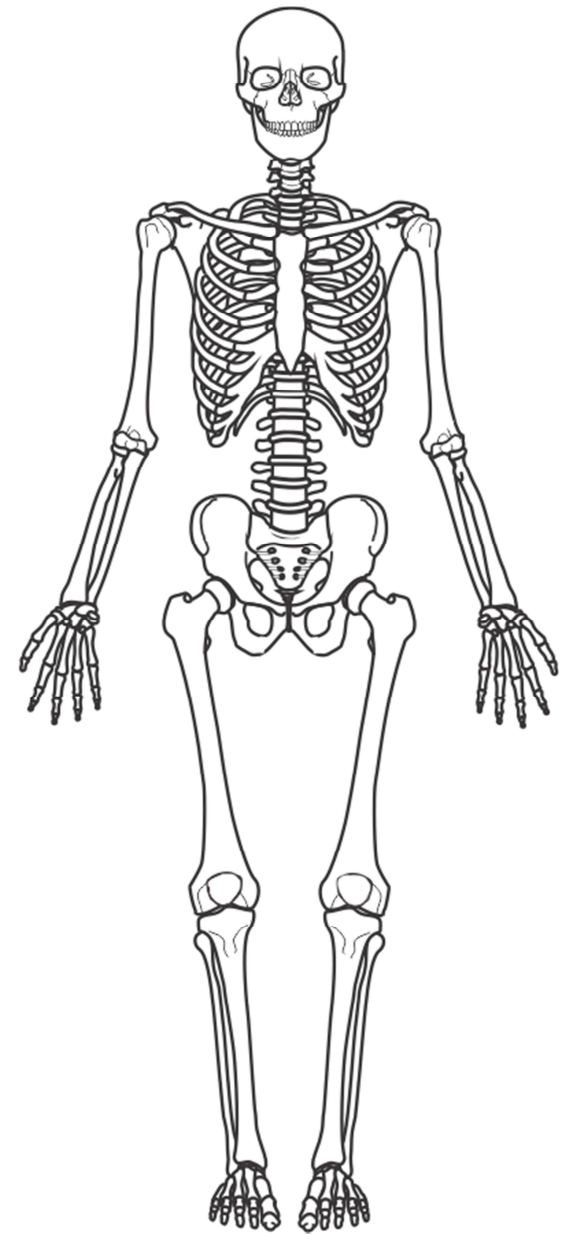

scapula

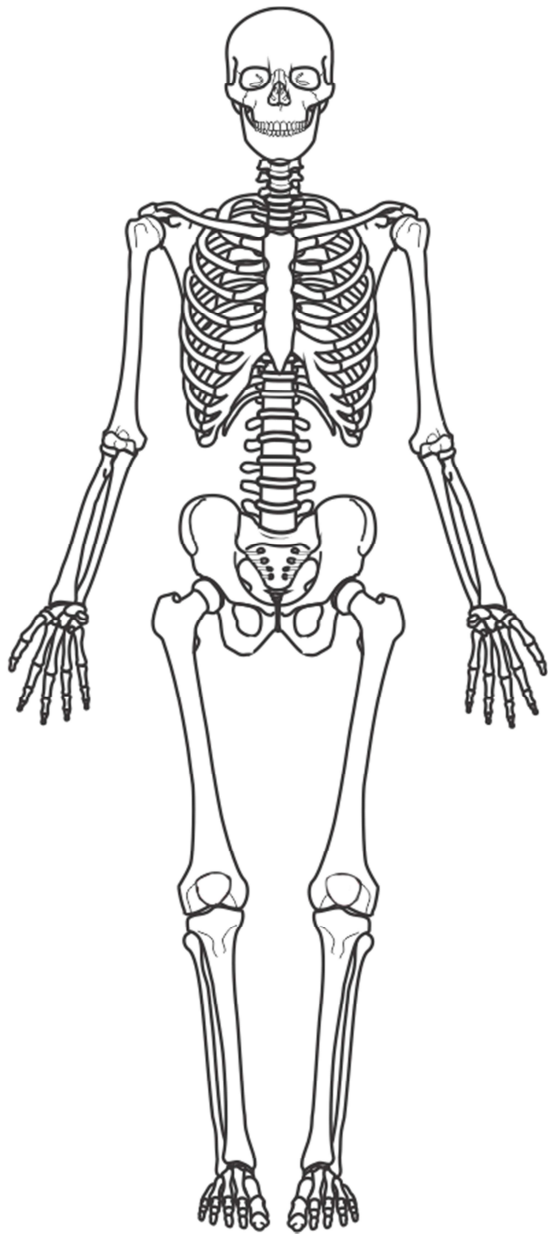

radius



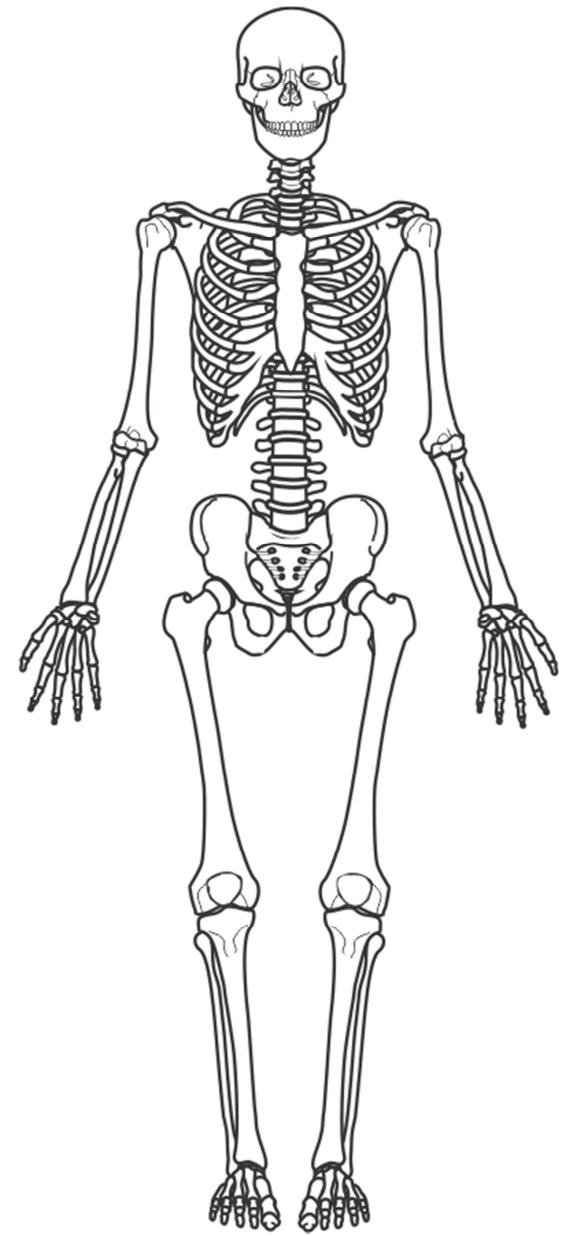

sternum



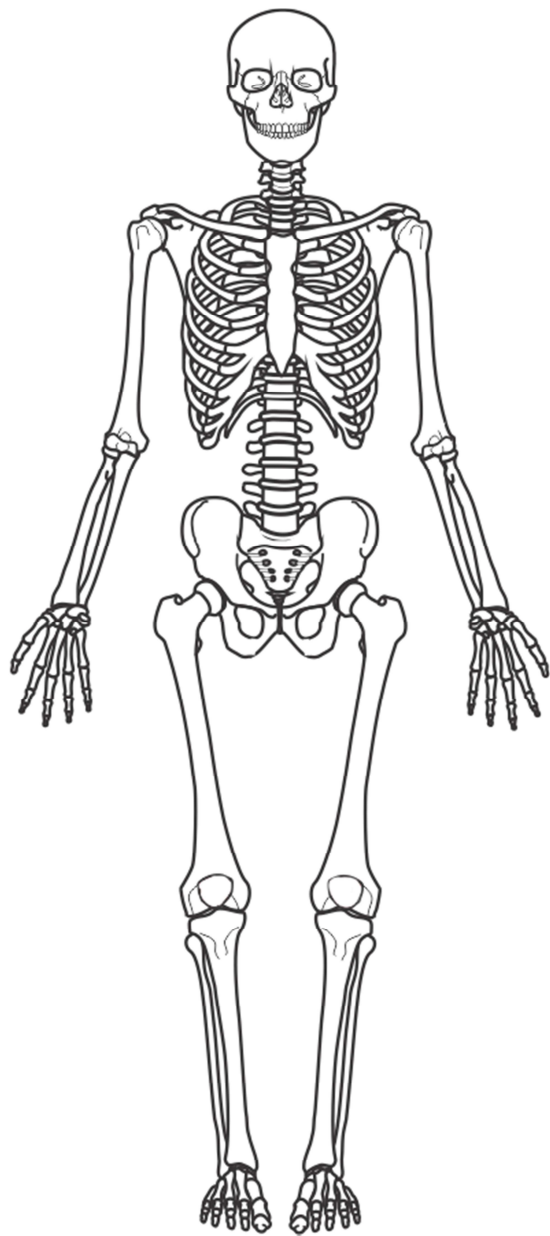

clavicule



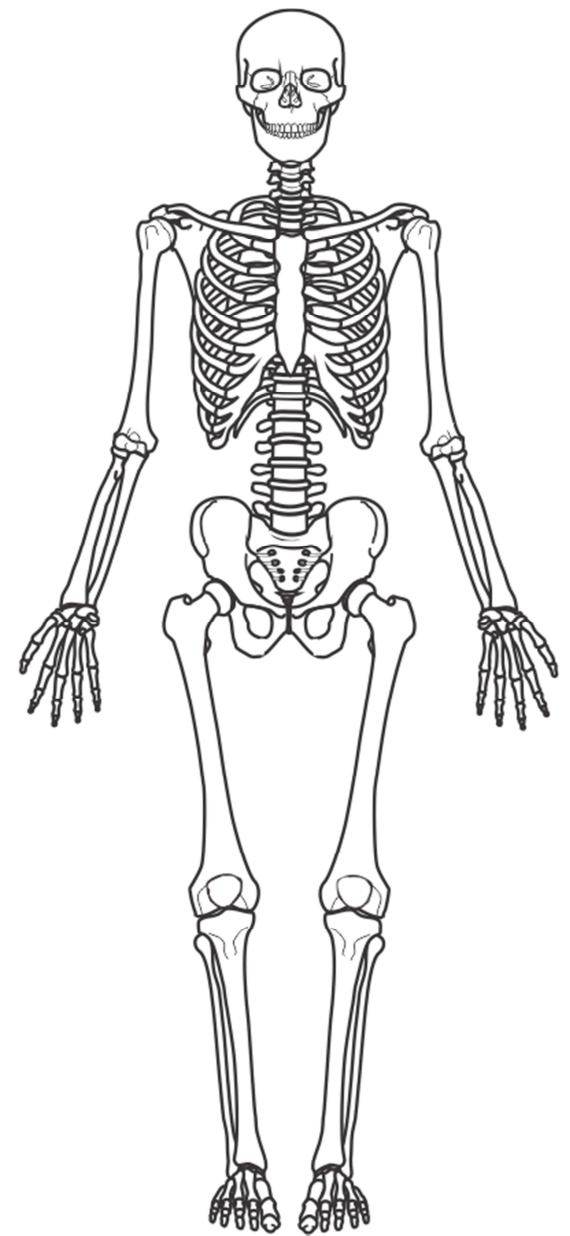

humérus