choroïde



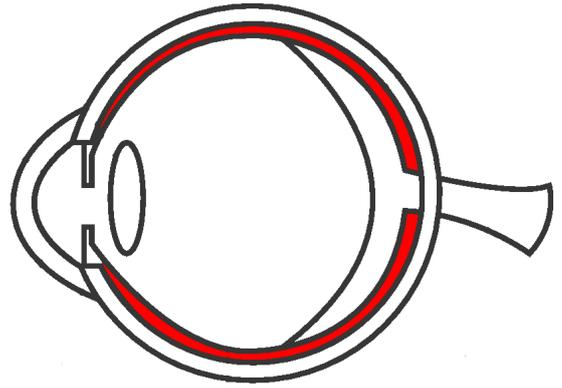

choroïde



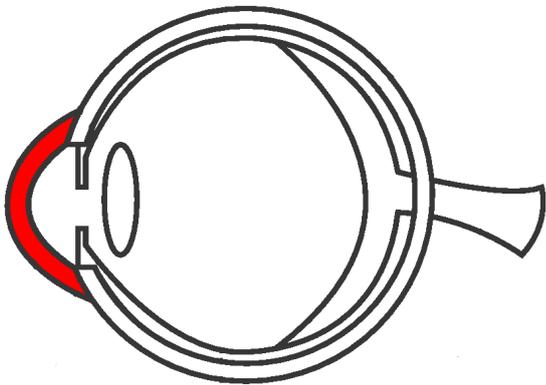

cornée



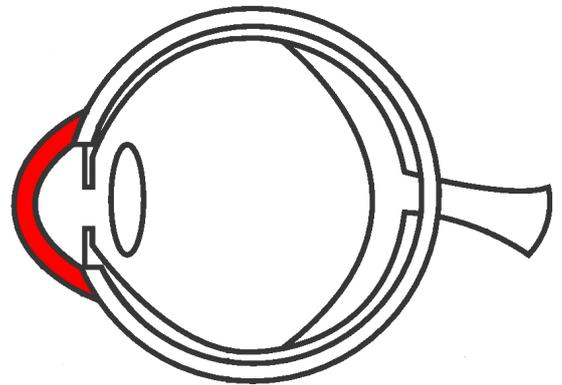

cornée



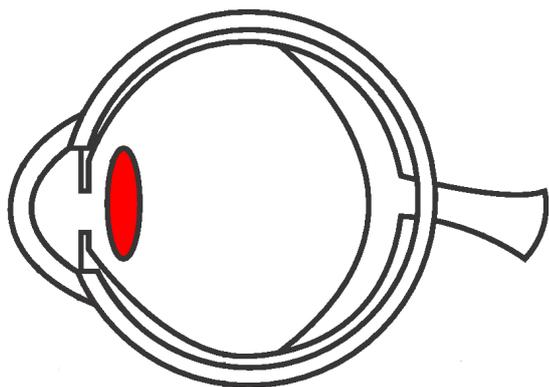

*cristallin*



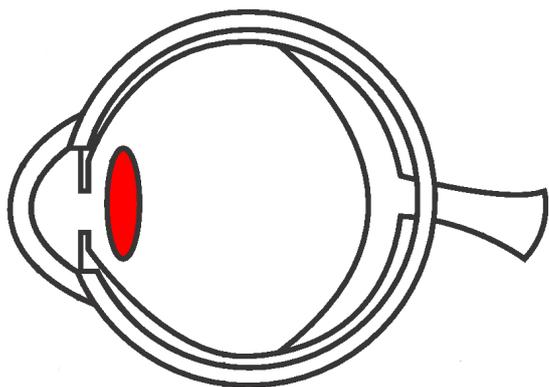

*cristallin*



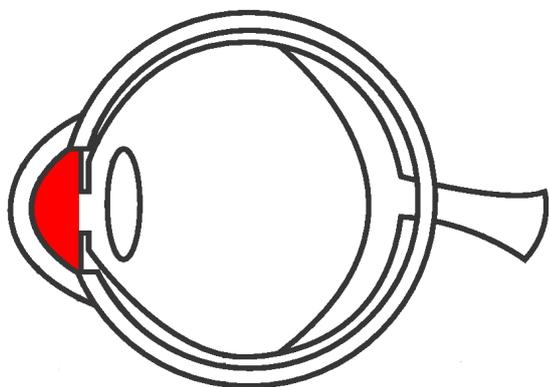

*humeur aqueuse*



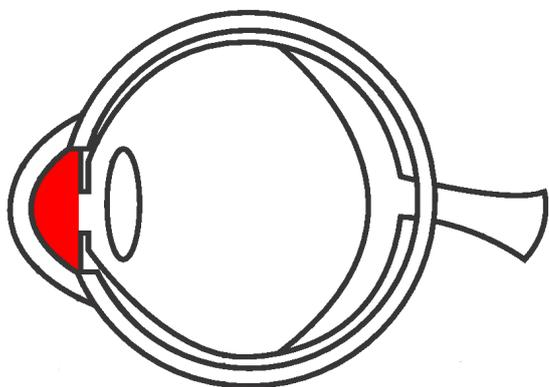

*humeur aqueuse*



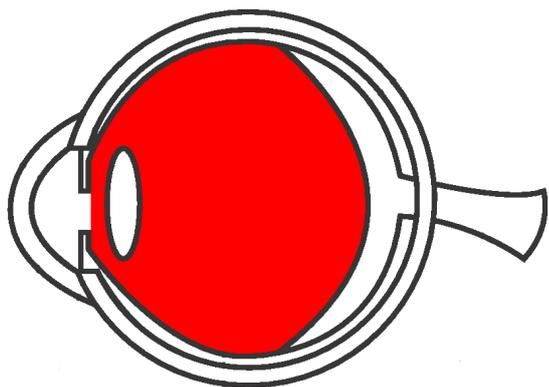

*humeur vitrée*



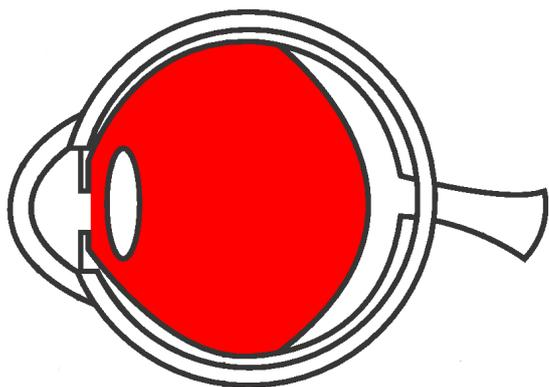

*humeur vitrée*



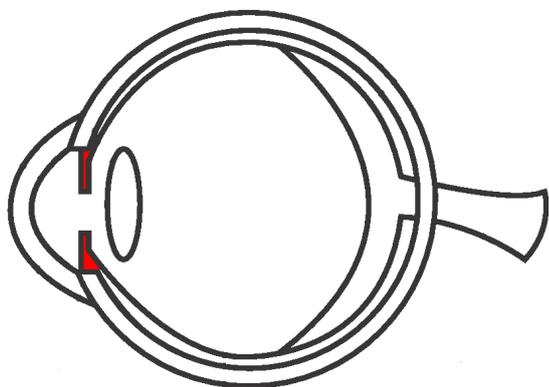

*iris*



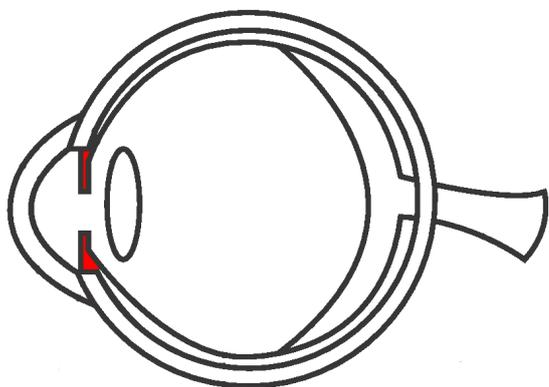

*iris*



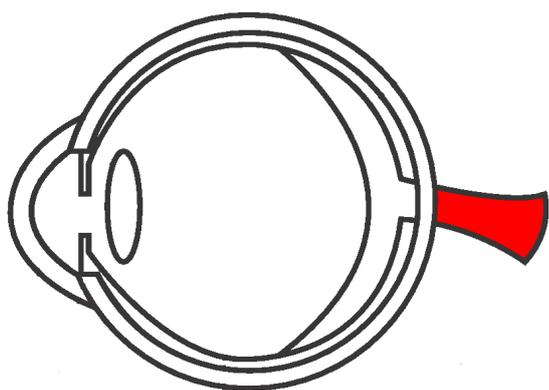

nerf optique



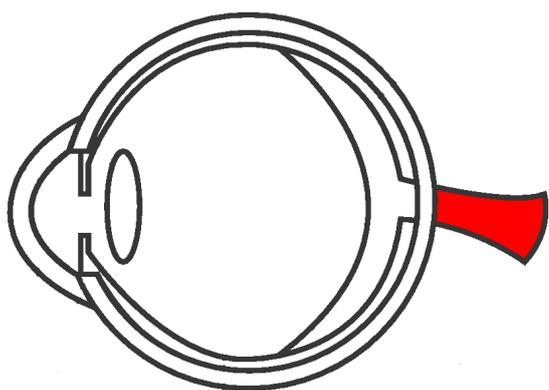

nerf optique



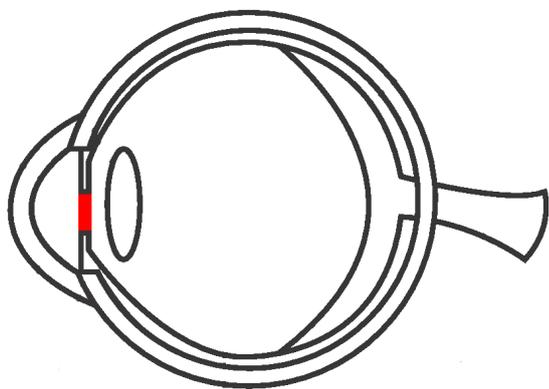

pupille



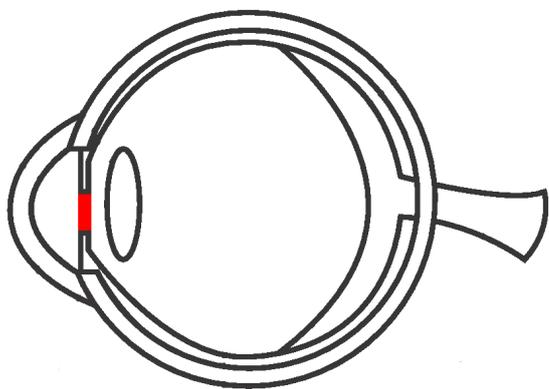

pupille



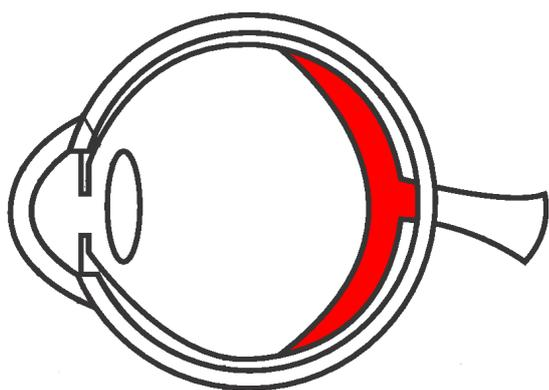

*rétime*



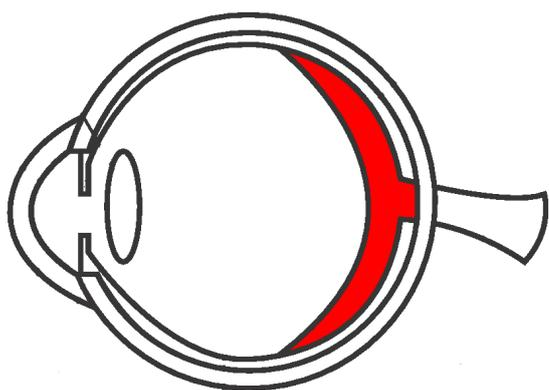

*rétime*



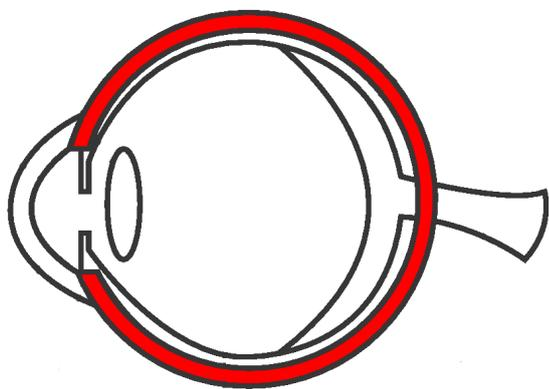

*sclérotique*



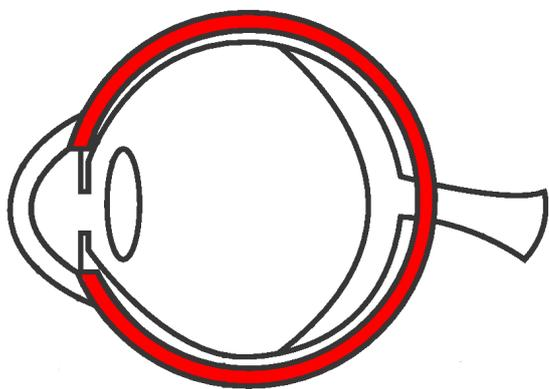

*sclérotique*



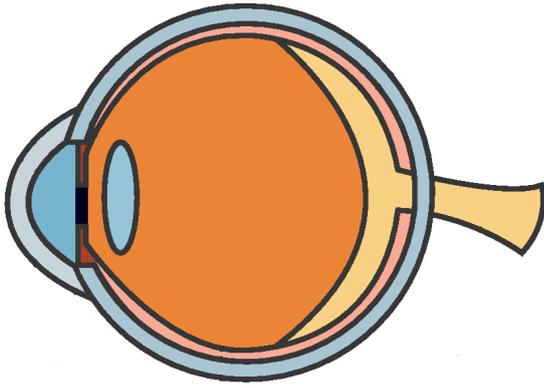

œil



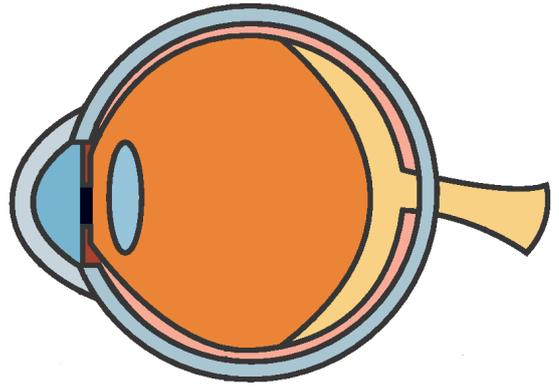

œil



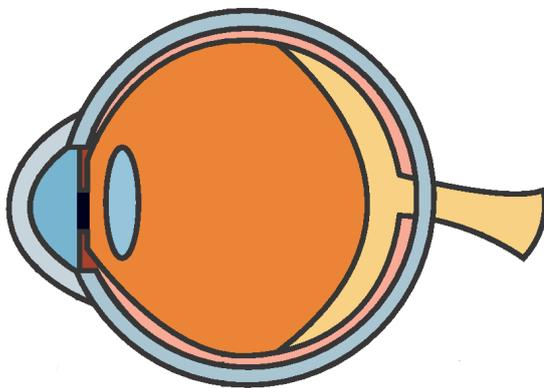

Anatomie de l'œil