main

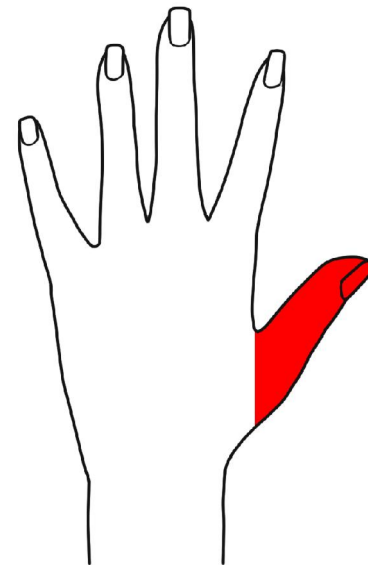

pouce

<http://montessorietcie.eklablog.com/>

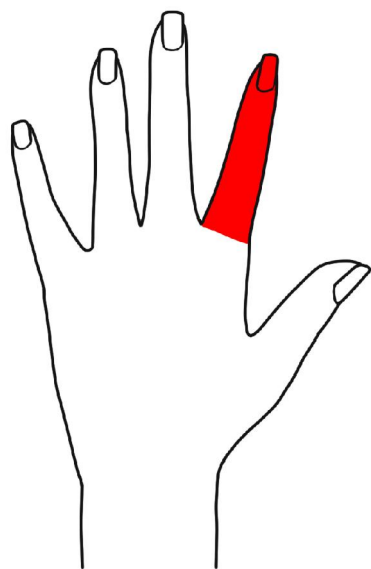

*index*



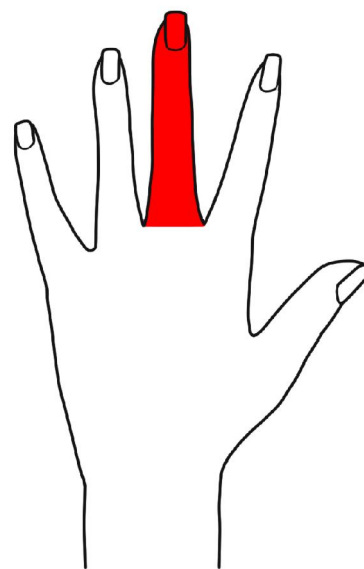

*majeur*



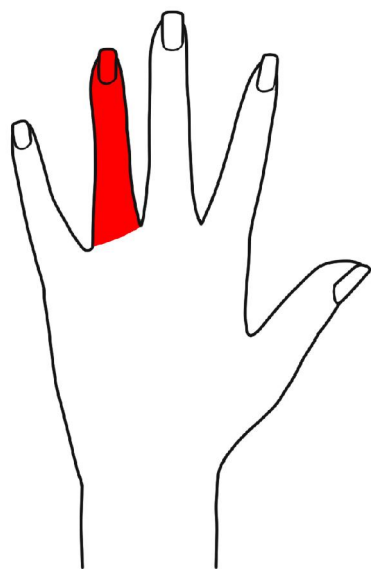

annulaire



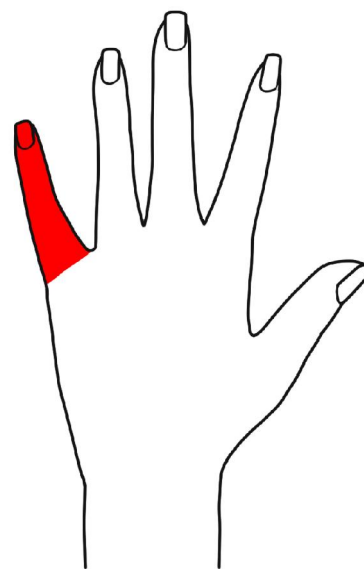

auriculaire



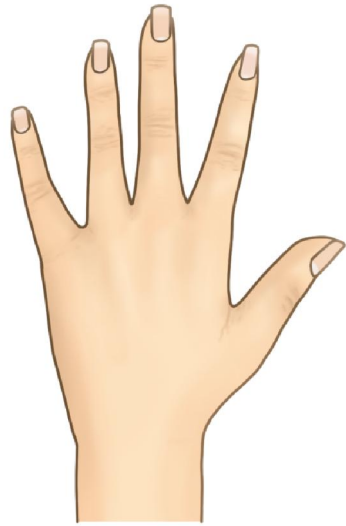

La main



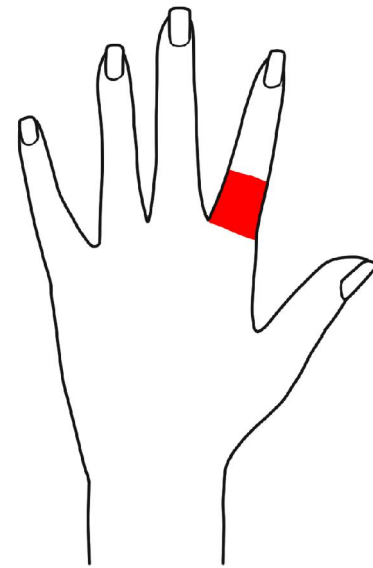

phalange



ongle



poignet